

PARAGraph: Pathology-Anatomy-Aware Hierarchical Graph for Diabetic Retinopathy Grading

Ziyang Zhang*, Yuankai Huo*, Yalin Zheng†, He Zhao†

* *Vanderbilt University, USA*

† *University of Liverpool, UK*

Abstract—Diabetic retinopathy (DR) remains a leading cause of vision loss among working-age adults worldwide, making reliable severity grading clinically important. Despite strong performance, most deep models formulate DR grading as image-level classification and do not explicitly model clinically grounded evidence, such as lesion types and spatial relations. In this paper, we propose PARAGraph, a Pathology-Anatomy-Aware Hierarchical Graph framework for DR grading. PARAGraph represents each image as a three-level hierarchical graph with lesion-level nodes, intermediate category and region nodes, and global anatomical and semantic nodes. To incorporate medical priors into nodes, we construct an optic disc–fovea-anchored coordinate frame that provides a scale- and rotation-normalized retinal reference system. Within this frame, lesion nodes are encoded with category, normalized area, and anatomical coordinates. To mitigate noisy lesion segmentation, PARAGraph uses a dual-fusion strategy that introduces global visual context into a graph semantic node and a decision-level prediction branch, improving robustness when lesion evidence is unreliable. Extensive experiments on Messidor-2, APTOS, and DDR show that PARAGraph achieves consistent DR grading performance over state-of-the-art methods. Interpretability and robustness analyses further demonstrate that its predictions are clinically grounded, closely associated with lesion evidence and robust to lesion segmentation noise.

Index Terms—Graph learning, Diabetic retinopathy, Fundus image

I. INTRODUCTION

Diabetic retinopathy (DR) is a microvascular complication of diabetes. It is a leading cause of vision impairment among working-age adults worldwide [1]. Approximately 34.6% of people with diabetes develop DR [2]. This highlights the need for reliable severity grading to support risk stratification and treatment planning.

Deep learning has driven substantial progress in automated DR grading. However, two major paradigms still leave important gaps. Image-level classifiers [3]–[5] achieve strong accuracy, but they often operate as black boxes. Lesion evidence is encoded only *implicitly* within global features. As a result, predictions cannot be easily traced to identifiable pathology. This also makes the model design less aligned with the lesion-grounded reasoning used by clinicians. Structure-aware methods instead build graphs over image patches [6] or detected lesions [7], [8]. These methods provide explicit and inspectable evidence. However, the reliability of such

graphs depends heavily on the quality of their inputs. Lesion detection remains difficult in real-world fundus images [9]. When a graph is constructed solely from detected lesions, missed lesions lead to incomplete graph structures, while false detections introduce spurious nodes. These detection errors introduce structural noise and can compromise stability and generalization.

We argue that a trustworthy grader should make lesion evidence *explicit* while remaining *robust* to imperfect detection. To this end, we propose **PARAGraph** (Pathology–Anatomy-Aware Hierarchical Graph), a within-image heterogeneous graph for DR grading. PARAGraph represents clinically meaningful evidence through a hierarchy of lesion, intermediate and global nodes. To make lesion nodes clinically informative, we construct an optic disc–fovea-anchored coordinate frame, from which lesion location and scale-normalized area are derived and combined with lesion-category information. Beyond lesion-level priors, PARAGraph further integrates whole-image context and confidence-weighted message passing to reduce the impact of imperfect segmentation while preserving lesion-grounded transparency. Our main contributions are:

- We propose **PARAGraph**, a pathology-anatomy-aware hierarchical graph for DR grading that integrates clinical priors into lesion- and region-level reasoning.
- We design an **optic disc-anchored positional anatomical coordinate frame** that provides scale and rotation invariant locations for deriving lesion-level priors and anatomy-aware positional embeddings.
- We introduce a **two-stage global fusion** that injects global context into the graph at different stages, complementing lesion-level evidence with holistic context.

II. RELATED WORK

A. End-to-End DR Grading

Most deep DR grading systems are trained end-to-end, mapping a fundus image directly to a severity label. General-purpose backbones such as DenseNet [10] and EfficientNet [11] were first adapted to public benchmarks, after which attention-based designs [3], [12] learned to emphasize discriminative regions. Vision transformers [13] and self-supervised foundation models [14] further raised accuracy. To make these

predictions more transparent, post hoc techniques such as CAM and Grad-CAM [15], [16] visualize the regions that drive a decision.

Nevertheless, such interpretability remains approximate and post hoc. The underlying model still formulates grading as a single image-to-label mapping. Lesion information is therefore encoded only implicitly within global features. As a result, these methods do not expose the concrete lesion evidence behind a grade. They also fail to exploit the medical knowledge used by clinicians, such as lesion type, size, count, and spatial distribution. This limits their credibility in clinical practice.

B. Structure- and Lesion-Aware Grading

To represent pathological structure explicitly, a second line of work adopts graph-based modeling. Liu et al. [6] construct graphs over image patches with predefined connectivity. However, patch-level graphs do not directly correspond to pathological entities. They also fail to account for the sparsity and scale variability of lesions. As a result, the learned relations can be ambiguous and have limited pathological relevance. Other approaches build image-level graphs that connect samples based on feature or quality similarity [17]. However, these methods reason over a batch of images rather than the anatomy of a single eye. Their graph structure is therefore sensitive to batch composition, which can limit the stability and clinical relevance of the learned relations.

Closer to clinical reasoning, lesion-level approaches build graphs from lesion detection [7] or segmentation [8]. They aggregate lesion evidence into an inspectable structure. The most related work, PRANet [18], forms lesion nodes and connects them through learned pathological *co-occurrence* relations. It further uses dual attention to enhance lesion-level reasoning. MDGNet [19] builds multi-scale dynamic lesion graphs. Such designs, however, face two coupled limitations. First, constructing the graph solely from segmented lesions confines it to a fixed set of detectable lesion categories. As a result, diffuse or non-segmented abnormalities are largely omitted. These include vascular and perfusion changes, intraretinal microvascular abnormalities, and broader contextual cues. This discards a substantial portion of diagnostically relevant evidence. Second, the effectiveness of these methods depends on the quality of the upstream detector. Lesion detection remains difficult in fundus images [9], where lesions are often small, low-contrast, and class-imbalanced. Missed detections lead to absent lesion nodes, while spurious detections introduce unreliable nodes into the graph topology. Conventional pipelines do not provide mechanism to discount such unreliable nodes. Therefore, these errors can accumulate and degrade grading accuracy and generalization. Together, these limitations highlight the need for a graph-based grader that can incorporate broader anatomical and contextual evidence while remaining robust to imperfect lesion detection.

In summary, end-to-end classifiers achieve strong performance but remain opaque and weakly aligned with clinical knowledge. Existing graph- and lesion-based methods improve interpretability, but they still suffer from limited completeness

and robustness. Lesion-only graphs can omit diffuse or non-lesion evidence, and their reliability depends on imperfect lesion detection or segmentation. These limitations suggest the need for a grader that combines explicit, clinically grounded reasoning with robustness to incomplete or noisy lesion evidence. PARAGraph is designed to address this gap with an anatomy-aware heterogeneous graph. It integrates medical priors into graph reasoning to support transparent lesion-level evidence. It also incorporates global image context to recover broader cues that lesion-only graphs may miss. With optic-disc-anchored positional encoding, PARAGraph provides a consistent anatomical reference frame for retinal evidence. This design preserves the interpretability of lesion-based reasoning while improving robustness to imperfect segmentation.

III. METHOD

Given a dataset $\mathcal{D} = (x_i, y_i)_{i=1}^N$, where $x_i \in \mathbb{R}^{W \times H \times 3}$ is the color fundus image, $y_i \in \{0, 1, 2, 3, 4\}$ denotes the DR grade label. Our goal is to learn a mapping function that predicts DR severity for unseen test samples $\mathcal{D}_t$. To this end, for each image we construct a hierarchical graph $\mathcal{G} = \{\mathcal{V}, \mathcal{E}\}$, where nodes $\mathcal{V}$ encode lesion/intermediate/global-level representations, and edges $\mathcal{E}$ model the interactions.

PARAGraph is built on three key designs: (i) an *OD-anchored anatomical coordinate frame* that provides scale and rotation invariant locations for lesion-aware modeling and feature extraction (Sec.III-A); (ii) a *prior-knowledge-enhanced hierarchical graph* that organizes lesion evidence into clinically grounded multi-level nodes (Sec.III-B); and (iii) an *early-late global fusion* that integrates whole-image context with lesion-grounded reasoning (Sec.III-C). The graph is further regulated by a dual-confidence gating mechanism, and a Graph Attention Network (GAT) [20] performs structured message passing for DR grading (Fig.1).

A. OD-Anchored Anatomical Coordinate System

The optic disc (OD) and fovea are clinically meaningful anatomical landmarks in fundus images. Although different images may contain different lesion patterns, these two anatomical structures are consistently present across fundus images. They therefore provide a natural basis for defining a unified anatomical reference frame for DR grading. We build an anatomy-aware coordinate system anchored by the OD and fovea.

This coordinate system provides normalized anatomical coordinates for two purposes: deriving lesion-level priors, including location and scale-normalized area, and generating positional encoding for anatomy-aware feature extraction in the visual backbone. Specifically, the OD center is defined as the origin, and the direction from the OD center to the fovea center defines the positive x -axis. To improve robustness across datasets and imaging scales, spatial coordinates are normalized by the OD diameter. Each lesion is encoded by its anatomical location under the coordinate frame, together with its scale-normalized area. Beyond lesion-node prior construction, the same coordinate system is also used to define

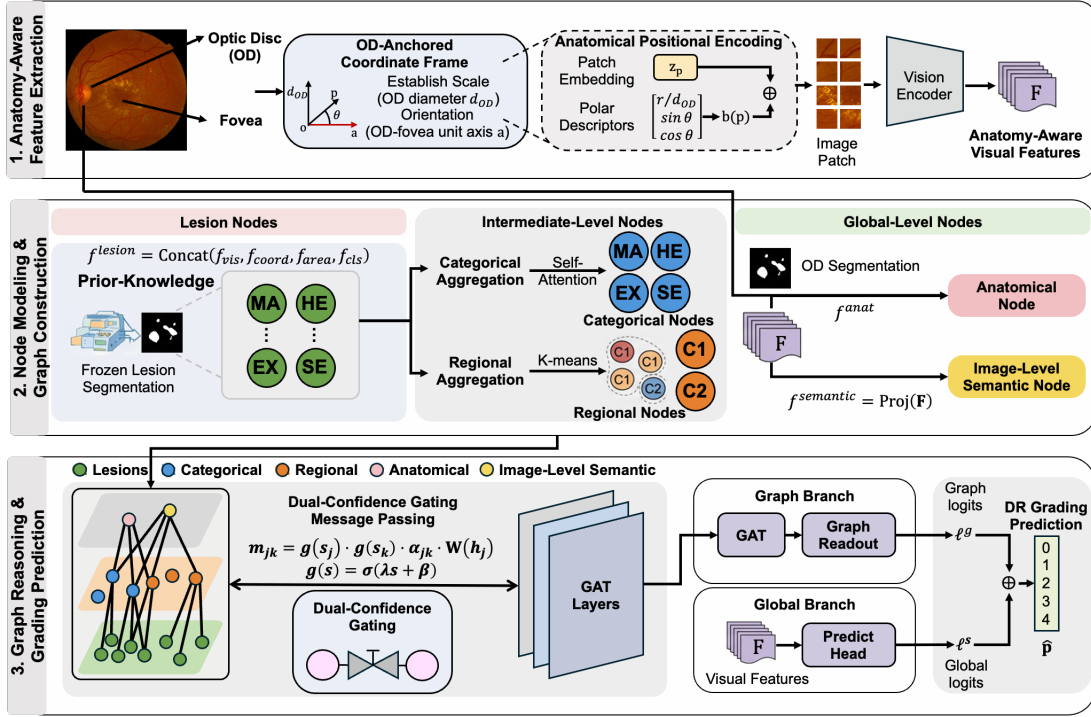

Fig. 1: Overview of the proposed PARAGraph framework. (1) An OD-anchored anatomical coordinate frame defines a unified anatomical reference system and produces anatomy-aware positional descriptors for visual feature extraction. (2) Lesion instances from a frozen segmentation backbone are enriched with medical priors and aggregated into lesion, categorical, and regional nodes, while OD segmentation and the image-level representation form the anatomical and semantic nodes, respectively. (3) Confidence-gated graph reasoning and a global branch combine lesion-grounded evidence with holistic image context for robust DR grading.

patch-wise anatomical descriptors for positional embedding in the visual backbone.

Formally, let $\mathbf{o}$ and $\mathbf{c}_f$ denote the OD and fovea centers, and let d_{OD} denote the OD diameter. For a patch located at $\mathbf{p}$, we define the displacement from the OD center as $\Delta = \mathbf{p} - \mathbf{o}$. Its radial distance is $r = \|\Delta\|_2$. We also define the OD-fovea unit axis as

$$\mathbf{a} = \frac{\mathbf{c}_f - \mathbf{o}}{\|\mathbf{c}_f - \mathbf{o}\|}. \quad (1)$$

The orientation of $\mathbf{p}$ relative to this anatomical axis is represented by

$$\cos \theta = \frac{\Delta \cdot \mathbf{a}}{r}, \quad \sin \theta = \frac{\Delta_x a_y - \Delta_y a_x}{r}, \quad (2)$$

where the signed sine term distinguishes the two sides of the OD-fovea axis.

We then form a scale- and rotation-invariant polar descriptor:

$$\mathbf{e}(\mathbf{p}) = \left[\frac{r}{d_{OD}}, \sin \theta, \cos \theta \right]. \quad (3)$$

This descriptor is mapped through an MLP to obtain an anatomical positional bias:

$$\mathbf{b}(\mathbf{p}) = \text{MLP}(\mathbf{e}(\mathbf{p})). \quad (4)$$

The bias is injected into the visual backbone by adding it to the corresponding patch embedding:

$$\tilde{\mathbf{z}}_p = \mathbf{z}_p + \mathbf{b}(\mathbf{p}). \quad (5)$$

It allows the encoder to represent image regions in an OD-anchored coordinate system. This provides more consistent spatial cues across datasets and imaging conditions. All subsequent node visual features, including lesion, anatomical, and global features, are extracted from this anatomy-aware encoder.

B. Prior-Knowledge-Enhanced Hierarchical Graph

The proposed graph $\mathcal{G}$ comprises three levels of nodes $\mathcal{V}$: lesion-level nodes, intermediate-level nodes, and global-level nodes. The lesion-level, intermediate-level nodes and anatomical node are detailed below, while the image-level semantic node is introduced in Sec. III-C.

1) Lesion Node Feature Modeling.: Each detected lesion is represented as a node whose feature fuses visual appearance with clinically grounded priors. Lesions are localized by the frozen lesion-segmentation model, and their visual embedding f_{vis} is obtained by sampling the anatomy-aware encoder's features (Sec. III-A) at each lesion region. Using the anatomy-

aware frame, the normalized lesion location yields a coordinate embedding

$$f_{coord} = \phi(u_j, v_j), \quad (6)$$

where (u_j, v_j) denote the normalized location of the j -th lesion, and $\phi(\cdot)$ is the projection function mapping coordinates into the embedding space.

The spatial extent of a lesion is also clinically informative, as larger and more widespread lesions indicate more advanced retinopathy [1]. We therefore encode the lesion area as

$$f_{area} = \rho(a_j), \quad a_j = \frac{\text{Area}_j}{d_{OD}^2}, \quad (7)$$

where Area_j is the pixel area of the j -th lesion, normalized by the squared OD diameter d_{OD}^2 for scale consistency (Sec. III-A), and $\rho(\cdot)$ projects it into the embedding space.

Different lesion categories contribute differently to DR grading. To explicitly preserve lesion-type information, we define the lesion-type embedding as:

$$f_{cls} = \eta(y_j), \quad (8)$$

where y_j and $\eta(\cdot)$ denote the category and projection function, respectively. Finally, these embeddings are fused with the visual lesion embedding f_{vis} to construct enriched lesion-level representations:

$$f^{lesion} = \text{Concat}(f_{vis}, f_{coord}, f_{area}, f_{cls}), \quad (9)$$

these prior-enhanced lesion nodes form the foundation of the proposed hierarchical graph, explicitly incorporating anatomical and pathological structure into feature modeling.

2) *Intermediate-Level Representation Aggregation.*: To capture aggregated patterns beyond individual lesion nodes, we introduce two types of intermediate representations: categorical nodes and regional nodes. These nodes summarize lesion characteristics from semantic and spatial perspectives, enabling higher-level structural modeling.

Categorical nodes are designed to model category-level semantic aggregation. For each lesion category, all lesions belonging to that category are aggregated to form a unified category-level representation $f^{category}$ by self-attention [21]. This attention-based aggregation adaptively weights lesions within the same category, emphasizing more informative lesions while suppressing less reliable ones. To ensure stable semantic abstraction, categorical aggregation is applied to visual lesion embedding prior to incorporating other priors, preventing spatial noise or segmentation uncertainty from being amplified during integration. Categorical nodes therefore encode higher-level lesion-type patterns while remaining invariant to explicit spatial configurations.

Regional nodes capture the local clustering of lesions in the anatomy-aware coordinate space. Lesions are grouped via K-means [22] based on coordinates p_j , and the representation $f_{C_k}^{region}$ for each cluster C_k is computed through attention-based pooling. The multi-head attention mechanism adaptively aggregates spatially adjacent lesions, enabling cross-category interaction under similar spatial distributions. By

aggregating information at the cluster level, the model reduces the influence of isolated noisy lesions and enhances representation stability in lesion-dense regions. By incorporating both categorical and regional nodes, the intermediate nodes simultaneously capture category-level semantics and region-level spatial coordinate-aware clustering. These structured intermediate representations provide a robust foundation for subsequent hierarchical graph reasoning and global grading prediction.

3) *Anatomical and Image-Level Semantic Modeling.*: Although lesion and intermediate nodes capture multi-level information, their representations depend on lesion segmentation quality. Missed or inaccurate lesions may lead to incomplete pathological encoding. To enhance robustness and exploit complementary context, we introduce two global-level nodes: an anatomical node and an image-level semantic node.

Anatomical node serves as the anatomical anchor of the graph. As the optic disc (OD) is physiologically stable and present in every fundus image, it grounds the entire construction: it defines the origin of the anatomy-aware coordinate system, and all spatial normalization is performed relative to its diameter, ensuring scale consistency across images. The anatomical node thus provides a stable, segmentation-independent reference frame around which the lesion and intermediate nodes are spatially organized. We further extract multi-scale visual features over the OD region and aggregate them into an anatomical representation f^{anat} , supplying anatomy-aware structural context for higher-level reasoning.

Image-level semantic node complements the anatomical anchor by capturing holistic visual information beyond explicitly segmented lesions, serving as the global semantics of the graph. Its representation is detailed in Sec. III-C.

C. Global Context Fusion

Lesion and intermediate nodes encode pathology through segmented lesions. Their reasoning is therefore bounded by the quality and completeness of lesion segmentation. However, fundus images may contain rich contextual cues and disease-related abnormalities that are diffuse, difficult to annotate, or absent from the available segmentation categories.

To better exploit full-image information and maintain reliable grading when segmentation is incomplete or inaccurate, we introduce global context at two complementary stages. Early fusion injects image-level semantics into the graph as a global semantic node, allowing whole-image cues to participate in message passing and shape lesion-grounded representations. Late fusion uses an independent branch at the decision level, preserving a holistic prediction path that does not rely on the lesion graph topology.

1) *Semantic Node and Early Fusion.*: Let $\mathbf{F}$ denote the global representation produced by the anatomy-aware encoder over the whole image, as described in Sec. III-B. The semantic node feature is obtained by a projection:

$$f^{semantic} = \text{MLP}(\mathbf{F}), \quad (10)$$

which captures high-level semantic abstraction beyond explicitly segmented lesions. As a graph node, the semantic node participates in message passing with lesion, intermediate, and anatomical nodes. It introduces complementary image-level cues into the lesion-grounded reasoning process, thereby enriching the graph representation before prediction.

2) *Late Fusion*: Beyond serving as a graph node, the global representation $\mathbf{F}$ also drives an independent global branch:

$$\ell^s = \text{Head}_s(\mathbf{F}), \quad (11)$$

where ℓ^s denotes the global-branch logits. The graph branch produces logits ℓ^g through the gated graph reasoning described in Sec. III-D. We combine the two branches at the decision level:

$$\ell = \ell^g + \ell^s, \quad \hat{\mathbf{p}} = \text{softmax}(\ell). \quad (12)$$

This late fusion preserves the lesion-grounded prediction from the graph branch while incorporating holistic image context from the global branch. It helps maintain reliable grading when lesions are sparse, missed, or unreliably segmented.

D. Graph Reasoning and Optimization

The assembled graph is reasoned over by a GAT [20]. Each node $n_j \in \mathcal{V}$ is assigned a confidence score $s_j \in [0, 1]$ indicating its reliability, and edge-wise gating weights are computed from the confidence of both connected nodes to control information propagation.

For *lesion nodes*, the confidence is defined as the prediction score from the lesion segmentation model. For *intermediate nodes*, it is computed as the average confidence of their associated lesion nodes, reflecting aggregated reliability at categorical semantic or regional level. For the *anatomical node*, confidence is aggregated from its associated categorical nodes, propagating lesion-level reliability up to the anatomical level. As for the *image-level semantic node*, the confidence score is set to 1, as it is independent of lesion segmentation.

The message passed from node j to node k is gated by both endpoints,

$$m_{jk} = g(s_j) \cdot g(s_k) \cdot \alpha_{jk} \cdot \mathbf{W}(h_j), \quad g(s) = \sigma(\lambda s + \beta), \quad (13)$$

where α_{jk} is the softmax-normalized GAT attention weight [20], $\mathbf{W}$ a learnable projection, h_j the feature of node j , and λ, β learnable gating parameters.

Each node is then updated by aggregating its gated messages, $h'_k = \sigma(\sum_{j \in \mathcal{N}(k)} m_{jk})$. After L layers, a graph-level readout yields the graph-branch prediction ℓ^g , which is fused with the global branch via Eq. 12. The framework is trained end-to-end with a cross-entropy objective on $\hat{\mathbf{p}}$.

IV. EXPERIMENTS

A. Experimental Setup

1) *Datasets*: We evaluate PARAGraph on three public DR grading datasets: DDR [23], Messidor-2 [24], [25], and APTOS [26]. For DDR, we use the official test set. The training set is obtained by merging the official training and validation splits, removing ungradable images, and randomly

sampling 80% of the remaining data. Messidor-2 and APTOS contain 1,744 and 2,013 gradable images, respectively, with low-quality APTOS images removed. Since they provide no official splits, we randomly split each dataset into training and test sets at a 4:1 ratio. No separate validation set is used. We report the mean performance over five random splits for all datasets.

2) *Evaluation Metrics and Baseline Methods*: Following [4], we use QWK, ACC, macro-F1, and SPE for evaluation. QWK measures ordinal agreement, ACC and macro-F1 measure overall and class-balanced classification performance, and SPE measures negative-case identification. We compare PARAGraph with eight baselines: DenseNet-121 [10], EfficientNet-B7 [11], CABNet [3], ViT-Large [13], Swin-Large [27], RetFound [14], GREEN [6], and QAGCN [17]. GREEN and QAGCN represent patch-level and image-level graph paradigms, respectively, while PARAGraph builds a within-image anatomy-aware graph. Most baselines are trained at 1024×1024 , whereas RetFound and QAGCN follow their pretrained 224×224 setting. PARAGraph uses 1024×1024 inputs for OD and lesion segmentation, and a 512×512 Swin backbone for feature extraction.

3) *Implementation Details*: Images are resized to 1024×1024 using bilinear interpolation. Experiments are conducted in PyTorch 2.8.0 on one NVIDIA RTX 5090 GPU. We train the model with AdamW using a batch size of 8, an initial learning rate of 1×10^{-4} , and cosine annealing. The lesion, OD, and fovea segmentation models are pretrained on IDRid [9] and FGADR [28], and are frozen during DR grading. Lesion nodes are localized from frozen UNet [29] masks. Their visual embeddings are obtained by grid-sampling multi-scale OD-anchored encoder features at lesion centers, followed by per-scale projection and fusion. The OD/anatomical node is encoded similarly at the disc center.

B. Experimental Results

1) *Quantitative Results*: Table I reports results on Messidor-2, APTOS, and DDR. PARAGraph achieves the best QWK on all three datasets, with scores of 88.47, 93.85, and 88.62, outperforming the second-best method by +0.65, +2.32, and +1.26, respectively. The gains are especially clear on APTOS and DDR, suggesting better preservation of the ordinal severity structure.

PARAGraph also achieves the highest ACC on all datasets and the highest SPE on Messidor-2 and DDR. For macro-F1, it ranks first on APTOS by a clear margin and second on Messidor-2 and DDR. Compared with the graph-based baselines GREEN and QAGCN, PARAGraph is consistently stronger across datasets, indicating the advantage of clinically defined within-image graph structures over patch-level graph modeling or batch-level image relations.

PARAGraph further substantially outperforms RetFound on DDR, with 88.62 versus 63.75 QWK. This suggests that a holistic foundation-model representation alone may be insufficient for fine-grained DR grading when small and low-contrast lesions are important. In contrast, PARAGraph detects lesions

TABLE I: Performance comparison on Messidor, APTOS and DDR. Best results are shown in **bold**, and second-best results are underlined.

Dataset	Metric	PARAGraph	QAGCN	GREEN	Swin-L	ViT	EfficientNet	DenseNet	CABNet	RetFound
Messidor	QWK	88.47±1.03	41.49±11.91	36.24±4.32	<u>87.82±1.87</u>	83.23±1.28	85.29±0.94	82.88±2.12	84.19±1.90	71.16±3.72
	ACC	80.46±1.25	56.26±3.75	45.23±4.30	<u>78.16±1.63</u>	73.28±2.31	75.46±2.17	73.85±1.59	75.52±3.45	59.94±4.48
	F1	69.60±3.08	29.35±6.17	30.48±5.09	71.96±2.19	65.45±2.63	65.40±2.98	66.27±3.52	67.83±3.88	54.72±3.19
	SPE	93.62±0.45	86.19±1.67	85.42±0.79	<u>93.46±0.35</u>	91.33±0.64	92.19±0.40	91.67±0.48	92.37±0.63	88.45±0.77
APTOS	QWK	93.85±0.25	90.84±0.73	78.47±2.91	91.16±1.19	91.18±1.49	89.03±1.38	90.67±1.48	90.59±1.32	<u>91.53±1.54</u>
	ACC	88.61±0.55	84.03±1.71	75.65±0.85	<u>87.50±0.85</u>	86.00±2.20	84.65±2.15	86.05±1.84	87.25±0.89	<u>86.50±2.10</u>
	F1	75.43±1.05	65.44±3.81	49.80±0.79	<u>68.80±2.53</u>	65.90±3.48	60.58±3.93	66.36±4.49	66.99±1.87	65.56±5.41
	SPE	<u>97.06±0.12</u>	96.11±0.37	93.77±0.36	97.13±0.18	96.62±0.49	96.24±0.60	96.81±0.37	96.92±0.27	96.78±0.54
DDR	QWK	88.62±0.20	72.29±3.07	69.72±0.66	87.36±0.84	81.08±0.76	83.94±1.11	79.97±1.01	82.89±0.73	63.75±1.96
	ACC	84.99±0.50	65.75±2.27	61.42±2.55	<u>84.30±0.86</u>	71.87±4.19	82.31±0.87	78.93±1.57	81.45±0.37	65.39±5.51
	F1	<u>71.10±1.12</u>	48.55±3.07	47.71±1.33	72.58±1.14	58.34±2.39	66.02±1.53	65.44±1.63	65.34±1.17	43.41±4.32
	SPE	95.43±0.15	89.33±0.78	88.72±0.30	<u>95.16±0.29</u>	92.14±0.57	94.39±0.31	93.32±0.34	93.98±0.23	89.11±0.61

TABLE II: Ablation on DDR (QWK, mean over five splits). Top: the hierarchical graph is built up node level by node level; bottom: each component is removed from the full model.

Variant	QWK	Δ
Backbone (OD + global, no lesion graph)	87.85	–
+ lesion nodes	88.00	+0.15
+ categorical nodes	88.31	+0.46
+ regional nodes (Full)	88.62	+0.77
Full	88.62	–
– OD positional encoding	88.29	–0.33
– medical-prior fusion	87.74	–0.88
– late fusion (global logits)	88.23	–0.39
– global pathway (early+late)	86.80	–1.82

at high resolution and reasons over lesion-grounded evidence within an anatomy-aware graph. These consistent improvements validate the effectiveness of the proposed framework.

2) *Ablation Study*: We ablate each component of PARAGraph on DDR, the largest benchmark, and report the mean QWK over five random splits (Table II).

Hierarchical graph and clinical priors. We examine the effect of progressively adding lesion, categorical, and regional nodes. From a backbone-only model with OD and global nodes but no lesion graph, QWK increases from 87.85 to 88.62 (+0.77), showing the benefit of hierarchical lesion aggregation. Removing medical-prior fusion causes the largest drop (–0.88), indicating that lesion coordinates, type, and area provide important clinical cues for anatomy-aware graph reasoning.

Global context fusion. Removing late fusion, i.e., the global-branch logits, reduces QWK by 0.39, while removing the entire global pathway reduces it by 1.82. This suggests that early fusion contributes more substantially, and that early and late fusion are complementary. Together, they provide holistic context beyond lesion-grounded evidence.

OD-anchored positional encoding. Disabling the OD-anchored positional bias lowers QWK across all five splits, with an average drop of 0.33, confirming that anatomy-

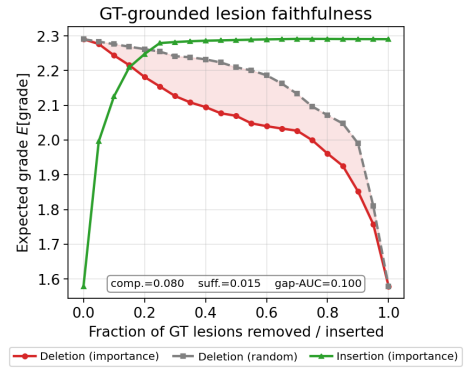

Fig. 2: GT-grounded faithfulness on DDR: deleting important lesions degrades the prediction faster than random deletion.

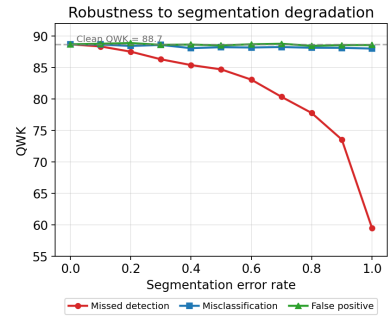

Fig. 3: Robustness on DDR under missed detections and false positives: PARAGraph degrades gracefully rather than catastrophically.

anchored encoding provides useful spatial information for node feature extraction.

3) *Interpretability and Robustness: Lesion-level faithfulness.* To verify that predictions are grounded in real lesions, we evaluate PARAGraph on DDR test images with pixel-level ground-truth lesion masks (n=56). We replace the segmentor outputs with ground-truth masks and compute each lesion’s leave-one-out importance as the change in predicted expected

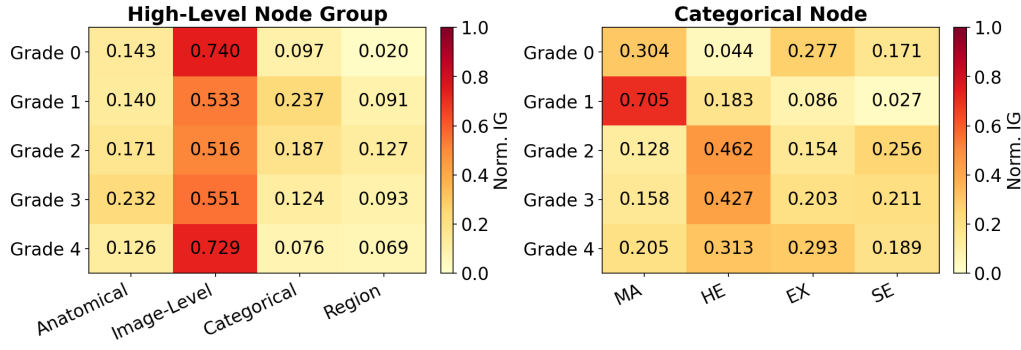

Fig. 4: Integrated-Gradients node attribution per grade (correctly classified test cases). *Left*: high-level node groups; *right*: per-lesion-type categorical attribution. Microaneurysms drive Grade 1 and hemorrhages drive Grades 2–3, while the image-level node dominates the two extremes (Grade 0/4).

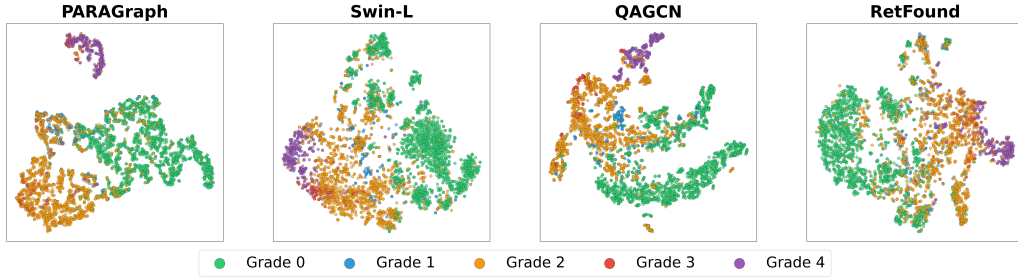

Fig. 5: t-SNE visualization of feature embeddings on the DDR dataset.

grade after removing it. We then analyze deletion and insertion curves [30] (Fig. 2). Lesions ranked as more important have a stronger effect on prediction. Deleting them degrades performance faster than random deletion, with a deletion-gap AUC of 0.100. Removing the top-20% most important lesions reduces the predicted-class probability by 0.080, while retaining only them changes it by only 0.015 [31]. This suggests that PARAGraph bases its prediction on a small set of faithful lesion evidence rather than spurious image cues.

Node attribution. We further apply Integrated Gradients [32] to attribute each grade to the graph nodes, aggregated over correctly classified test images (Fig. 4). The lesion-type attribution is clinically consistent: microaneurysms contribute most to Grade 1, while hemorrhages are more important for Grades 2–3. The node-group attribution shows a clear pattern. The image-level semantic node dominates at the two severity extremes, Grade 0 and Grade 4, whereas lesion-grounded categorical and regional nodes contribute more to the intermediate non-proliferative grades. This is consistent with clinical reasoning. Healthy eyes contain little lesion evidence, so the model relies more on holistic image context. In NPDR, discrete lesions provide the main diagnostic evidence. In PDR, key signs such as neovascularization are not included among the four segmented lesion types, so global semantic information becomes more important. These results suggest that PARAGraph uses lesion-grounded evidence when discrete lesions are diagnostic and holistic context when lesion segmentation is insufficient.

Robustness to segmentation degradation. Because PARAGraph builds the graph from lesion segmentation, we stress-test its robustness by injecting controlled mask errors (Fig. 3). QWK decreases gradually when lesions are missed, from 88.7 to 59.5 as the miss rate increases from 0 to 100%. In contrast, lesion misclassification and false positives have little impact, with QWK remaining around 88.

This indicates that PARAGraph relies on real lesion evidence while remaining robust to label noise and spurious detections. Under imperfect segmentation, its performance degrades smoothly rather than catastrophically.

Feature Space Visualization. To qualitatively assess the learned representations, we visualize DDR test-set feature embeddings using t-SNE (Fig. 5). Compared with Swin-L, QAGCN, and RetFound, PARAGraph produces more compact and structured clusters across DR grades. Grade 0 forms a clearly separated healthy cluster, while Grades 1–3 show a gradual transition consistent with increasing non-proliferative severity. Grade 4 forms a distinct cluster apart from this continuum, suggesting that proliferative DR is not represented as a simple extension of earlier grades.

This pattern is consistent with our attribution analysis. Grades 1–3 are mainly differentiated by lesion-level evidence such as MA, HE, EX, and SE, whereas Grade 4 relies more on holistic image context related to neovascularization and other diffuse changes beyond the segmented lesion categories. In contrast, the baseline methods show weaker separation, noisier clusters, or broadly intermixed grades. These results

suggest that PARAGraph learns a more clinically meaningful representation that separates healthy, non-proliferative, and proliferative cases more clearly.

V. CONCLUSION

In this paper, we presented **PARAGraph**, a pathology-anatomy-aware hierarchical graph for DR grading. PARAGraph reasons over a within-image hierarchical graph of clinically defined nodes, enriched with anatomy-aware priors, OD-anchored positional encoding, and global fusion. Experiments on Messidor-2, APTOS, and DDR show that PARAGraph outperforms strong CNN, transformer, graph-based, and retinal foundation-model baselines. Faithfulness, attribution, and robustness analyses further demonstrate that its predictions are grounded in clinically meaningful lesions and degrade smoothly under imperfect segmentation. Attribution results also reveal a clinically coherent pattern: lesion evidence drives early and intermediate DR grading, while holistic context becomes important for healthy and proliferative cases. A current limitation is that proliferative features such as neovascularization are not explicitly segmented. Future work will incorporate these features and evaluate cross-domain generalization. Overall, PARAGraph highlights the value of clinical structural priors for trustworthy DR grading.

REFERENCES

- [1] D. S. Fong, L. P. Aiello, F. L. Ferris III, and R. Klein, "Diabetic retinopathy," *Diabetes care*, vol. 27, no. 10, 2004.
- [2] J. W. Yau, S. L. Rogers, R. Kawasaki, E. L. Lamoureux, J. W. Kowalski, T. Bek, S.-J. Chen, J. M. Dekker, A. Fletcher, J. Grauslund *et al.*, "Global prevalence and major risk factors of diabetic retinopathy," *Diabetes care*, vol. 35, no. 3, pp. 556–564, 2012.
- [3] A. He, T. Li, N. Li, K. Wang, and H. Fu, "Cabnet: Category attention block for imbalanced diabetic retinopathy grading," *IEEE Transactions on Medical Imaging*, vol. 40, no. 1, pp. 143–153, 2020.
- [4] V. Gulshan, L. Peng, M. Coram, M. C. Stumpe, D. Wu, A. Narayanaswamy, S. Venugopalan, K. Widner, T. Madams, J. Cuadros *et al.*, "Development and validation of a deep learning algorithm for detection of diabetic retinopathy in retinal fundus photographs," *JAMA*, vol. 316, no. 22, pp. 2402–2410, 2016.
- [5] C. Lam, D. Yi, M. Guo, and T. Lindsey, "Automated detection of diabetic retinopathy using deep learning," *AMIA summits on translational science proceedings*, vol. 2018, p. 147, 2018.
- [6] S. Liu, L. Gong, K. Ma, and Y. Zheng, "Green: a graph residual re-ranking network for grading diabetic retinopathy," in *International conference on medical image computing and computer-assisted intervention*. Springer, 2020, pp. 585–594.
- [7] M. Urooj, A. Banerjee, and S. Gupta, "Xai-med: Explainable knowledge guided neuro-symbolic framework for domain generalization and rare class detection in medical imaging," *arXiv preprint arXiv:2601.02008*, 2026.
- [8] Z. Legault, C. Payout, F. Girard, and F. Chéret, "Graph-based representation of retinal lesions for an interpretable diagnosis of diabetic retinopathy," in *Medical Imaging 2025: Computer-Aided Diagnosis*, vol. 13407. SPIE, 2025, pp. 45–54.
- [9] P. Porwal, S. Pachade, R. Kumble, M. Kokare, G. Deshmukh, V. Sahasrabudhe, and F. Meriaudeau, "Indian diabetic retinopathy image dataset (idrid): A database for diabetic retinopathy screening research," *Data*, vol. 3, no. 3, 2018.
- [10] G. Huang, Z. Liu, L. Van Der Maaten, and K. Q. Weinberger, "Densely connected convolutional networks," in *Proceedings of the IEEE conference on computer vision and pattern recognition*, 2017, pp. 4700–4708.
- [11] M. Tan and Q. Le, "Efficientnet: Rethinking model scaling for convolutional neural networks," in *International conference on machine learning*. PMLR, 2019, pp. 6105–6114.
- [12] C. Payout, R. Duval, M. C. Boucher, and F. Chéret, "Focused attention in transformers for interpretable classification of retinal images," *Medical Image Analysis*, vol. 82, p. 102608, 2022.
- [13] A. Dosovitskiy, L. Beyer, A. Kolesnikov, D. Weissenborn, X. Zhai, T. Unterthiner, M. Dehghani, M. Minderer, G. Heigold, S. Gelly *et al.*, "An image is worth 16x16 words: Transformers for image recognition at scale," *arXiv preprint arXiv:2010.11929*, 2020.
- [14] Y. Zhou, M. A. Chia, S. K. Wagner, M. S. Ayhan, D. J. Williamson, R. R. Struyven, T. Liu, M. Xu, M. G. Lozano, P. Woodward-Court *et al.*, "A foundation model for generalizable disease detection from retinal images," *Nature*, vol. 622, no. 7981, pp. 156–163, 2023.
- [15] B. Zhou, A. Khosla, A. Lapedriza, A. Oliva, and A. Torralba, "Learning deep features for discriminative localization," in *Proceedings of the IEEE conference on computer vision and pattern recognition*, 2016, pp. 2921–2929.
- [16] R. R. Selvaraju, M. Cogswell, A. Das, R. Vedantam, D. Parikh, and D. Batra, "Grad-cam: Visual explanations from deep networks via gradient-based localization," in *Proceedings of the IEEE international conference on computer vision*, 2017, pp. 618–626.
- [17] Z. Akter, J. I. Ahad, M. M. Farhan, and R. Khan, "Graph-enhanced deep learning for diabetic retinopathy diagnosis: A quality-aware and uncertainty-driven approach," *PLOS Computational Biology*, vol. 21, no. 12, p. e1013745, 2025.
- [18] Y. Guo, H. Du, Z. Zhang, Y. Wang, D. Li, and D. Li, "Pranet: Pathological relationship perception and dual attention guided network for diabetic retinopathy grading," *Applied Intelligence*, vol. 56, no. 1, p. 1, 2026.
- [19] Y. Wang, L. Wang, Z. Guo, S. Song, and Y. Li, "A graph convolutional network with dynamic weight fusion of multi-scale local features for diabetic retinopathy grading," *Scientific reports*, vol. 14, no. 1, p. 5791, 2024.
- [20] P. Veličković, G. Cucurull, A. Casanova, A. Romero, P. Lio, and Y. Bengio, "Graph attention networks," *arXiv preprint arXiv:1710.10903*, 2017.
- [21] A. Vaswani, N. Shazeer, N. Parmar, J. Uszkoreit, L. Jones, A. N. Gomez, Ł. Kaiser, and I. Polosukhin, "Attention is all you need," *Advances in neural information processing systems*, vol. 30, 2017.
- [22] S. Lloyd, "Least squares quantization in pcm," *IEEE transactions on information theory*, vol. 28, no. 2, pp. 129–137, 1982.
- [23] T. Li, Y. Gao, K. Wang, S. Guo, H. Liu, and H. Kang, "Diagnostic assessment of deep learning algorithms for diabetic retinopathy screening," *Information Sciences*, vol. 501, pp. 511–522, 2019.
- [24] M. D. Abramoff, J. C. Folk, D. P. Han, J. D. Walker, D. F. Williams, S. R. Russell, P. Massin, B. Cochener, P. Gain, L. Tang *et al.*, "Automated analysis of retinal images for detection of referable diabetic retinopathy," *JAMA ophthalmology*, vol. 131, no. 3, pp. 351–357, 2013.
- [25] E. Decencière, X. Zhang, G. Cazuguel, B. Lay, B. Cochener, C. Trone, P. Gain, R. Ordonez, P. Massin, A. Erginay, B. Charton, and J.-C. Klein, "Feedback on a publicly distributed image database: The messidor database," *Image Analysis & Stereology*, vol. 33, p. 231, 08 2014.
- [26] Karthik, Maggie, and S. Dane, "Aptos 2019 blindness detection," Kaggle competition, 2019. [Online]. Available: <https://www.kaggle.com/competitions/aptos2019-blindness-detection>
- [27] Z. Liu, Y. Lin, Y. Cao, H. Hu, Y. Wei, Z. Zhang, S. Lin, and B. Guo, "Swin transformer: Hierarchical vision transformer using shifted windows," in *Proceedings of the IEEE/CVF international conference on computer vision*, 2021, pp. 10 012–10 022.
- [28] Y. Zhou, B. Wang, L. Huang, S. Cui, and L. Shao, "A benchmark for studying diabetic retinopathy: segmentation, grading, and transferability," *IEEE transactions on medical imaging*, vol. 40, no. 3, pp. 818–828, 2020.
- [29] O. Ronneberger, P. Fischer, and T. Brox, "U-net: Convolutional networks for biomedical image segmentation," in *International Conference on Medical image computing and computer-assisted intervention*. Springer, 2015, pp. 234–241.
- [30] V. Petsiuk, A. Das, and K. Saenko, "Rise: Randomized input sampling for explanation of black-box models," *arXiv preprint arXiv:1806.07421*, 2018.
- [31] J. DeYoung, S. Jain, N. F. Rajani, E. Lehman, C. Xiong, R. Socher, and B. C. Wallace, "Eraser: A benchmark to evaluate rationalized nlp models," in *Proceedings of the 58th annual meeting of the association for computational linguistics*, 2020, pp. 4443–4458.
- [32] M. Sundararajan, A. Taly, and Q. Yan, "Axiomatic attribution for deep networks," in *International conference on machine learning*. PMLR, 2017, pp. 3319–3328.