Medical VQA Examples

I. Target question and compatible witness

Q: Is there any evidence of pneumothorax in the radiograph?



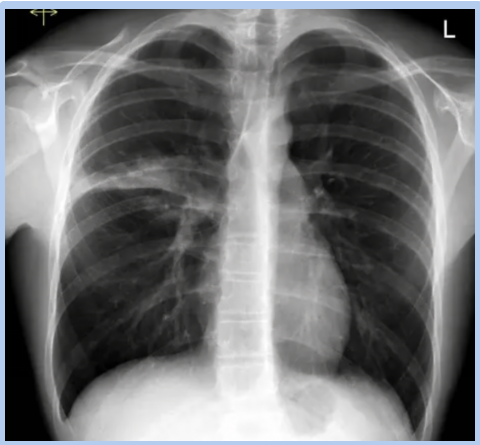

Target t | A = No

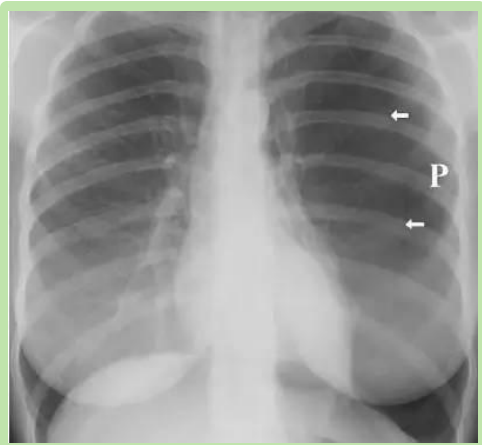

Neighbor n | A = Yes

II. Paired visual observations

b1 Regional density

- t** Patchy upper-zone opacity.
- n** A more lucent peripheral region.



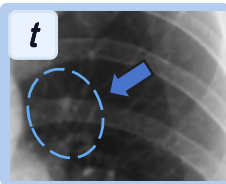

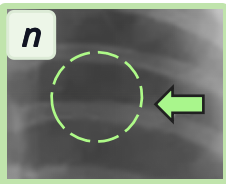

b2 Pleural boundary

- t** Markings extend toward the chest wall.
- n** Retracted lung edge borders peripheral lucency.



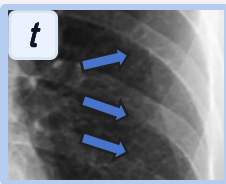

b3 Regional extent

- t** Dense region is localized superiorly.
- n** Lucency extends along the lateral hemithorax.



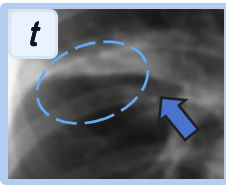

III. Evidence scoring and selection

Candidate factor	$G_{own} \uparrow$	$G_{cross} \downarrow$	$U = G_{own} - 2G_{cross}$	Decision
b1 Regional density	0.85	0.30	0.25	× Reject
b2 Pleural boundary	1.10	0.07	0.96	✓ Select
b3 Regional extent	0.50	0.21	0.08	× Reject