

Task A : Medical VQA



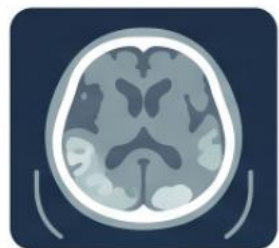

Which lobe is primarily affected by the abnormal hyperintense lesion?

- ☐ **A : Frontal**
- ☐ **B : Parietal**
- ☒ **C : Temporal**
- ☐ **D : Occipital**

Task B : Medical Report Generation



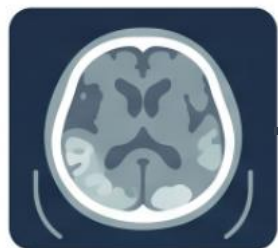

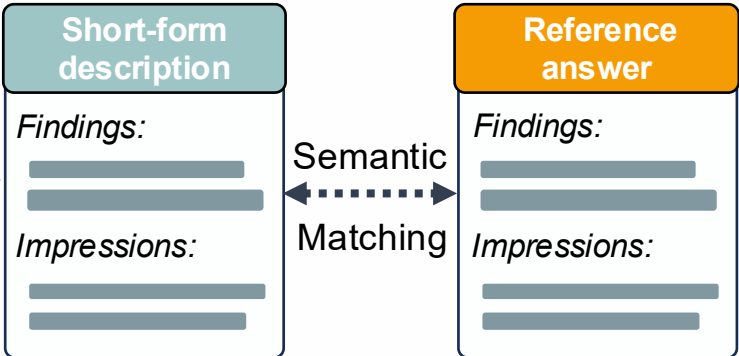

Task C : Patient-Oriented Medical Report Interpretation

