Source prompt	Real CXR	SD1.5	PixArt-Σ	SD3.5	Sana	FLUX.1-Dev	JustLLMGRPO
Case 1 An enteric tube traverses below the diaphragm coiled within the stomach, coursing inferiorly out of view, with tip seen in the ...							
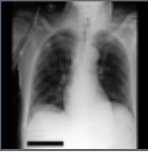

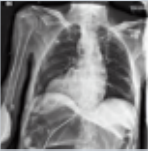

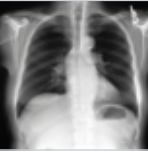

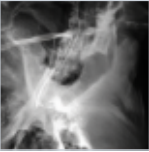

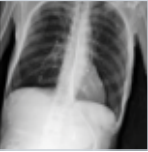

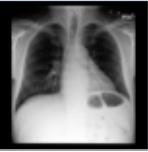

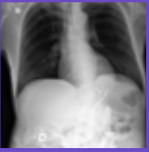

Case 2 Left-sided PICC line remains in unchanged position.							
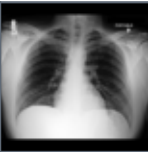

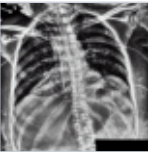

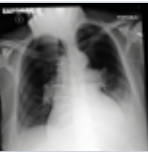

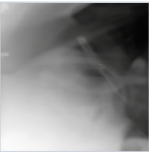

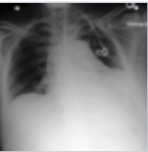

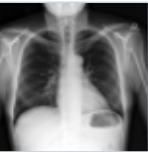

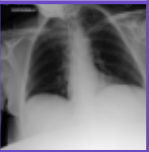

Case 3 Right PICC ends in the low SVC in appropriate position.							
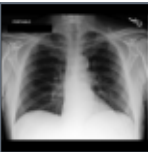

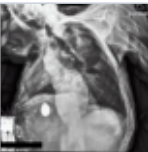

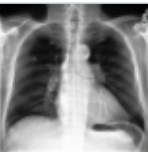

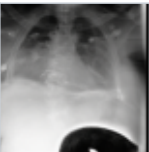

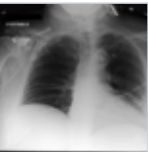

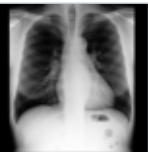

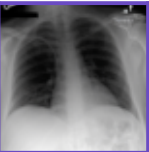

Case 4 The lower parts of the nasogastric tube are now visible.							
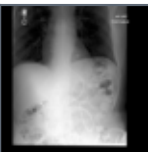

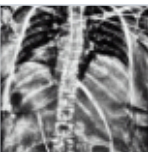

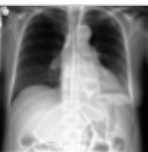

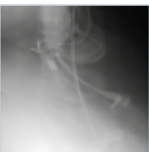

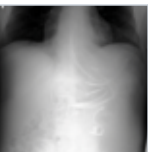

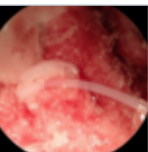

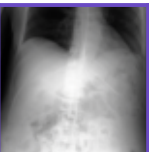

Case 5 Right-sided PICC line with distal tip projecting over the low SVC.							
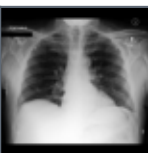

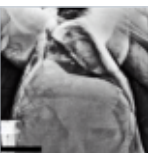

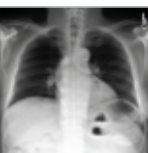

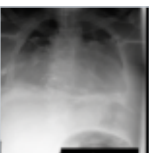

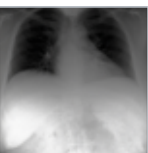

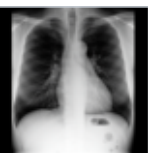

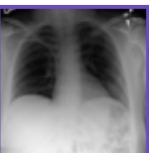

Case 6 The ET tube sits 1 cm above the carina. An endogastric tube courses inferiorly and out of the field of view.							
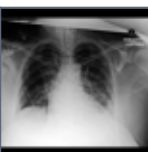

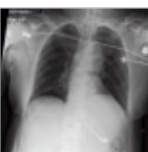

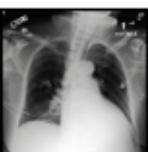

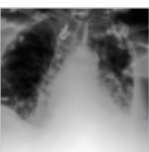

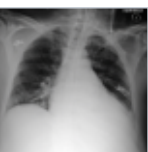

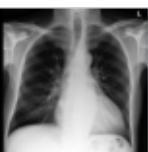

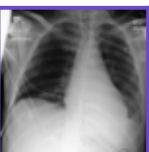

Case 7 An endotracheal tube has been repositioned, with tip now terminating in the proximal right main bronchus.				