Source prompt	Real CXR	SD1.5	PixArt-Σ	SD3.5	Sana	FLUX.1-Dev	JustLLMGRPO
Case 1 The lungs are well expanded and clear . Cardiomedial silhouette is unremarkable . There is no pneumothorax or ...							
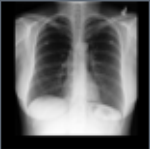

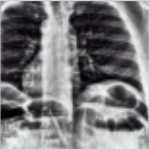

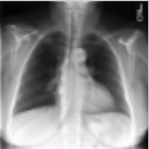

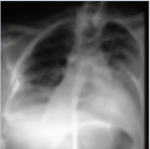

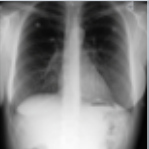

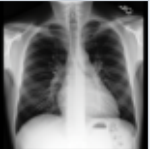

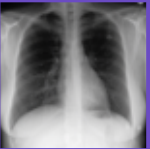

Case 2 Normal size of the cardiac silhouette. Normal hilar and mediastinal contours. No pneumonia, no pulmonary edema, no pleural ...							
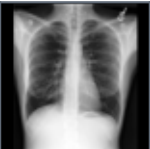

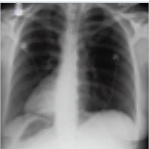

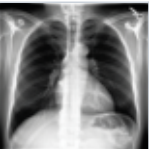

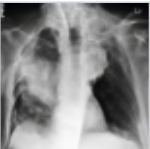

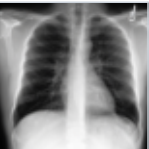

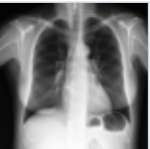

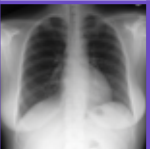

Case 3 The lungs are well expanded and clear . There is no focal consolidation, effusion, or pneumothorax. Cardiac and mediastinal contours ...							
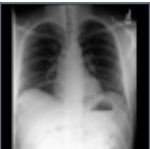

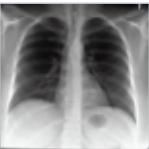

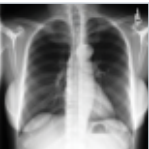

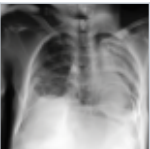

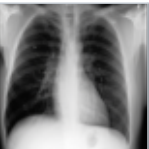

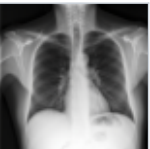

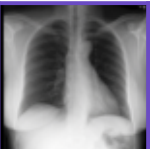

Case 4 Given slightly low lung volumes, the lungs are clear of confluent consolidation or effusion. Cardiomedial ...							
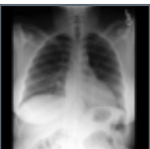

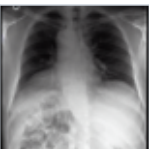

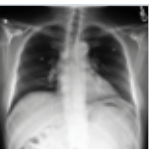

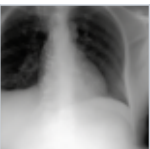

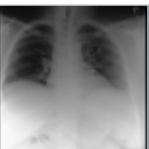

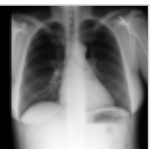

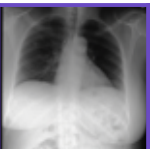

Case 5 Normal lung volumes. Normal size of the cardiac silhouette. Normal hilar and mediastinal contours. No pleural effusions.							
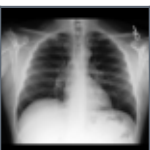

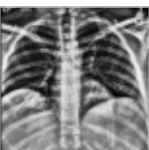

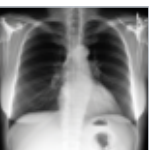

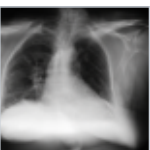

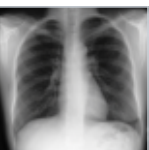

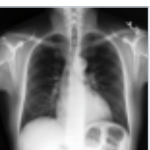

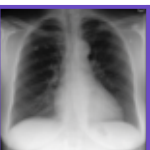

Case 6 No focal consolidation, pleural effusion, pneumothorax, or pulmonary edema is evident on this view.							
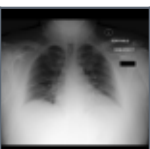

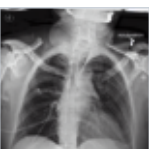

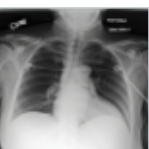

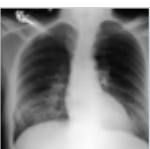

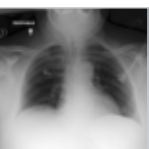

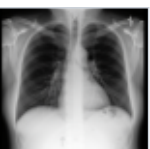

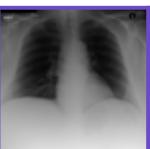

Case 7 Lungs are clear . There is no focal consolidation, effusion, or pneumothorax. The cardiomedial silhouette is normal .							