Source prompt	Real CXR	SD1.5	PixArt-Σ	SD3.5	Sana	FLUX.1-Dev	JustLLMGRPO
Case 1 Interval increase in size of the right-sided pleural effusion . Interval increase in size of the left-sided pleural effusion .							
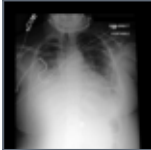

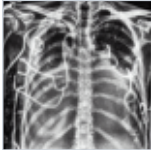

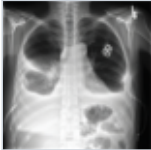

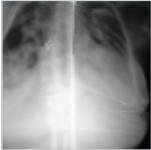

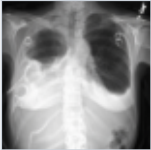

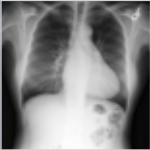

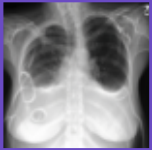

Case 2 There has been interval removal of a large volume of right pleural effusion with subsequent re-expansion of the right lung and ...							
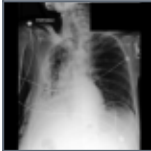

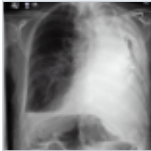

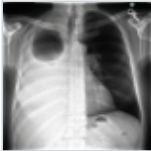

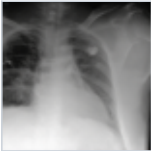

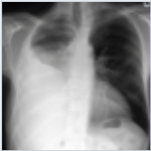

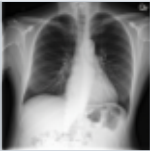

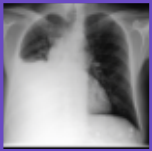

Case 3 Small right pleural effusion is demonstrated.							
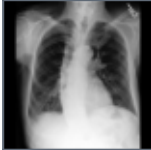

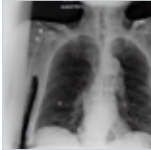

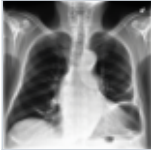

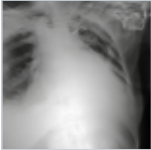

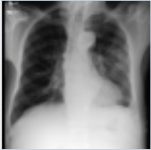

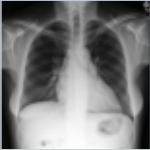

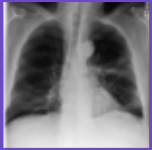

Case 4 Large right pleural effusion is conspicuous.							
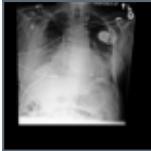

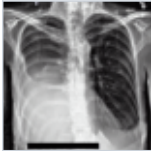

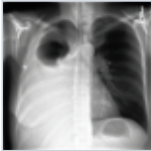

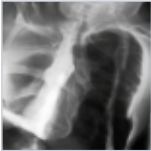

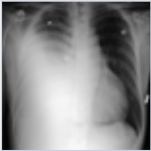

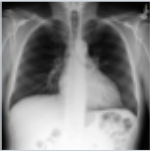

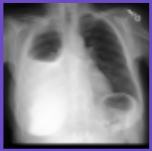

Case 5 There are persistent bilateral pleural effusions , right greater than left .							
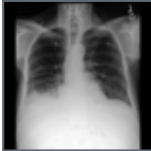

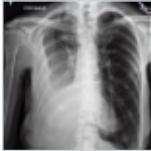

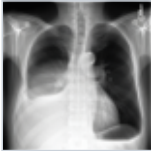

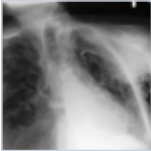

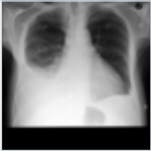

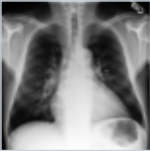

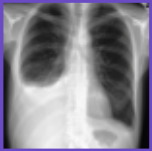

Case 6 Cardiomegaly, bilateral layering pleural effusions are slightly worsened.							
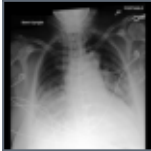

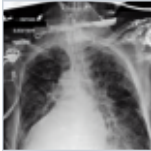

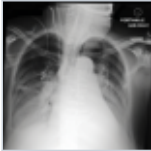

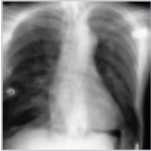

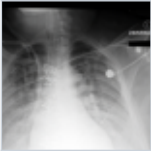

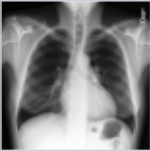

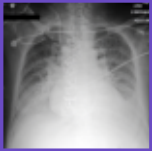

Case 7 Small bilateral pleural effusions are present.		