Lung Opacity

Seven matched prompts

Source prompt	Real CXR	SD1.5	PixArt-Σ	SD3.5	Sana	FLUX.1-Dev	JustLLMGRPO
Case 1 The left lung apex shows greater opacity medially than the right .							
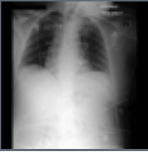

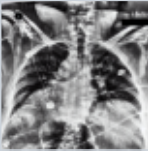

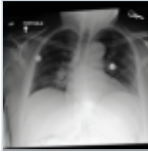

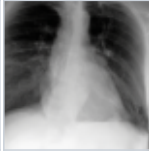

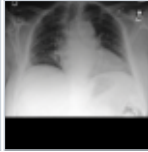

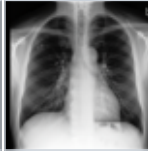

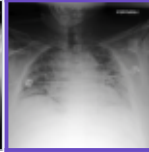

Case 2 Interval improvement in extent of widespread alveolar opacities , likely due to improving pulmonary edema.							
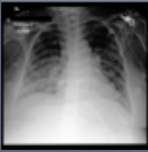

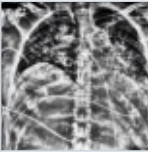

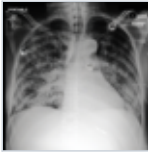

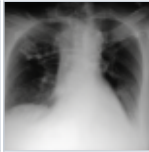

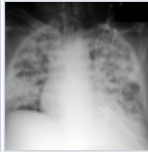

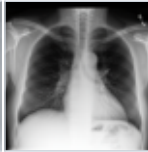

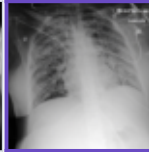

Case 3 Increased bilateral perihilar opacities concerning for pulmonary edema superimposed on chronic lung disease.							
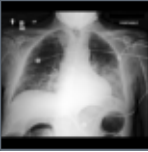

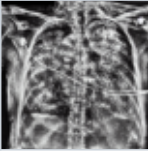

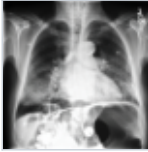

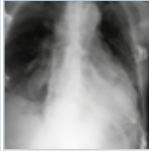

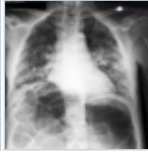

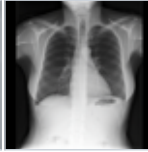

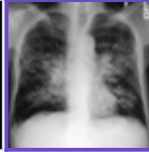

Case 4 There are increased bilateral lung opacities most pronounced at the bilateral lung bases.							
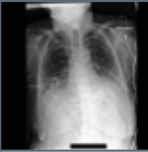

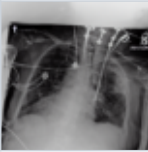

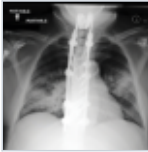

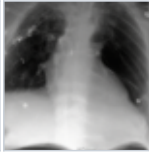

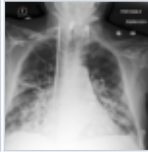

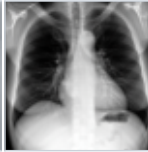

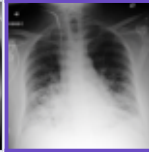

Case 5 Hazy opacification at the bases suggests layering pleural effusions with atelectatic changes.							
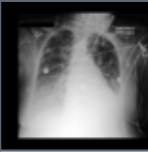

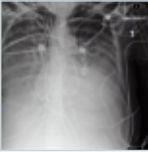

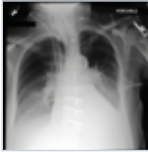

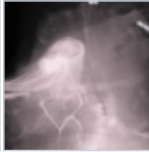

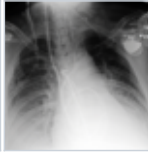

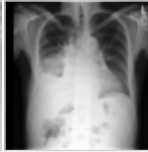

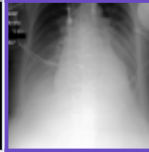

Case 6 Hazy opacity projecting over the left hemi thorax may be due to a layering pleural effusion with overlying atelectasis.							
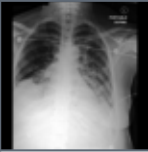

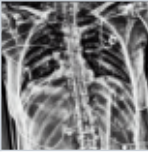

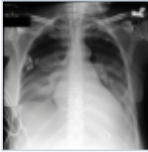

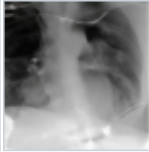

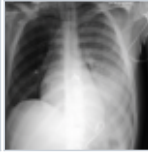

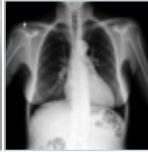

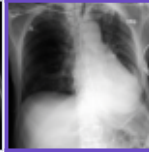

Case 7 The right upper lobe opacity is no longer present which likely represents resolved right upper lobe atelectasis.			