# Atelectasis

Seven matched prompts

| Source prompt                                                                                                                           | Real CXR                                                                            | SD1.5                                                                               | PixArt-Σ                                                                            | SD3.5                                                                               | Sana                                                                                 | FLUX.1-Dev                                                                            | JustLLMGRPO                                                                           |
|-----------------------------------------------------------------------------------------------------------------------------------------|-------------------------------------------------------------------------------------|-------------------------------------------------------------------------------------|-------------------------------------------------------------------------------------|-------------------------------------------------------------------------------------|--------------------------------------------------------------------------------------|---------------------------------------------------------------------------------------|---------------------------------------------------------------------------------------|
| <b>Case 1</b><br>There has been interval appearance of <b>bilateral</b> pleural effusions and associated <b>bibasilar atelectasis</b> . |    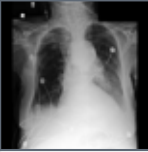 |    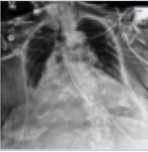 |    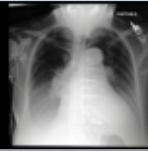 |    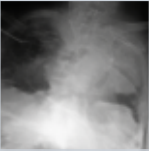 |    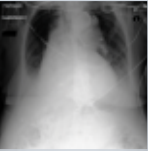 |    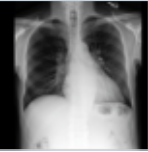 |    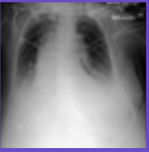 |
| <b>Case 2</b><br>There is increased pulmonary vascular engorgement and <b>bibasilar atelectasis</b> .                                   |    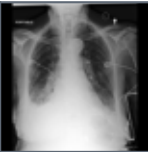 |    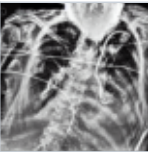 |    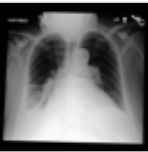 |    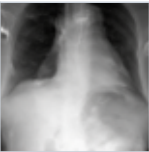 |    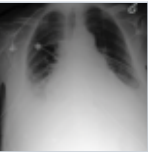 |    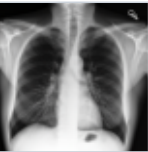 |    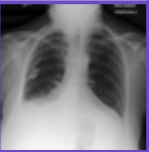 |
| <b>Case 3</b><br>Areas of <b>atelectasis</b> are seen in the <b>mid</b> and <b>lower left</b> lung zones.                               |    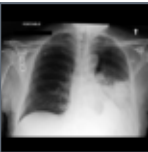 |    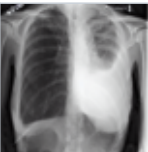 |    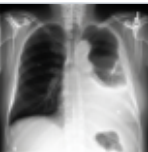 |    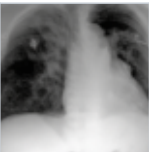 |    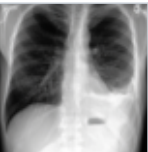 |    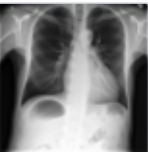 |    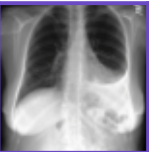 |
| <b>Case 4</b><br>2 views of the chest demonstrate a large <b>left</b> pleural effusion with underlying <b>atelectasis</b> .             |    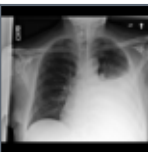 |    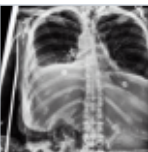 |    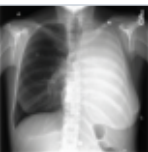 |    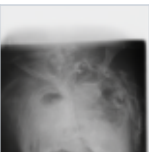 |    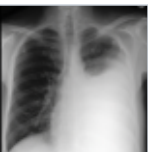 |    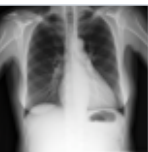 |    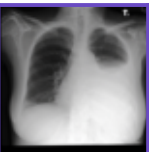 |
| <b>Case 5</b><br>There are <b>bibasilar atelectatic</b> changes.                                                                        |    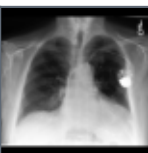 |    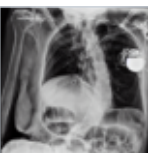 |    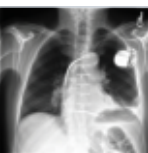 |    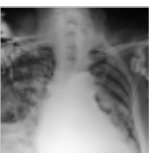 |    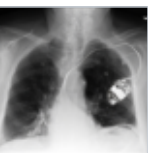 |    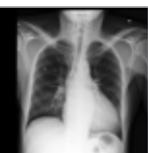 |    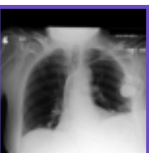 |
| <b>Case 6</b><br><b>Bibasilar atelectasis</b> have increased.                                                                           |  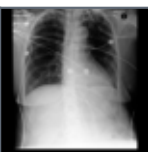 |  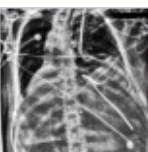 |  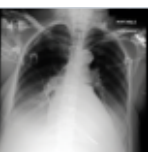 |  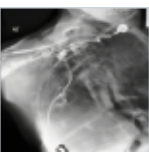 |  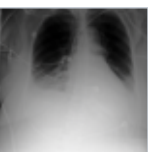 |  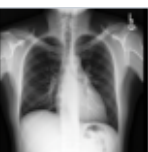 |  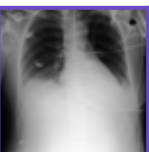 |
| <b>Case 7</b><br><b>Left basal atelectasis</b> has slightly increased.                                                                  |  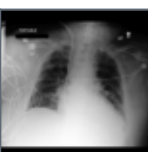 |  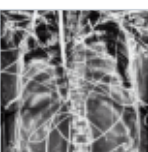 |  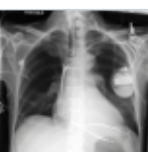 |  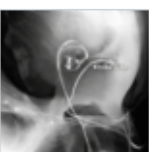 |  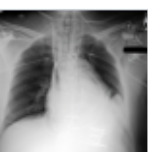 |  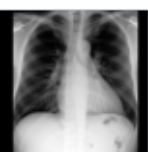 |  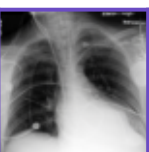 |