Cardiomegaly

Seven matched prompts

Source prompt	Real CXR	SD1.5	PixArt- Σ	SD3.5	Sana	FLUX.1-Dev	JustLLMGRPO
Case 1 Moderate cardiomegaly is present.							
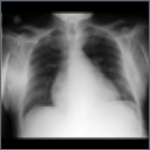

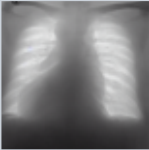

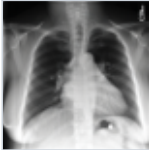

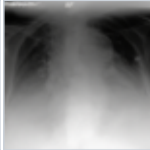

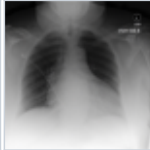

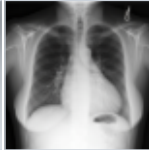

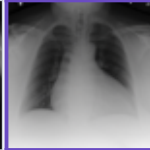

Case 2 Cardiomegaly is severe.							
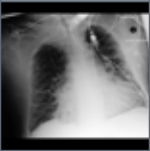

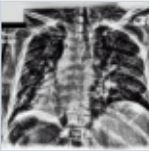

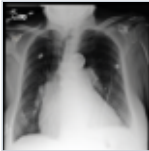

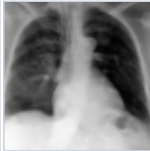

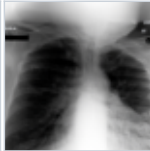

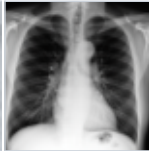

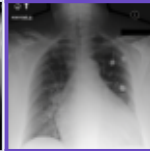

Case 3 Cardiomegaly is substantial.							
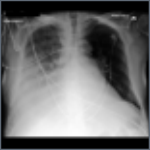

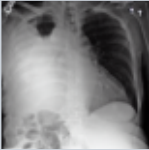

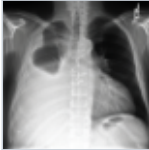

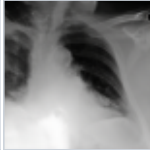

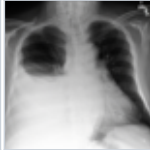

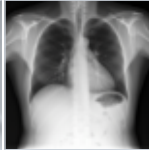

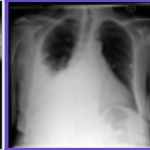

Case 4 Moderate cardiomegaly and elongated tortuous aorta.							
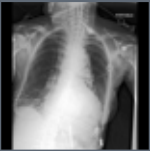

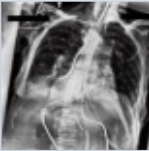

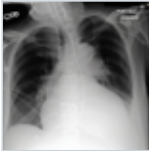

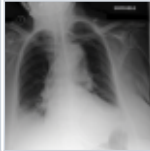

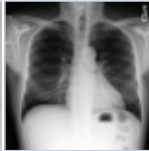

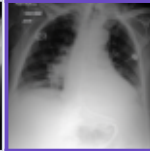

Case 5 Moderate cardiomegaly with left ventricular predominance is noted.							
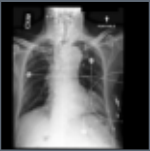

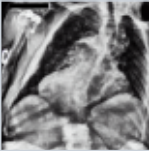

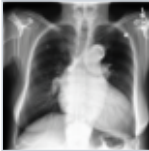

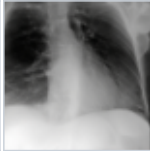

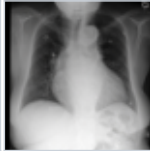

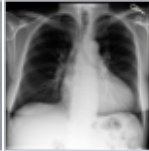

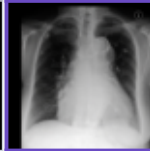

Case 6 Severe cardiomegaly and pulmonary vascular congestion persist.							
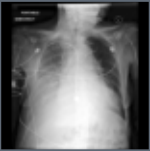

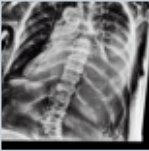

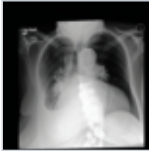

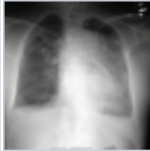

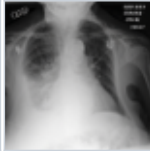

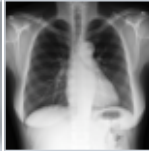

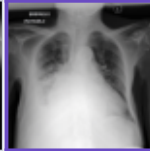

Case 7 New moderate right pleural effusion, small left pleural effusion, increased severe cardiomegaly , and mild pulmonary edema.		