Source prompt	Real CXR	SD1.5	PixArt-Σ	SD3.5	Sana	FLUX.1-Dev	JustLLMGRPO
Case 1 Cardiomegaly is accompanied by pulmonary vascular congestion and mild edema .							
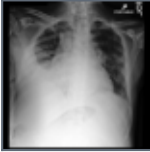

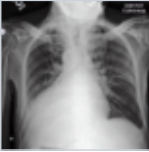

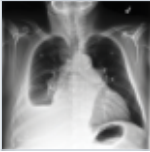

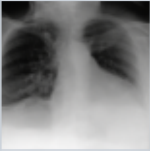

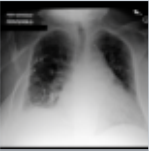

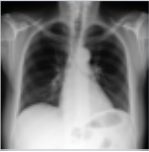

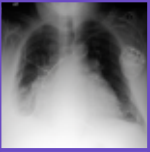

Case 2 Mild pulmonary edema and a triangular opacity in the right midlung.							
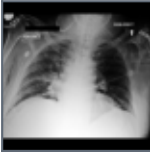

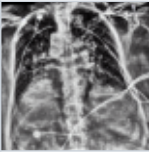

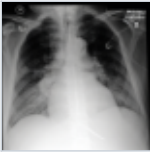

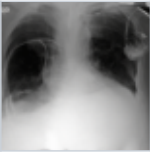

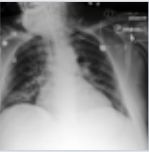

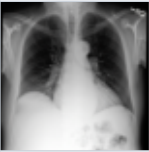

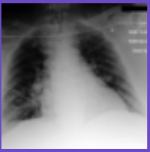

Case 3 There has been interval worsening of moderate pulmonary edema , which is also accentuated by low lung volumes.							
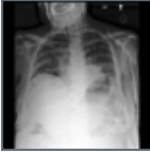

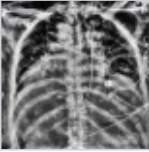

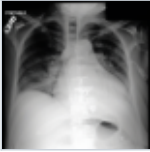

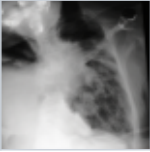

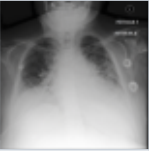

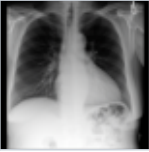

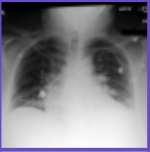

Case 4 Moderate pulmonary edema and mild air in the left lung.							
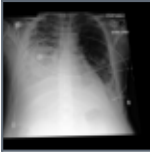

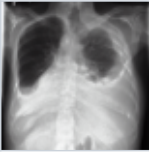

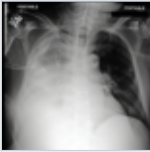

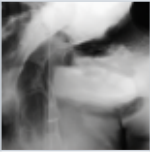

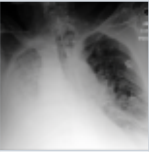

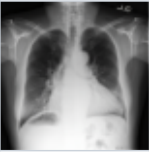

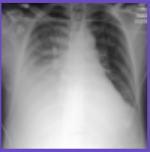

Case 5 There are again seen bilateral pleural effusions and a left retrocardiac opacity as well as some mild pulmonary edema .							
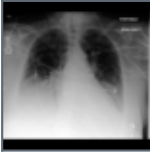

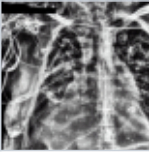

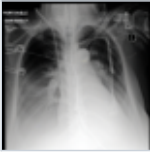

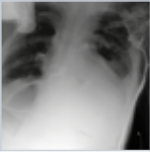

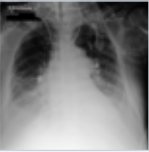

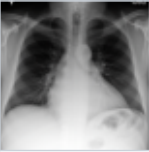

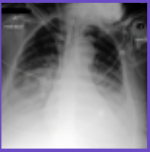

Case 6 Mild pulmonary edema .							
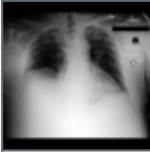

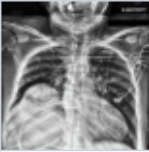

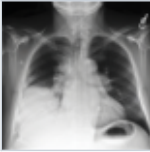

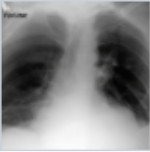

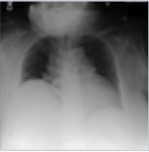

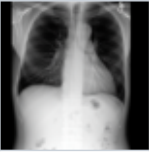

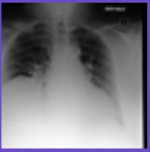

Case 7 There is mild pulmonary edema in the setting of moderate-severe cardiomegaly.		