Pneumonia

Seven matched prompts

Source prompt	Real CXR	SD1.5	PixArt-Σ	SD3.5	Sana	FLUX.1-Dev	JustLLMGRPO
Case 1 There is a new opacity in the left lower lobe, in the retrocardiac region, suggesting pneumonia .							
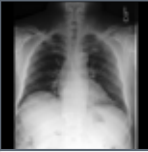

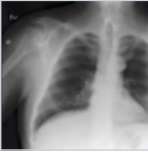

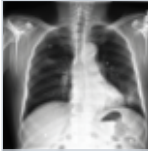

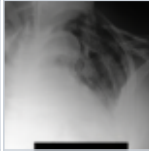

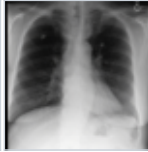

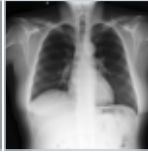

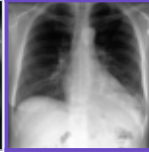

Case 2 In the right infrahilar region, there is an opacity which may represent pneumonia .							
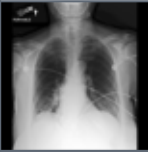

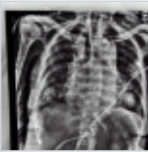

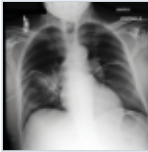

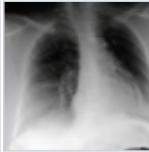

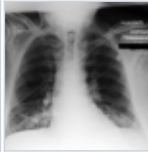

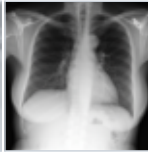

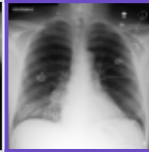

Case 3 Extensive peribronchial opacification, right lung , probably pneumonia .							
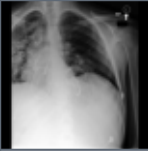

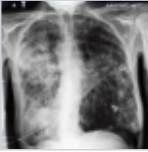

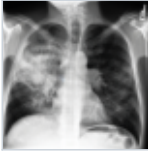

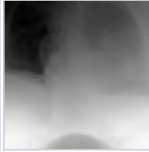

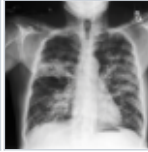

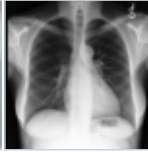

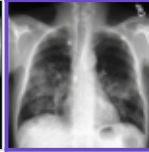

Case 4 Superimposed right lower lobe pneumonia cannot be entirely excluded.							
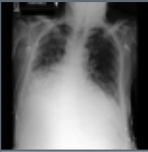

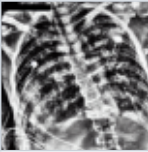

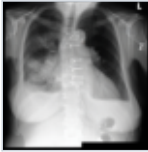

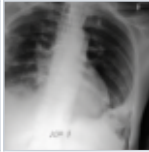

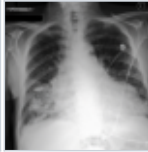

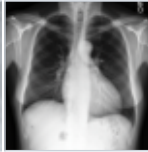

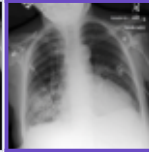

Case 5 Small region of likely pneumonia in the right upper lobe is unchanged.							
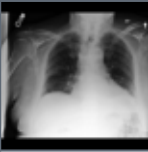

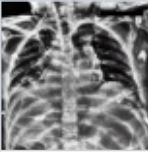

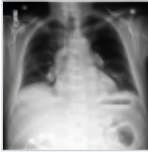

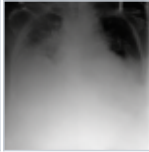

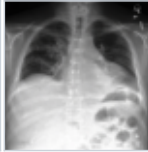

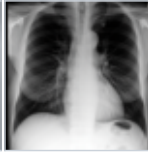

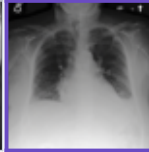

Case 6 There is a right juxtahilar rounded 3.5 cm opacity, which may represent pneumonia or possibly a mass.							
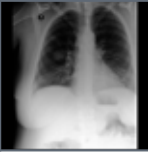

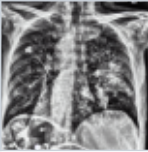

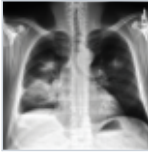

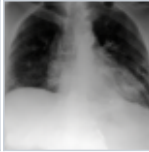

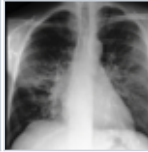

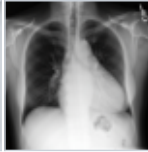

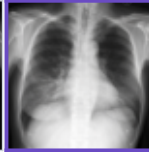

Case 7 Heterogeneous opacification throughout both lungs suggests widespread pneumonia , possibly cavitory.		