Source prompt	Real CXR	SD1.5	PixArt-Σ	SD3.5	Sana	FLUX.1-Dev	JustLLMGRPO
Case 1 Continued blunting of the right costophrenic angle with right basilar opacification that could well represent merely atelectasis, though ...							
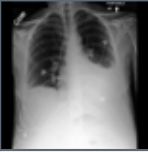

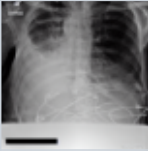

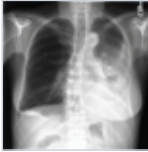

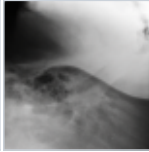

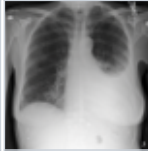

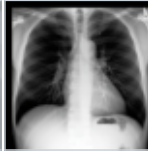

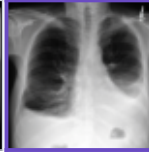

Case 2 Diffuse consolidation in the left lung has slightly improved, while heterogeneous opacities in the right lung have worsened.							
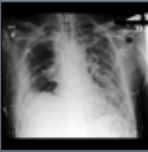

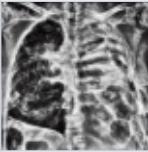

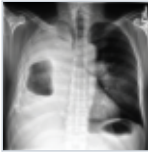

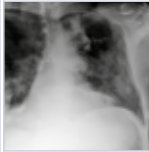

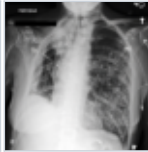

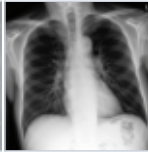

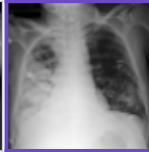

Case 3 Moderately severe bibasilar consolidation is improving on the right , less dramatically on the left .							
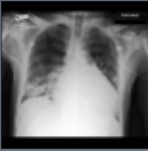

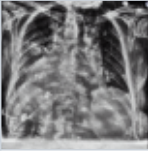

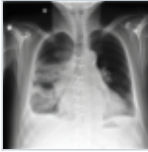

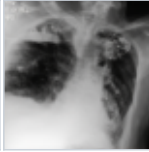

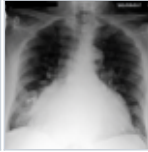

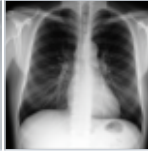

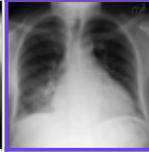

Case 4 Residual consolidation at the lung bases, particularly the right , raises concern for developing pneumonia, but this is difficult ...							
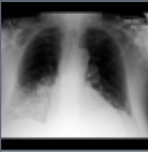

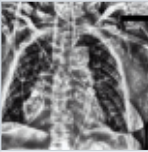

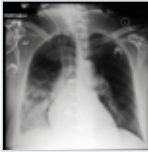

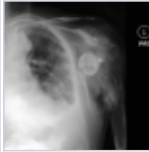

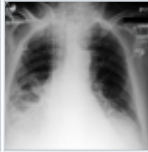

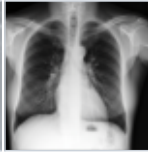

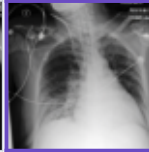

Case 5 Moderate pulmonary edema has worsened, and coalescent edema probably explains slight increase in consolidation in the ...							
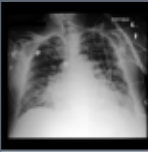

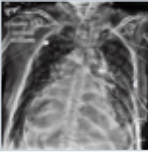

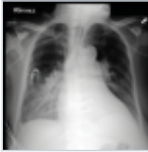

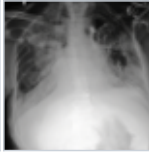

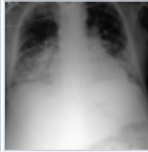

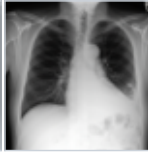

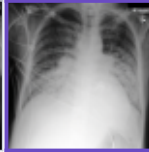

Case 6 Bibasal, left more than right consolidations are present.							
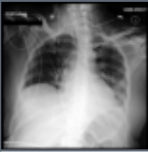

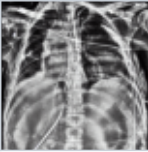

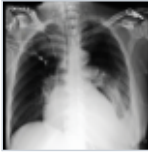

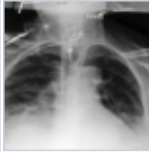

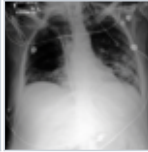

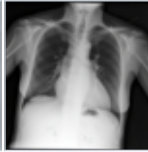

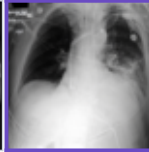

Case 7 Bilateral pleural effusions, bibasilar consolidations and pulmonary edema are observed.				