Source prompt	Real CXR	SD1.5	PixArt-Σ	SD3.5	Sana	FLUX.1-Dev	JustLLMGRPO
Case 1 Tiny right apical pneumothorax .							
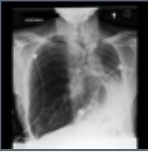

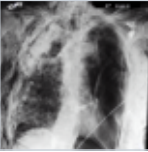

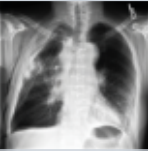

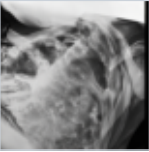

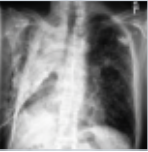

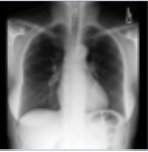

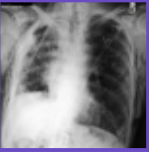

Case 2 A moderate right pneumothorax with apical and basilar components has slightly decreased in size.							
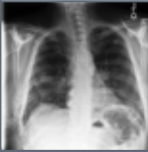

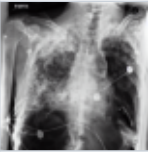

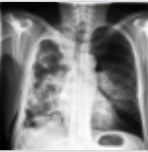

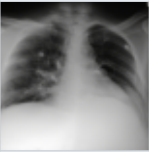

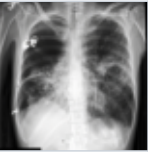

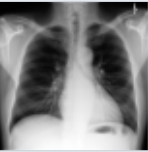

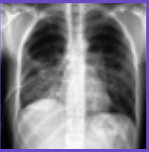

Case 3 There is a small basal pneumothorax , which is seen on the lateral film only, with no evidence of tension.							
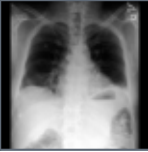

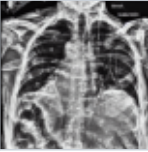

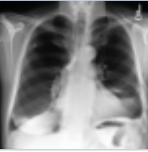

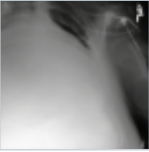

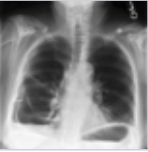

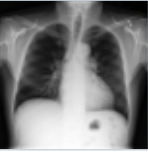

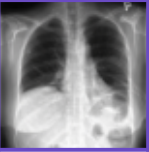

Case 4 A trace left apical pneumothorax persists.							
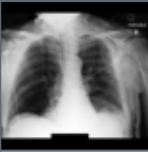

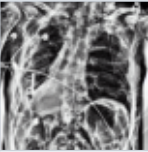

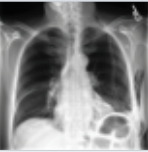

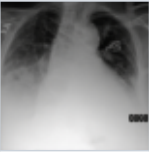

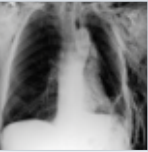

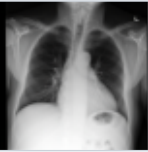

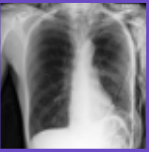

Case 5 There is little change in the degree of left apical pneumothorax and subcutaneous emphysema along the left lateral chest wall extending ...							
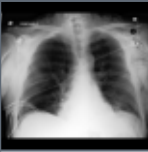

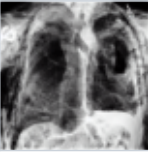

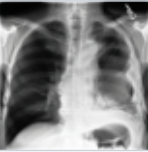

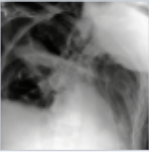

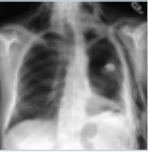

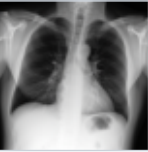

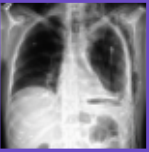

Case 6 There is a small right pneumothorax .							
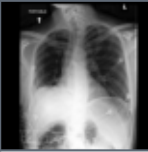

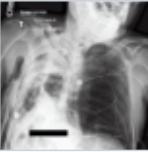

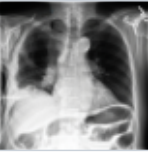

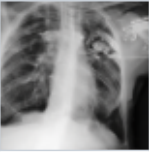

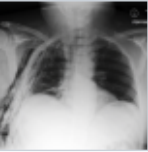

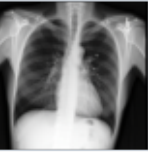

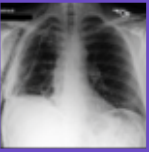

Case 7 Again noted is a small left apical pneumothorax .		