Enlarged Cardiomeastinum

Seven matched prompts

Source prompt	Real CXR	SD1.5	PixArt-Σ	SD3.5	Sana	FLUX.1-Dev	JustLLMGRPO
Case 1 Widening of right mediastinal contour is consistent with neoesophagus related to recent esophagectomy procedure.							
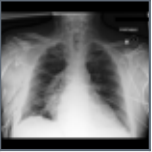

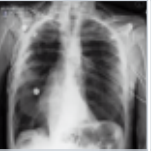

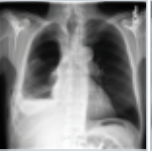

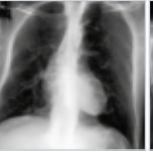

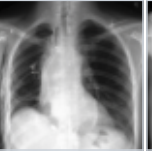

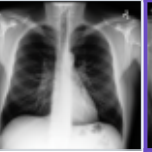

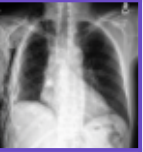

Case 2 The upper mediastinum is widened slightly due to tortuous vessels.							
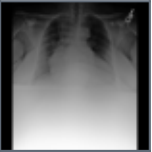

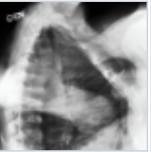

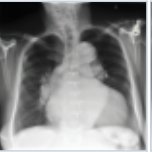

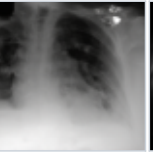

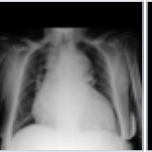

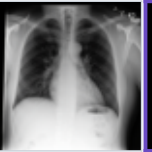

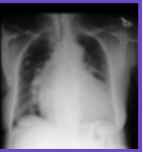

Case 3 Stable widening of cardiomeastinal contours accompanied by pulmonary vascular congestion and mild-to-moderate ...							
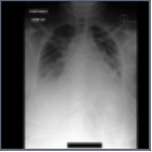

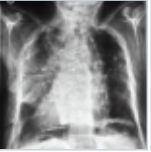

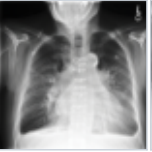

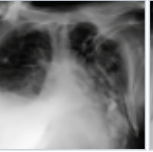

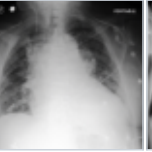

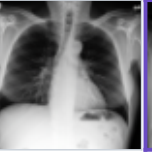

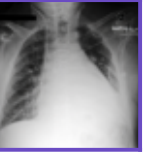

Case 4 Postoperative widening of the cardiomeastinal silhouette is stable.							
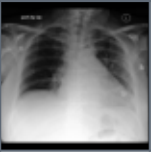

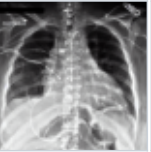

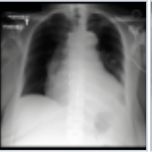

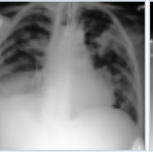

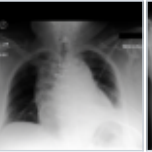

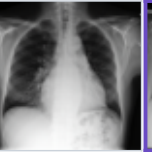

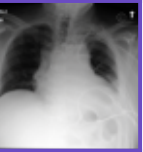

Case 5 Widening of the superior mediastinal contour corresponds to abnormal soft tissue density surrounding the proximal/mid esophagus.							
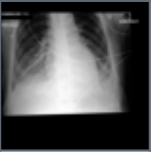

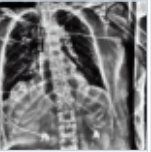

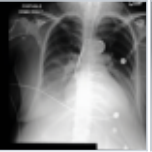

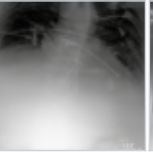

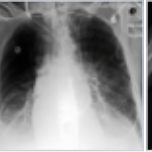

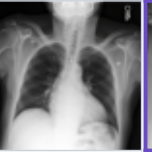

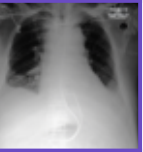

Case 6 The superior mediastinum is mildly prominent .							
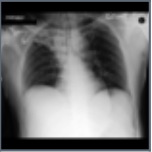

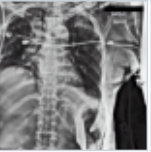

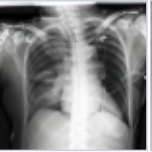

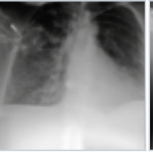

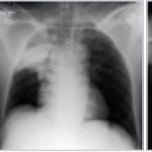

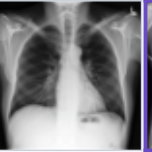

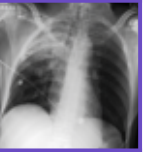

Case 7 Overall cardiac and mediastinal contours are stably enlarged .			