Source prompt	Real CXR	SD1.5	PixArt-Σ	SD3.5	Sana	FLUX.1-Dev	JustLLMGRPO
Case 1 There is no change in the size or appearance of the large right upper lobe mass .							
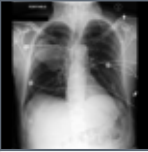

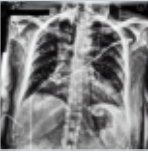

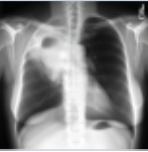

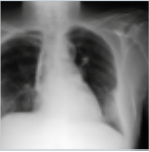

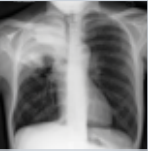

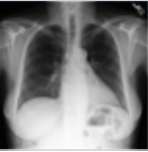

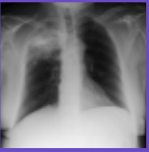

Case 2 There are widespread nodular opacities of varying size with associated bronchial wall thickening bilaterally.							
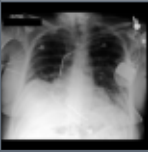

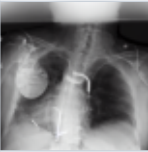

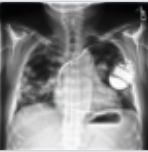

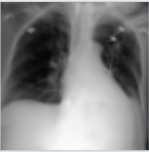

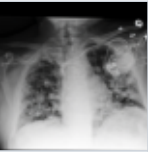

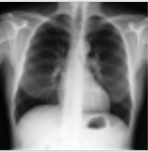

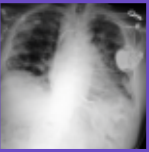

Case 3 Hazy opacity overlying the left upper lung is compatible with left upper lobe mass and upper lobe collapse.							
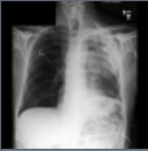

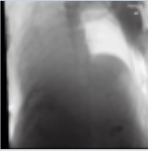

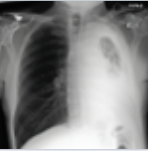

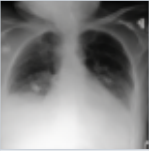

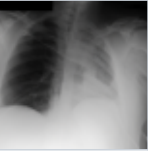

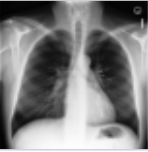

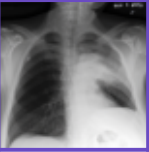

Case 4 There is an ill-defined left perihilar mass .							
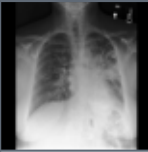

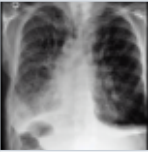

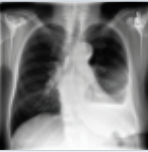

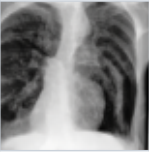

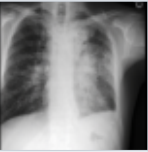

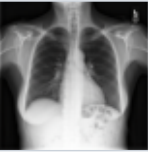

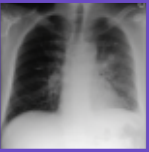

Case 5 Large right pleural effusion is inseparable from known anterior chest wall mass .							
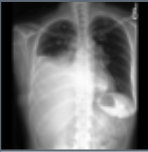

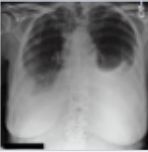

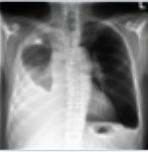

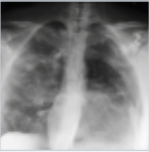

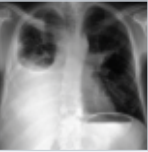

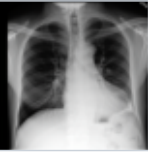

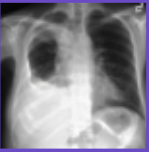

Case 6 The right upper lobe nodule is again seen.							
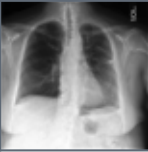

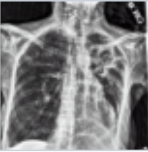

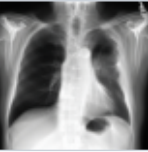

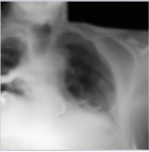

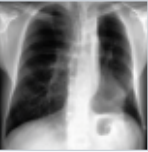

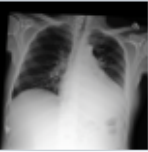

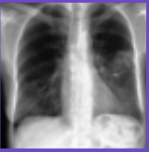

Case 7 Multifocal nodular opacities can be seen.			