Source prompt	Real CXR	SD1.5	PixArt-Σ	SD3.5	Sana	FLUX.1-Dev	JustLLMGRPO
Case 1 <i>Suspected nondisplaced fractures involving the left sixth and seventh ribs without displacement.</i>							
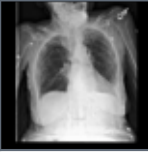

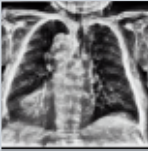

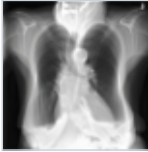

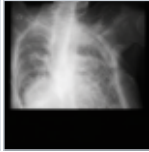

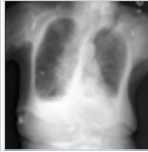

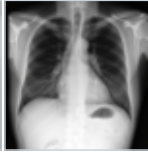

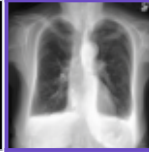

Case 2 <i>Evidence of old healed rib fractures on the left.</i>							
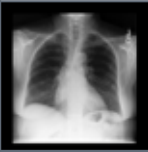

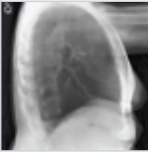

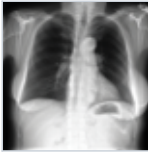

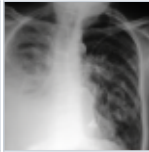

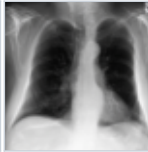

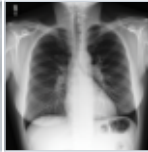

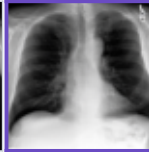

Case 3 <i>Previously seen left rib fractures are again noted, and the cardiac and mediastinal contours are normal.</i>							
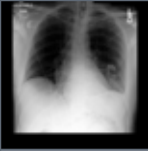

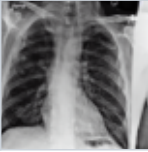

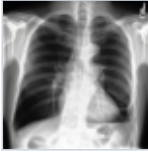

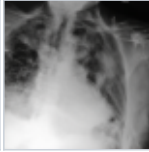

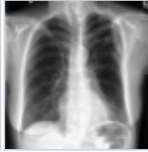

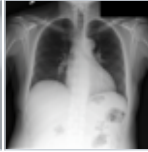

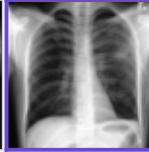

Case 4 <i>Skeletal structures are somewhat demineralized and on the right side, there is an apparent old rib fracture of the ninth rib posteriorly ...</i>							
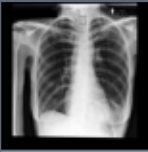

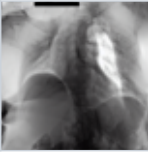

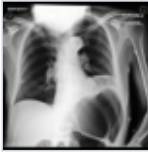

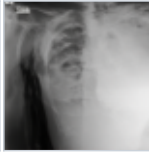

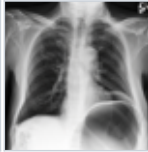

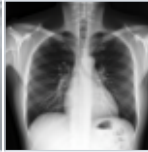

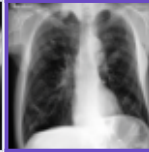

Case 5 <i>Left rib fractures, multiple, are noted.</i>							
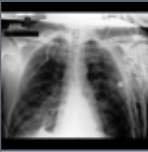

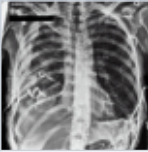

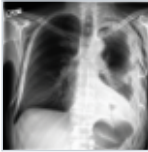

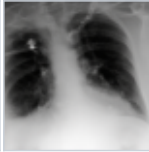

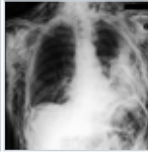

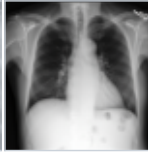

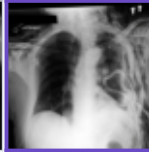

Case 6 <i>There is a fracture deformity of the left posterior eighth rib. No definite acute fractures are identified.</i>							
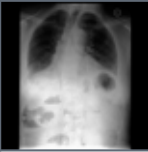

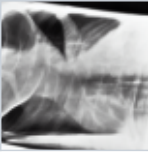

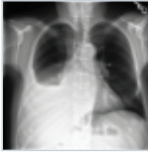

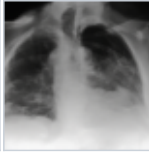

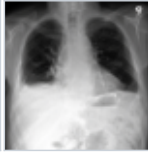

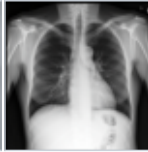

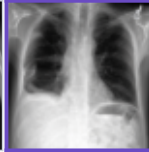

Case 7 <i>The right seventh and eighth posterior ribs appear fractured.</i>			