Source prompt	Real CXR	SD1.5	PixArt-Σ	SD3.5	Sana	FLUX.1-Dev	JustLLMGRPO
Case 1 Pleural effusion and pleural thickening are constant.							
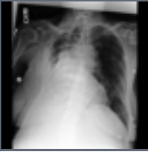

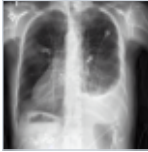

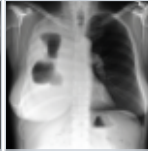

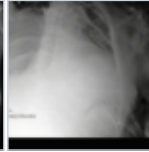

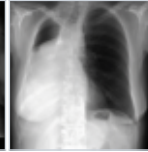

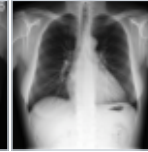

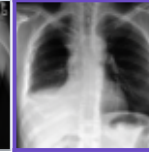

Case 2 Mild left pleural thickening is longstanding.							
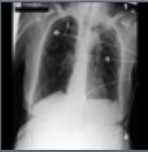

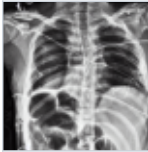

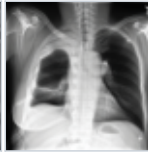

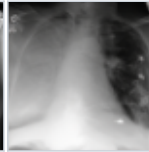

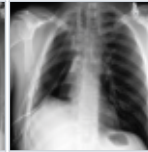

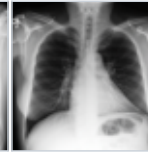

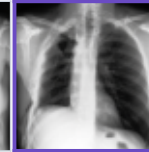

Case 3 Lateral pleural thickening with calcifications.							
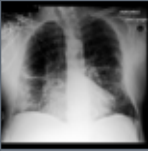

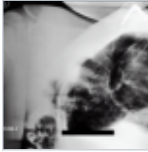

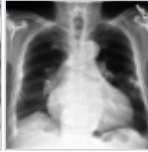

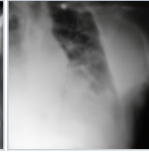

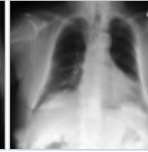

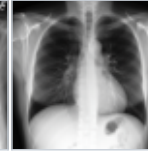

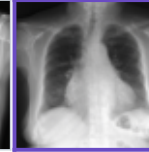

Case 4 The minimal amount of right pleural thickening and the right pleural effusion as well as the right lateral rib defect are unchanged.							
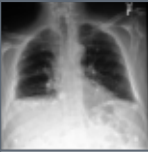

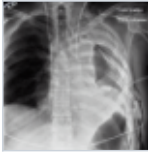

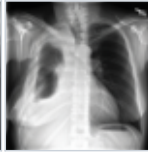

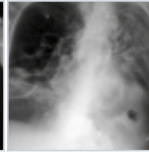

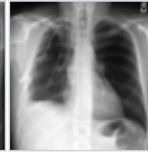

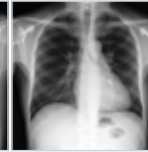

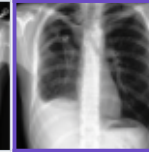

Case 5 The patient has pleural thickening, old rib fractures, and elevation of the left hemidiaphragm.							
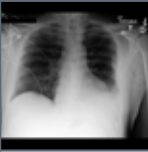

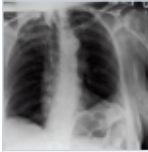

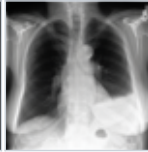

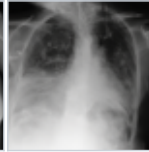

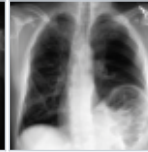

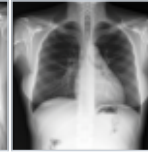

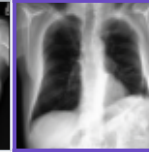

Case 6 Stable bilateral apical pleural thickening.							
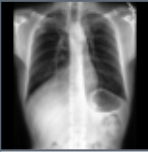

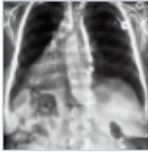

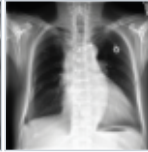

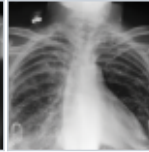

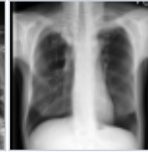

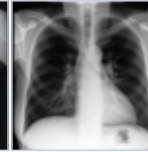

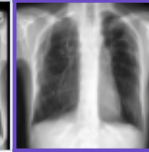

Case 7 Circumferential left pleural thickening and effusion is demonstrated in the left hemithorax, consistent with known pleural metastatic ...				