Transcranial: focal intensity — orthogonal slices (top) and 3D iso-surfaces in LPS (bottom; crimson -3 dB, orange -6 dB, yellow -9 dB) - None -> ACC_left



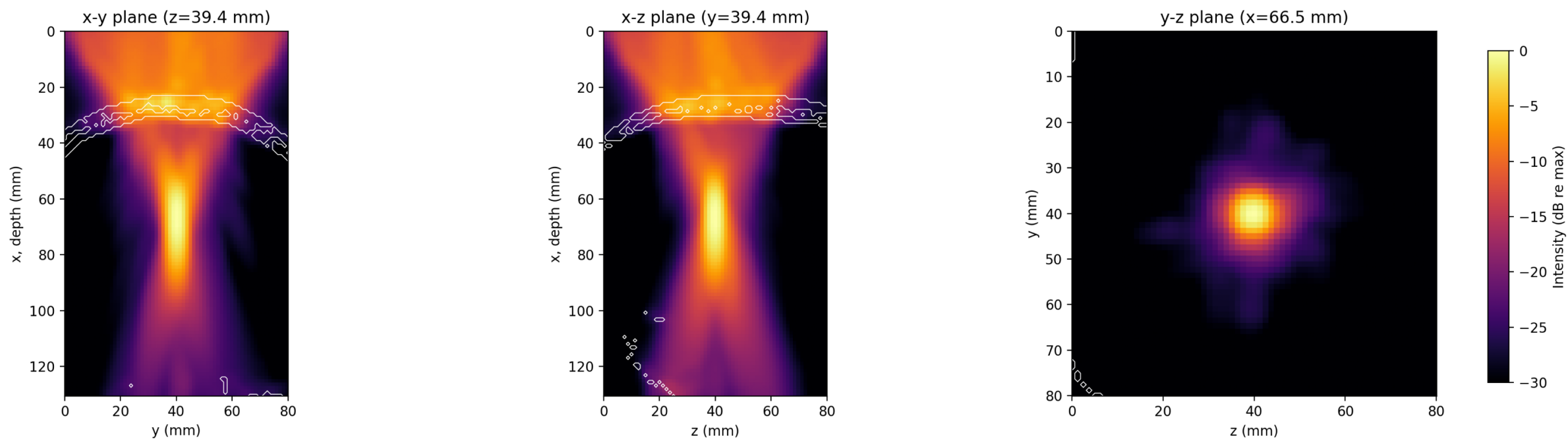

Lateral (from patient left)



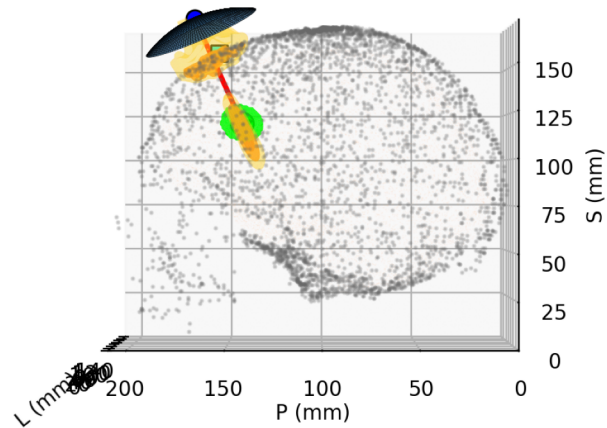

Anterior (from face)



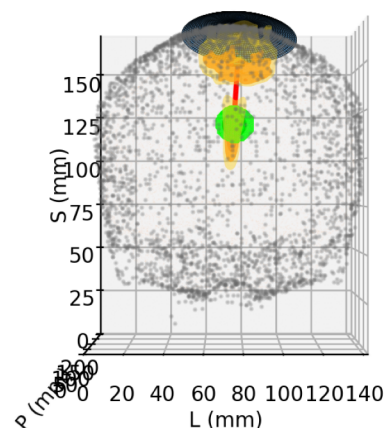

Superior (from above)



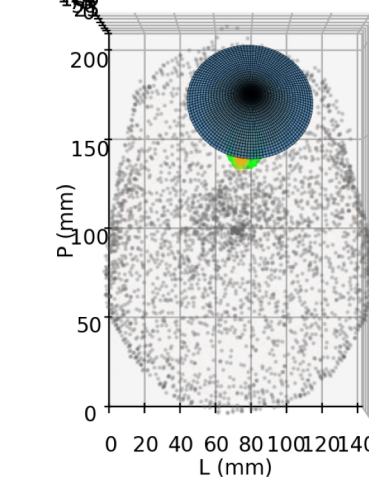

Transcranial: thermal-rise field with skull overlay



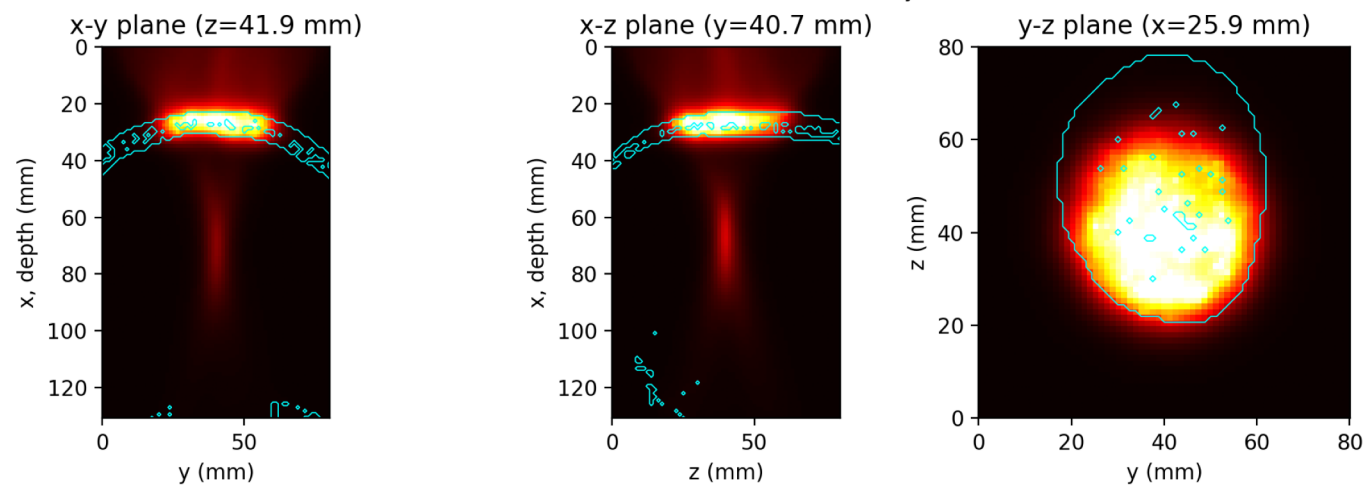

Transcranial: per-voxel ΔT history through the theta-burst session

