

Dermoscopic Images

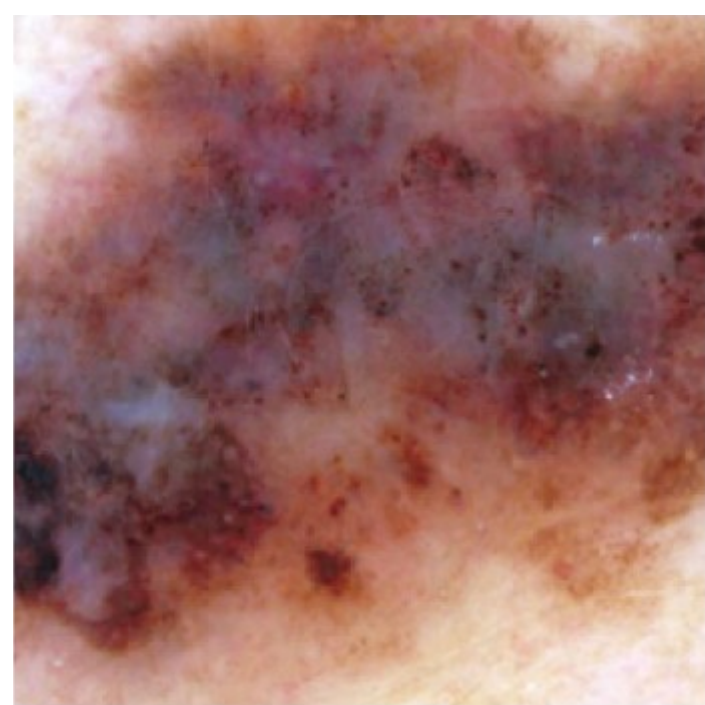

Image 1



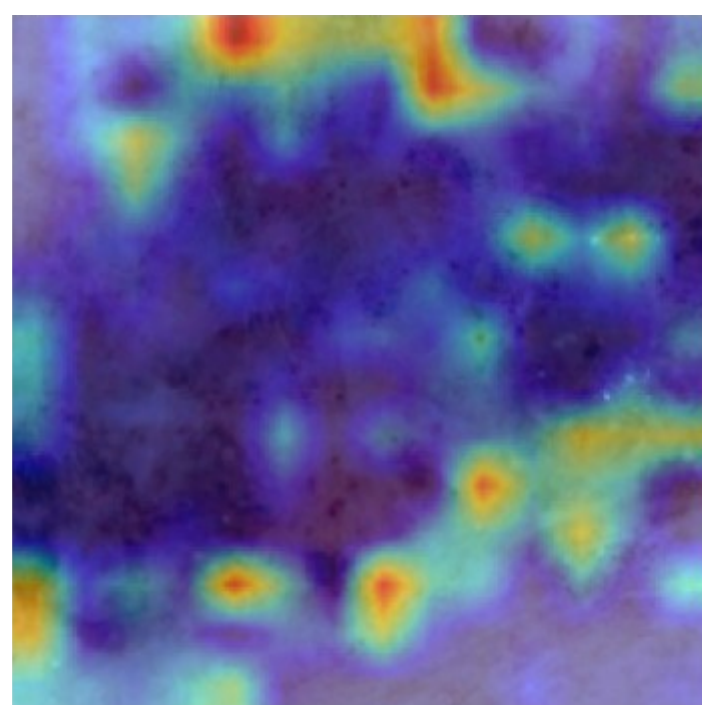

Atypical
(0.97)



Irregular
(0.94)



Irregular
(0.99)



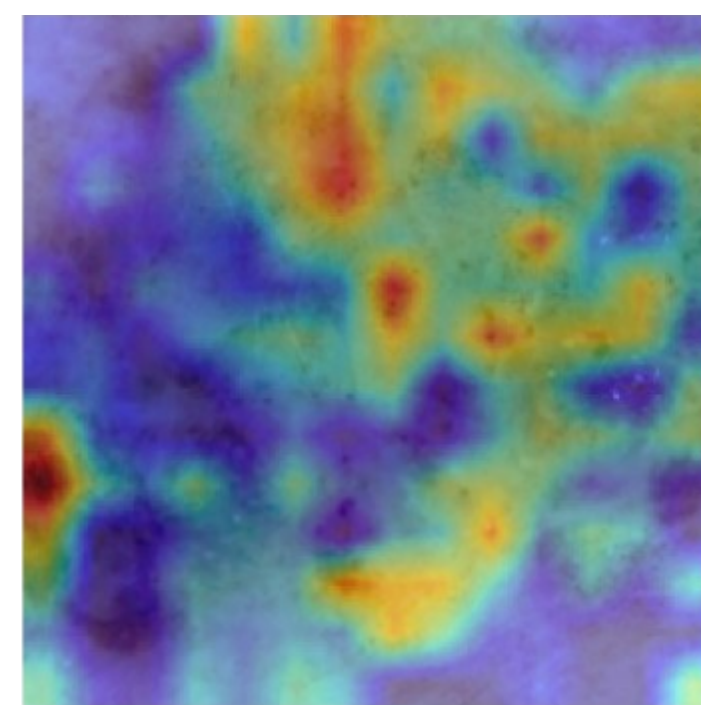

Present
(0.98)

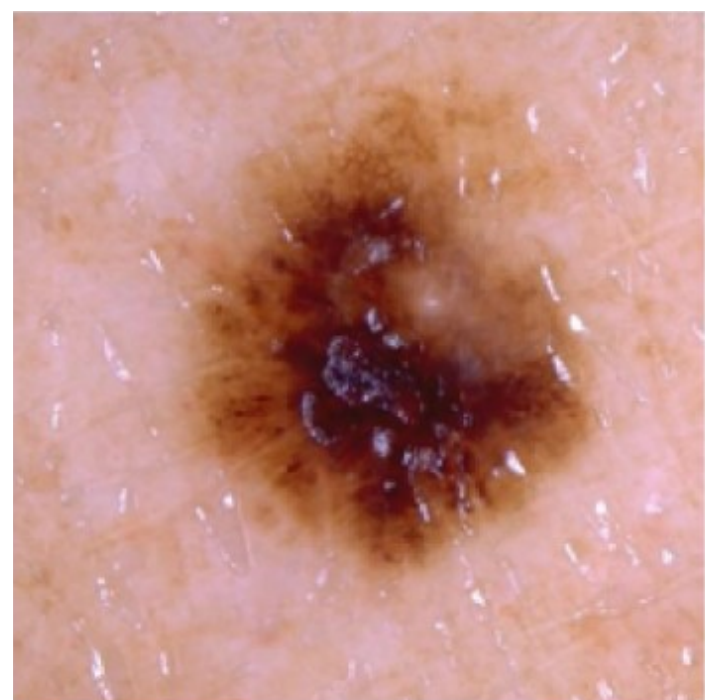

Image 2



Typical
(0.93)



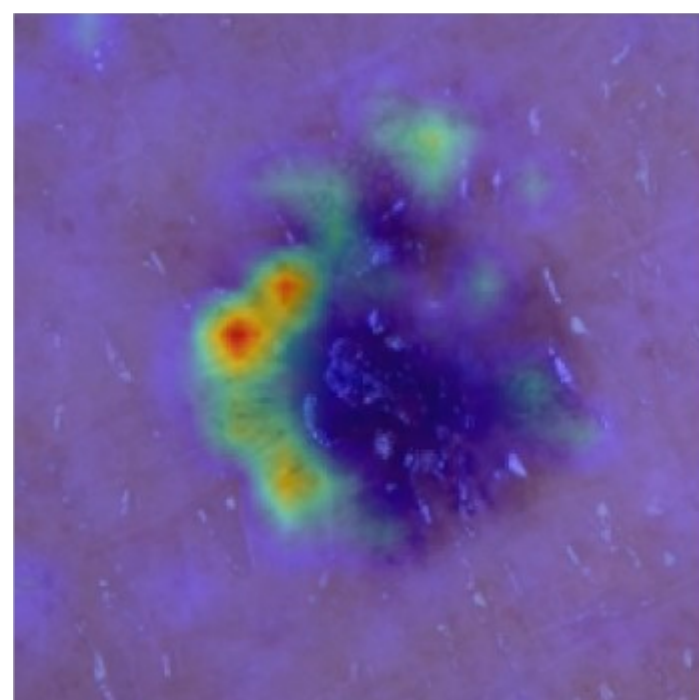

Irregular
(0.99)



Irregular
(0.99)

Present
(0.59)

Clinical Images



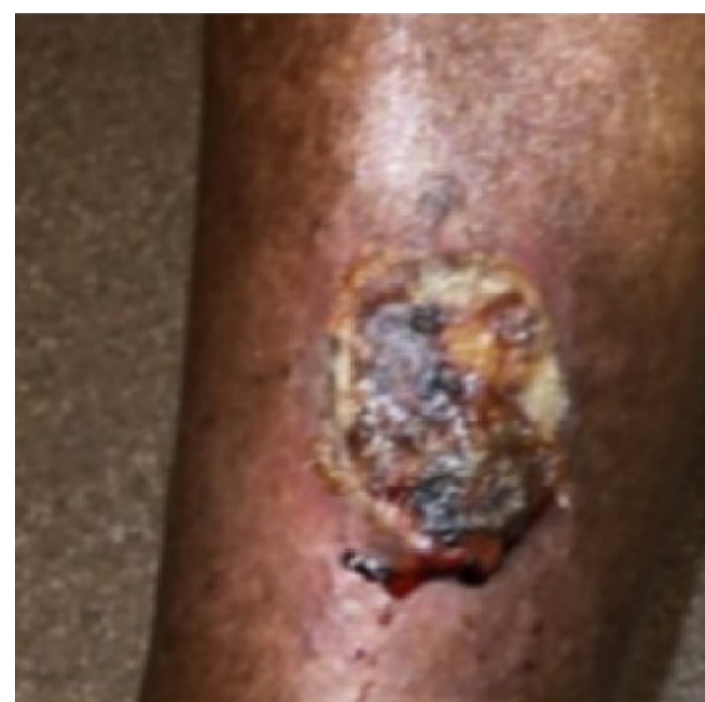

Image 3



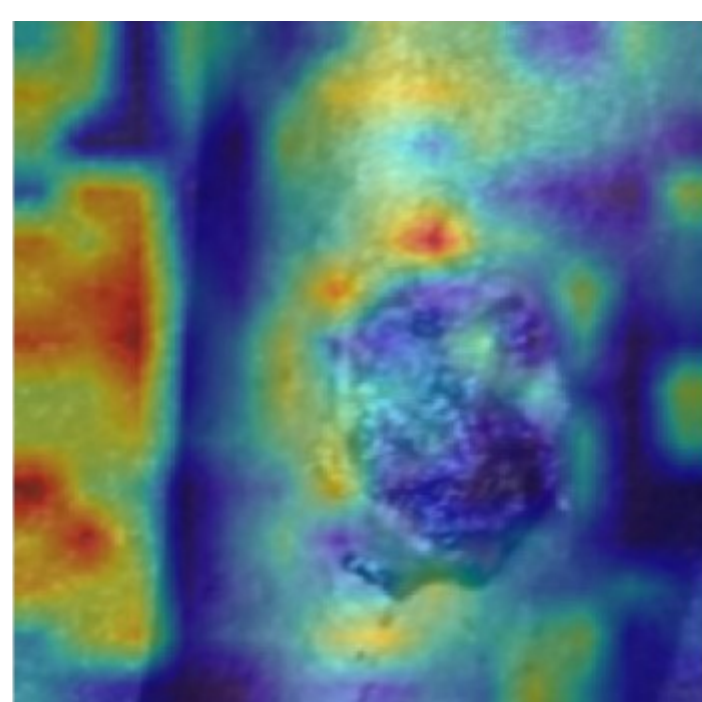

Present
(0.83)



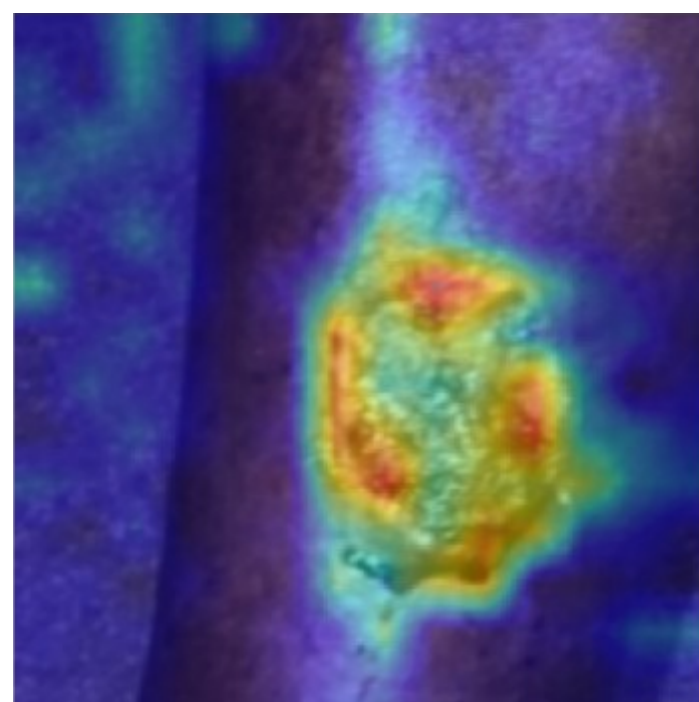

Present
(0.98)



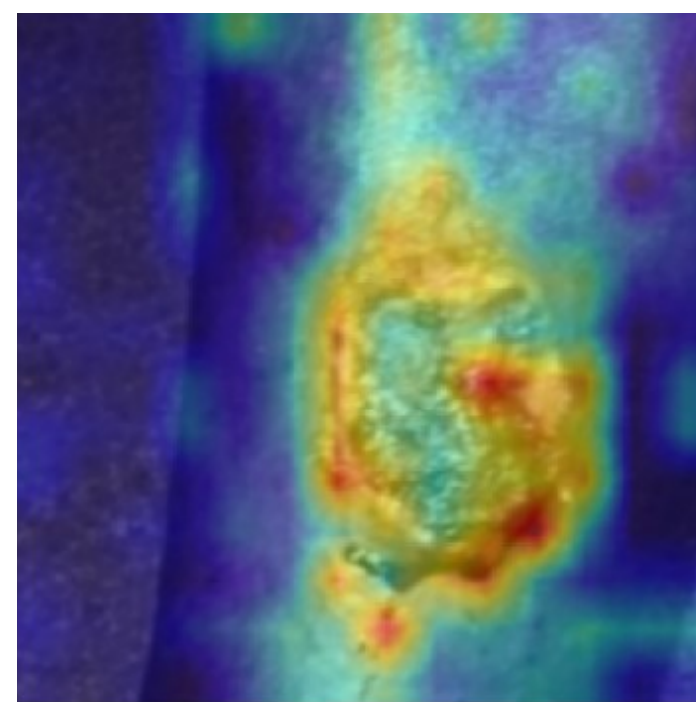

Present
(0.76)



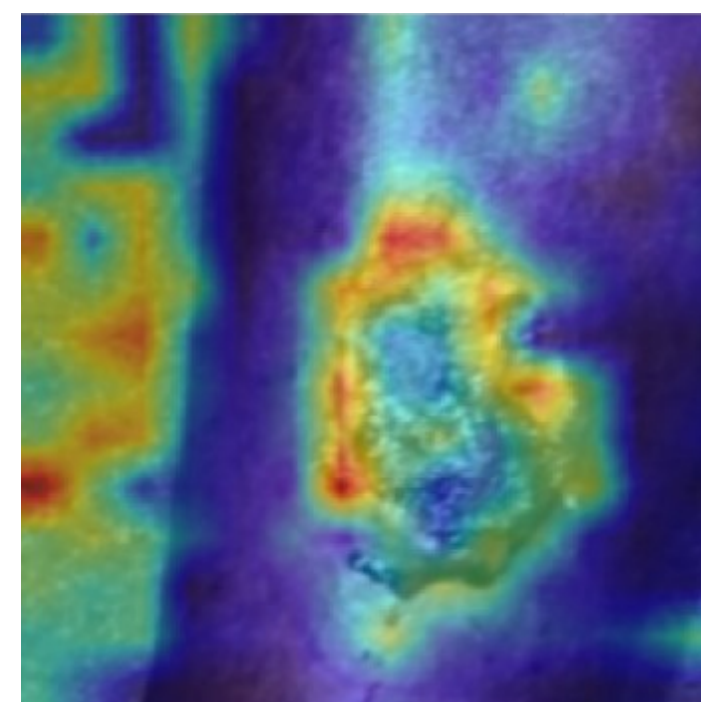

Present
(0.99)

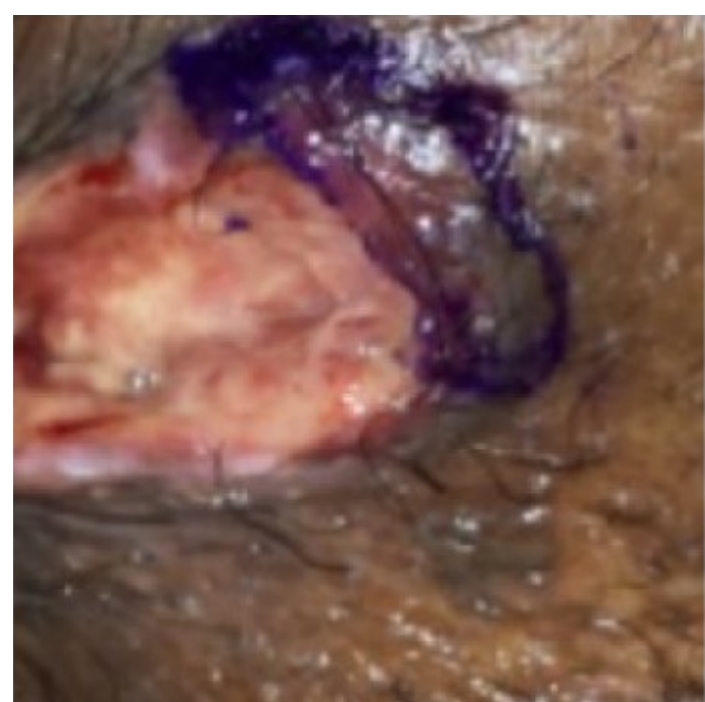

Image 4



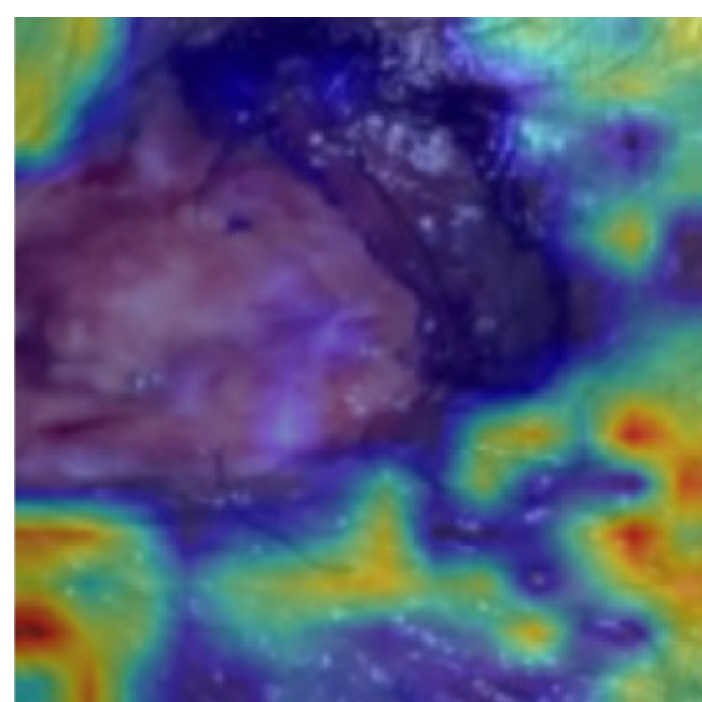

Present
(0.85)



Present
(0.76)



Present
(0.58)



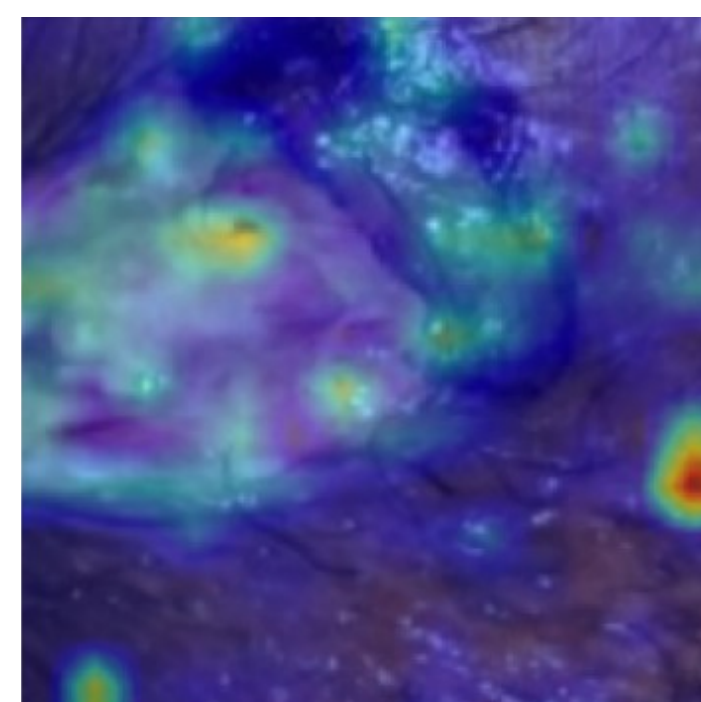

Present
(0.98)