(a) RadSight vs. Qwen3-VL-Finetune



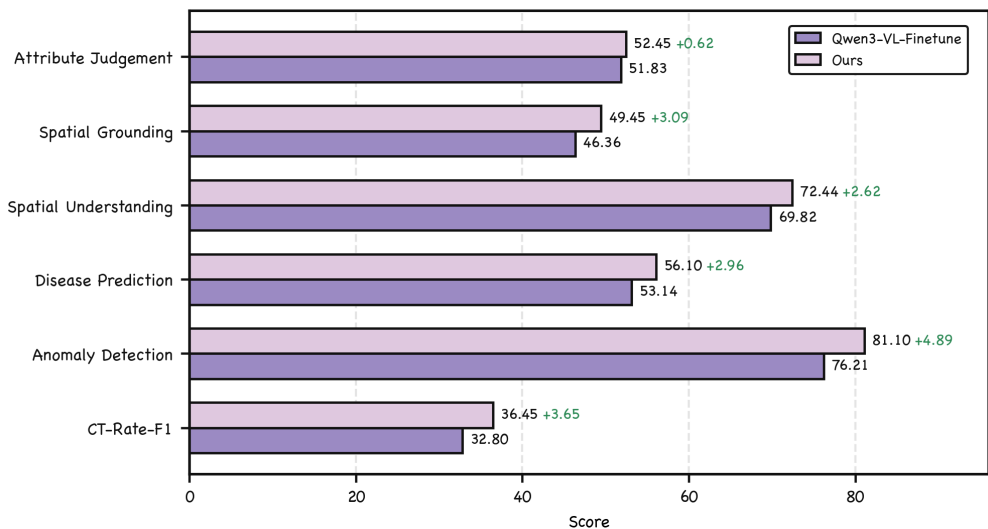

(b) Perception Improves Generalization



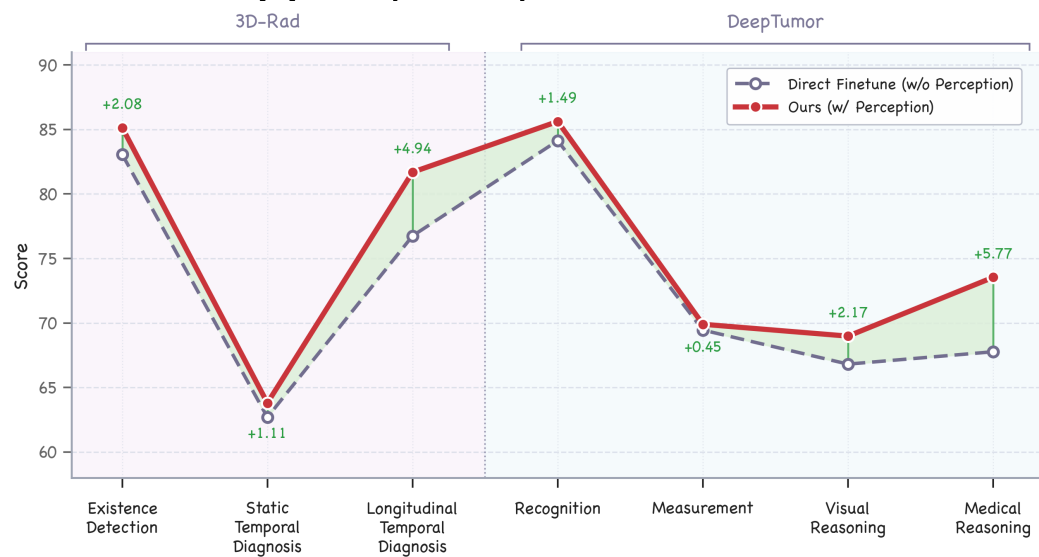

(c) Case Study on Perception-Induced Failures



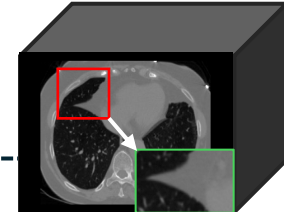

Q: Please generate a medical report based on this image.

Ground Truth: Trachea and both main bronchi are open... There are pleuroparenchymal sequelae changes in both lung apex. Atelectasis were observed in the middle lobe of the right lung and the lingular segment of the left lung upper lobe. Minimal emphysematous changes were observed in both lungs. There are several millimetric nonspecific nodules in both lungs. There is no mass or infiltrative lesion in both lungs... There are atheromatous plaques in the aorta and coronary arteries... There is a sliding type hiatal hernia at the lower end of the esophagus... No pathological increase in wall thickness was detected...

w/o perception: Trachea, both main bronchi are open. Mediastinal main vascular structures, heart contour,....,Thoracic esophagus calibration was normal and no significant tumoral wall thickening was detected. No enlarged lymph nodes in prevascular, pre-paratracheal, subcarinal or bilateral hilar-axillary pathological dimensions were detected...Pleural effusion-thickening was not detected. Upper abdominal organs included in the sections are normal. No space-occupying lesion was detected in the liver that entered the cross-sectional area. Bilateral adrenal glands were normal and no space-occupying lesion was detected...

w/ perception: Trachea and both main bronchi are open... There are minimal emphysematous changes in both lungs. Linear atelectasis was observed in the right lung middle lobe and left lung upper lobe lingular segment. There are millimetric nonspecific nodules in both lungs. No mass or infiltrative lesion was detected in both lungs... There are atheromatous plaques in the aorta and coronary arteries. No pathologically enlarged lymph nodes were detected in the mediastinum and hilar regions. No pathological wall thickness increase was observed in the esophagus within the sections. There is a sliding type hiatal hernia at the lower end of the esophagus. No upper abdominal free fluid-collection was detected in the sections.