

Spatial Concept



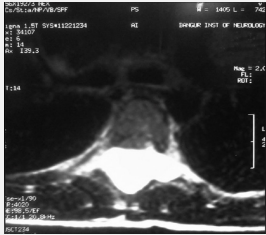

POS Magnetic resonance T2 weighted image showing **Foraminal** extensions of the cysts

NEG Magnetic resonance T2 weighted image showing **Linear** extensions of the cysts

Pathologic Func.



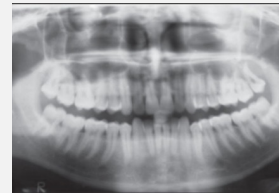

POS Panoramic Radiography showing the area of **Osteolysis** distal to 28

NEG Panoramic Radiography showing the area of **Atelectasis** distal to 28

Medical Device



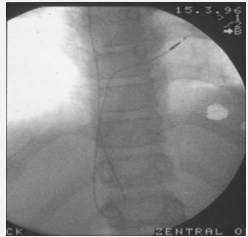

POS Posteroanterior radiography ... Loop of the **Artificial cardiac pacemaker** ...

NEG Posteroanterior radiography ... Loop of the **Endoscopes** ...

Injury & Poison



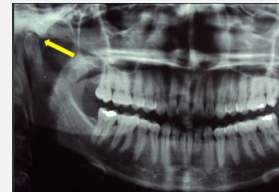

POS Panoramic Radiography showing **Pinched** space of the right TMJ

NEG Panoramic Radiography showing **Injury due to exposure to external cause** ...

Body Location



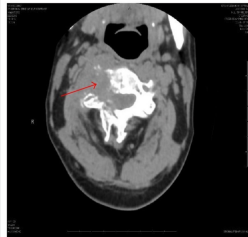

POS CT spine showing a mass at level of **C3 level** with marked osseous destruction

NEG CT spine showing a mass at level of **T12 level** with marked osseous destruction

Therapeutic Proc.



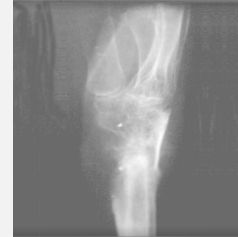

POS Lateral-view radiograph of a wrist that underwent **Arthrodesis** ...

NEG Lateral-view radiograph of a wrist that underwent **doxorubicin** ...

POS: Positive Caption **NEG:** Negative Caption