A. Patient age distribution

Cohort Size (N)=216



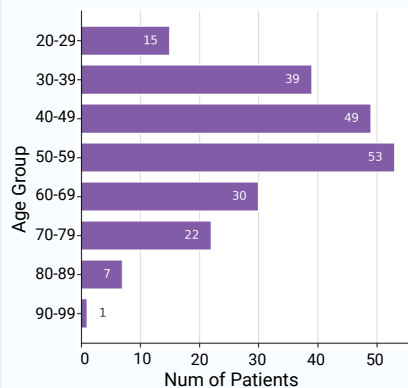

Descriptive statistics of the released dataset or characterization (not for epidemiological inference)

B. Diagnostic categories (at WSI-report pair level)



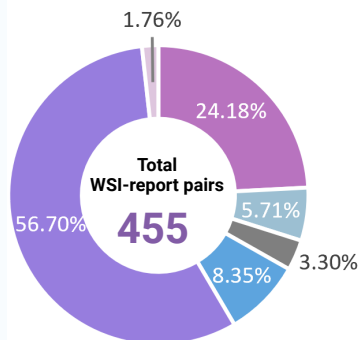

Diagnostic category	Num.	Percentage (%)
Normal or no significant abnormality	258	56.70%
Malignant tumor	38	8.35%
Benign tumor	110	24.18%
Inflammatory or reactive	26	5.71%
Insufficient or uncertain	15	3.30%
Precancerous lesion	8	1.76%

Reports stating "no evidence of malignancy" were not automatically categorized as normal, as they may still describe other benign pathological findings



Categorization was based on diagnostic findings described in the corresponding pathology report.

C. Slide-level overview



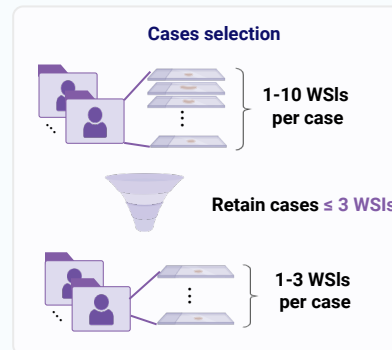

Comparison of cases w/ 1-3 WSIs vs. > 4 WSIs



No significant differences in age or diagnostic category distribution between the two groups

Cases by number of WSIs

Num. WSIs of per case	Cases (n)
1 WSI	46
2 WSIs	101
3 WSIs	69

Clinical rationale for varying WSIs per case



The num. of slides varies with specimen type, sampling strategy, tissue availability, and diagnostic requirements in clinical practice

D. Slide (WSI) characteristics

Stain



All WSIs are Hematoxylin & Eosin(H&E) stained

Scanning parameters (all WSIs)



Scanner
Leica Aperio GT450Dx



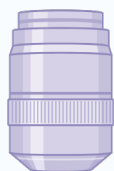

Magnification
40x



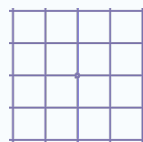

Resolution
0,26 µm/pixel



No immunohistochemistry slides, special stains, or frozen sections are included.

E. Data records (example from the released dataset)

Whole-slide image (40x overview)



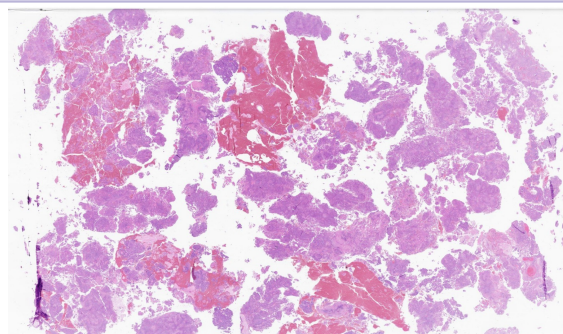

Pathology report (English)

“

Microscopic description: Histologically, numerous fragments of a glandular proliferation with extensive glandular fusions and cribriform structures are observed. Solid epithelial aggregates with a squamous character are seen due to a wide eosinophilic polygonal cytoplasm. The glandular epithelium is prismatic with some elongated, often rounded enlarged cell nuclei with loose chromatin and nucleoli. Additionally, increased apoptosis and mitoses shifted towards the lumen are observed. Eosinophilic secretions are present in the lumina. The significantly reduced cellular stroma is lymphoplasmacytic infiltrated.

Diagnostic findings: Corpus, Infiltrates of a well-differentiated endometrioid endometrial carcinoma (G1)

Label: malignant_tumor

”

WSI filename structure (example)

