

A.



Male, 70 years old. Submitted for examination: (Right atrial mass) Two pieces of grayish-white to grayish-red tissue, totaling approximately 6.5*4.0*2.0cm. Some areas are cystic, while others are solid. The solid portion measures approximately 2.0*2.0*1.5cm. Eight boxes were collected. The submitted tissue showed round, polygonal, or stellate cells surrounded by a myxoid matrix. Cells varied in size and were distributed singly, linearly, or in small foci. Nuclei were short, spindle-shaped, or round, without atypia or mitosis. Local calcifications were visible. Immunohistochemistry (08#): CR (+), CK (small amount +), S-100 (-), Actin (SMA) (+), Desmin (partially +), Syn (weakly +), EMA (+), Ki-67 (+, approximately 2%). What is the most likely pathological diagnosis? Options: A. Angiosarcoma **B. Cardiac myxoma** C. Cardiac thrombosis D. Metastatic choriocarcinoma E. Rhabdomyosarcoma



Qwen3: E. Rhabdomyosarcoma. Reason: ...cardiac myxoma (B) usually presents as stellate / spindle cells in a myxoid matrix, but its immunohistochemistry is usually S-100 (+), EMA (+), Desmin (-) or weakly +, while CR is generally negative or focally positive, and S-100 positivity is an important characteristic. In this case, **S-100 is negative, which is not typical of cardiac myxoma.** Rhabdomyosarcoma (E) is a rare benign cardiac tumor, most commonly seen in children, but it can also occur in adults, especially in the right atrium. Its histological features include spindle-shaped or stellate cells with a myxoid matrix, cells distributed in cords or small foci, and calcification may be present. Immunohistochemically, it shows positive for Desmin, SMA, and CR, and may be positive for EMA, negative for S-100, and low Ki-67, highly consistent with this case. Therefore, the most likely diagnosis is ****E. Rhabdomyosarcoma****.

PathPocket: Answer: **B.** I. Histological features: 1. The lesion is composed of ****round, polygonal, or stellate cells****, ****surrounded by a myxoid matrix****, which is a typical histological feature of cardiac myxoma. ... II. Immunohistochemical Results Analysis ... ****E. Rhabdomyosarcoma****: Rhabdomyosarcoma is more common in children and rare in adults. **Histologically, it is predominantly composed of **rhabdomyosarcoma-like cells**, with skeletal muscle fiber bundles, prominent nucleoli, and numerous mitotic figures.** Immunohistochemistry should show ****positive MyoD1, Myogenin, Desmin, and SMA****, which is inconsistent with the characteristics of rhabdomyosarcoma. - And there is no rhabdomyomorph structure, so it is excluded. ...
References: [1] Atlas of Jaw Tumor Cases and Essentials of Clinical Pathology; [2] Cytopathology; [3] Diagnostic Atlas of Soft Tissue Tumor Pathology; [4] Clinical Pathologic Diagnosis and Differential Diagnosis - Soft Tissue Diseases

B.



A 50-year-old female presented with a mass in the lower pole of her right kidney during a physical examination. PET-CT showed an exophytic soft tissue nodule within the right renal cortex, with mildly increased metabolism, measuring 1.8*1.4*1.5cm. The most likely diagnosis is: A. Papillary renal cell carcinoma, B. Clear cell renal cell carcinoma, **C. Clear cell papillary renal cell tumor**, D. TFE3 rearrangement renal cell carcinoma, E. Papillary adenoma



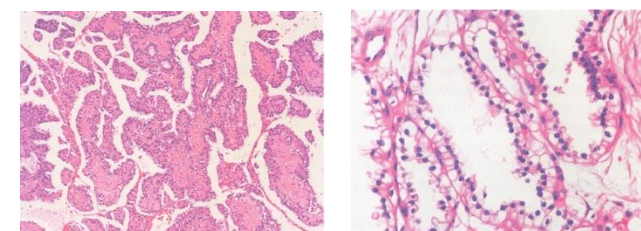

Qwen3VL: E Reason: The microscopic image shows a tumor with glandular structure, cells arranged in tubular or acinar shapes, round or oval nuclei, and abundant cytoplasm, **consistent with the morphological characteristics of benign adenomas.** PET-CT shows a slightly increased metabolism, and the tumor size is 1.8*1.4*1.5cm, consistent with the imaging features of benign tumors. Papillary renal cell carcinoma (A) and clear cell papillary renal cell tumor (C) usually have more pronounced papillary structures and malignant features; clear cell renal cell carcinoma (B) often presents as a "trabecular" or "nested" structure with indistinct cell boundaries; TFE3 rearranged renal cell carcinoma (D) is more common in young patients, often accompanied by specific gene rearrangements, and may morphologically present as eosinophilic cytoplasm or intranuclear inclusions. Papillary adenoma (E) is a benign tumor, often morphologically glandular or papillary, consistent with the illustration, and its clinical presentation is also consistent with a small mass found during a physical examination. Therefore, the most likely diagnosis is **papillary adenoma.**



PathPocket: C Reason: The image shows a tumor with a distinct papillary structure and exophytic growth. Among renal tumors, papillary adenoma (E) is usually benign, while papillary renal cell carcinoma (A) and clear cell papillary renal cell carcinoma (C) are both malignant. **Clear cell papillary renal cell carcinoma (C) is a specific subtype of renal cell carcinoma, characterized by a papillary structure, transparent or lightly stained cells, and relatively regular nuclear morphology, consistent with the question's description of "exophytic soft tissue nodule" and "mildly increased metabolism."** Although papillary renal cell carcinoma (A) is also papillary, its nuclei often show atypia and are frequently accompanied by more significant metabolic increases. TFE3 rearranged renal cell carcinoma (D) typically presents with abundant cells, large nuclei, and prominent nucleoli, which does not match the image. Papillary adenomas (E), although possessing papillary structures, are usually benign and are more commonly found in the renal pelvis or ureter than in the renal cortex. Considering all factors, **clear cell papillary renal cell carcinoma (C)** is the most suitable candidate.
References: [1] 2023 CSCO Guidelines for the Diagnosis and Treatment of Renal Cancer; [2] Chinese Guidelines for Integrated Diagnosis and Treatment of Cancer (CACA) – Renal Cancer; [3] Heptinstall's Renal Pathology (7th Edition); [4] High-Yield Urological Pathology; [5] Urological Pathology (3rd Edition).