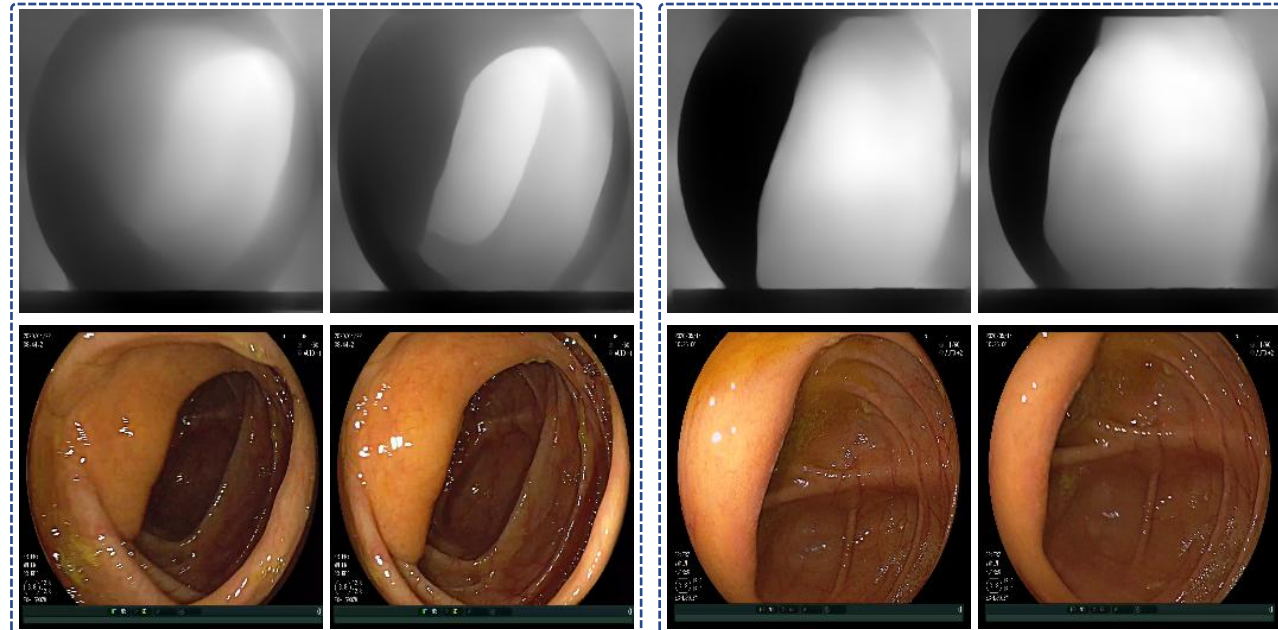
(a) Anatomy: Cecum



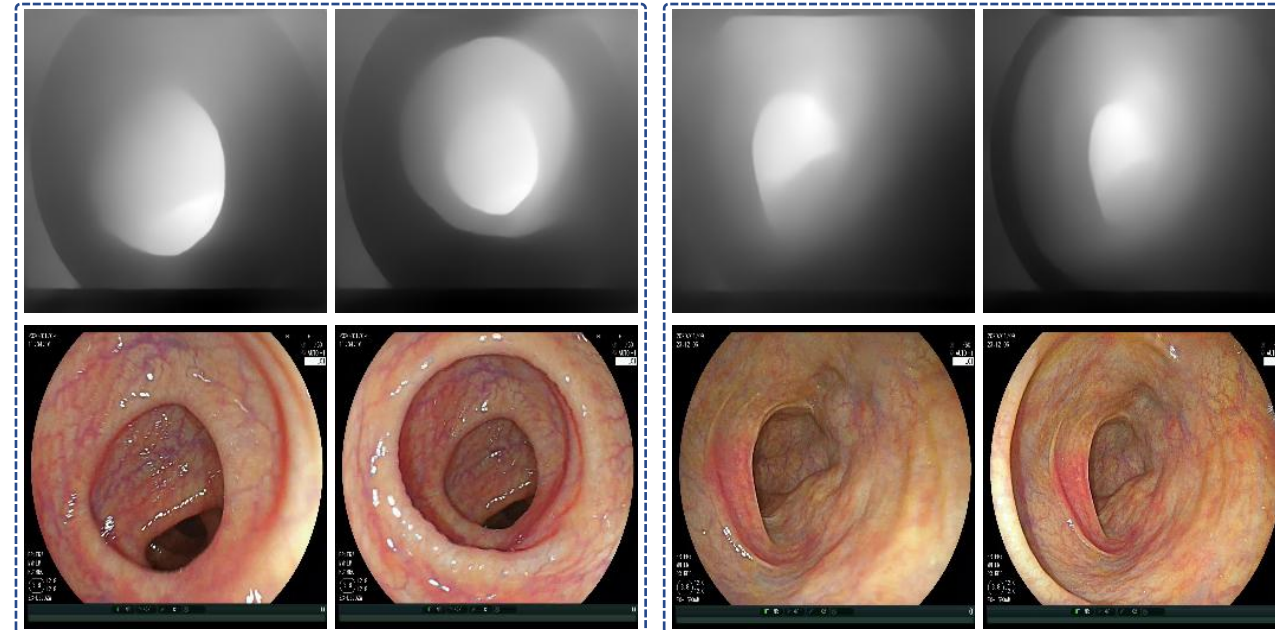

(b) Anatomy: Descending Sigmoid Colon



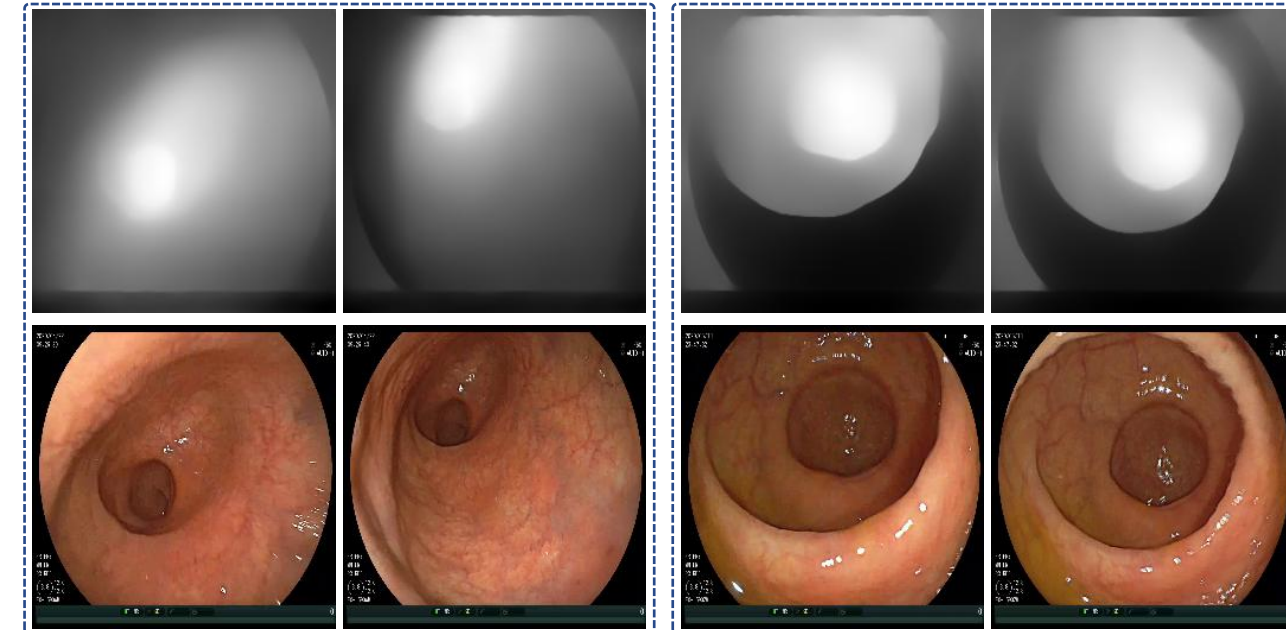

(c) Anatomy: Rectum



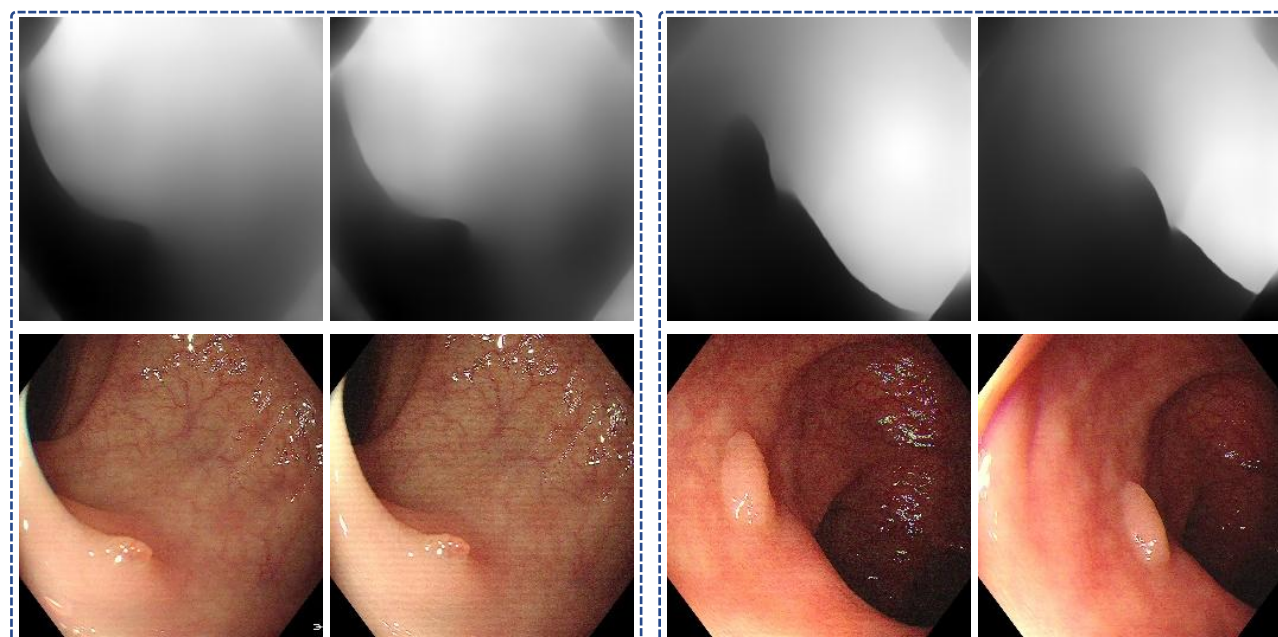

(d) Lesion: Hyperplastic Polyp



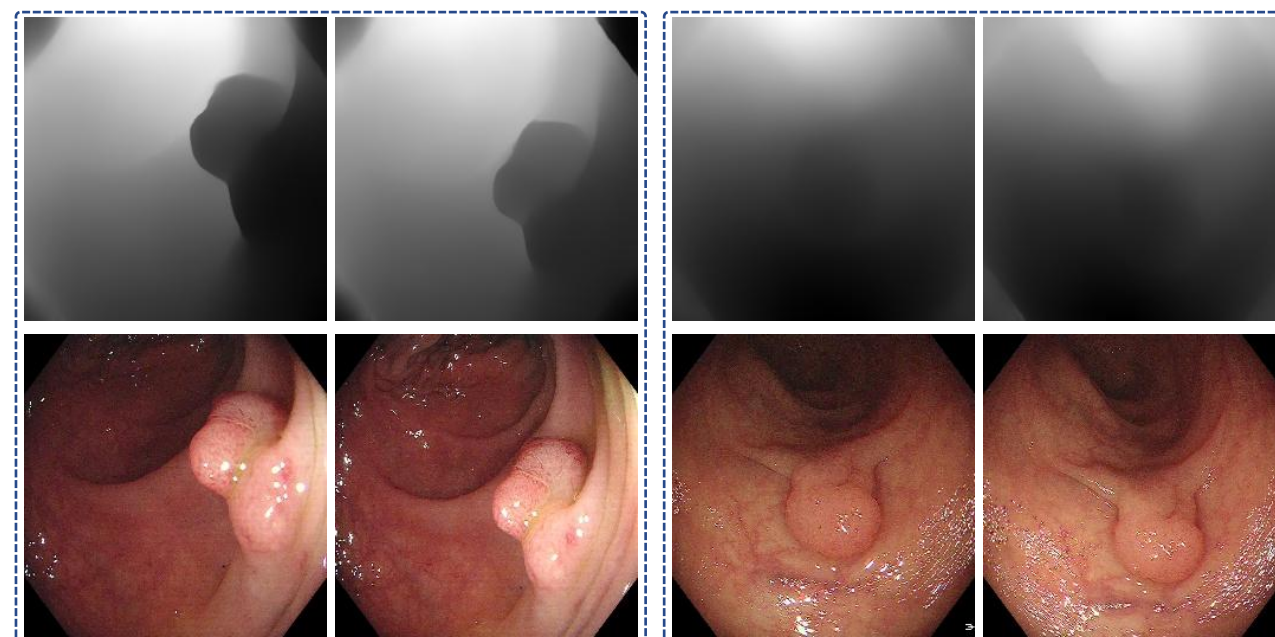

(e) Lesion: Adenomatous Polyp



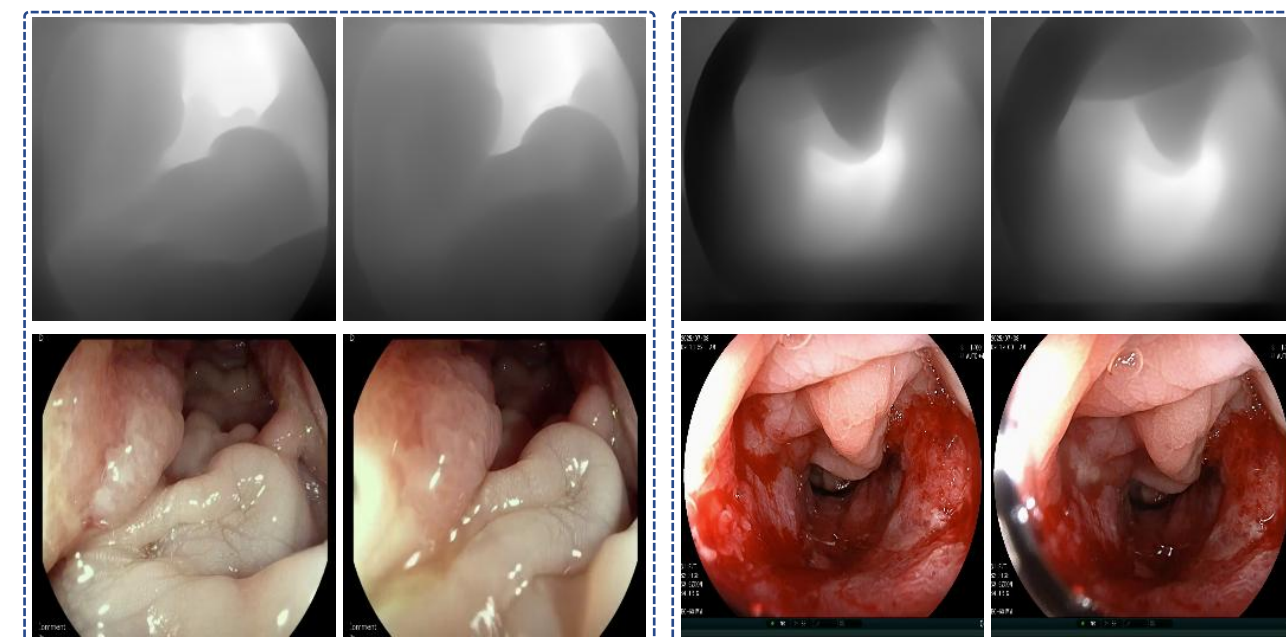

(f) Lesion: Tumor