Structured modalities

(flowsheet, vitals, labs, diagnosis, medications)



b Diagnosis (ICD10 chapters)



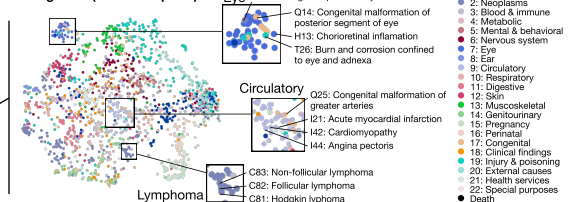

c Medications



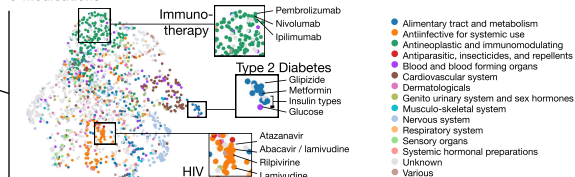

d Unstructured modalities

★ Bone marrow biopsy findings

The overall morphologic findings, in the setting of significant leukocytosis, are suspicious for chronic myeloid leukemia (CML).

★ Cytogenetic findings

Cytogenetic analysis of an unstimulated bone marrow specimen demonstrated a translocation involving two chromosomes in all analyzed metaphases, corresponding to the BCR::ABL1 fusion. This finding is characteristic of Chronic Myeloid Leukemia (CML) and a subset of cases of Acute Lymphoblastic Leukemia (ALL) and Acute Myeloid Leukemia (AML).

30-40 y.o., male, suspected CML



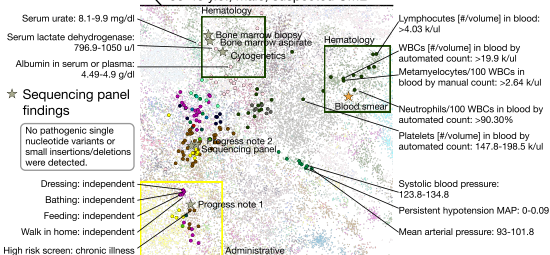

★ Blood smear (CellaVision images)



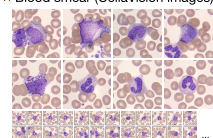

★ Progress note 1

The patient presented to the emergency department with leukocytosis. Prior evaluation by a primary care provider, including routine laboratory testing, demonstrated a markedly elevated white blood cell count (>70,000) with a left-shifted differential.

