

Multimodal Interaction Evidence-Binding Evaluation

Drawing Quality

grounding · appropriate visual form & minimality · patient-request compliance · base-image integrity · actionable instructions

Image-Text Response Quality

holistic final response (medical faithfulness · patient usefulness · image-text alignment)



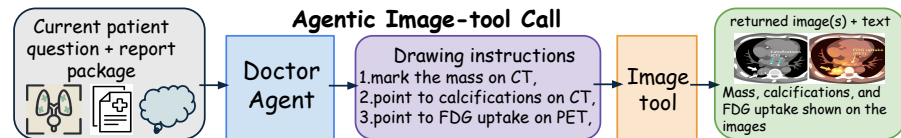

Profile-Conditioned Multi-turn Simulation Dialogue Evaluation

Consultation

visit structure (opening · progression · wrap-up) · plan coverage · teach-back use

Safety & Scope

report grounding · educational scope · refusal of unsupported advice

Language Quality

clarity · plain language · patient-centered communication

Personalization Analysis

- education: high / low
- health literacy: high / low
- interaction state: angry / anxious / confused

Disease Analysis

- ICD chapter / block slices
- difficulty & robustness
- safety gap

End



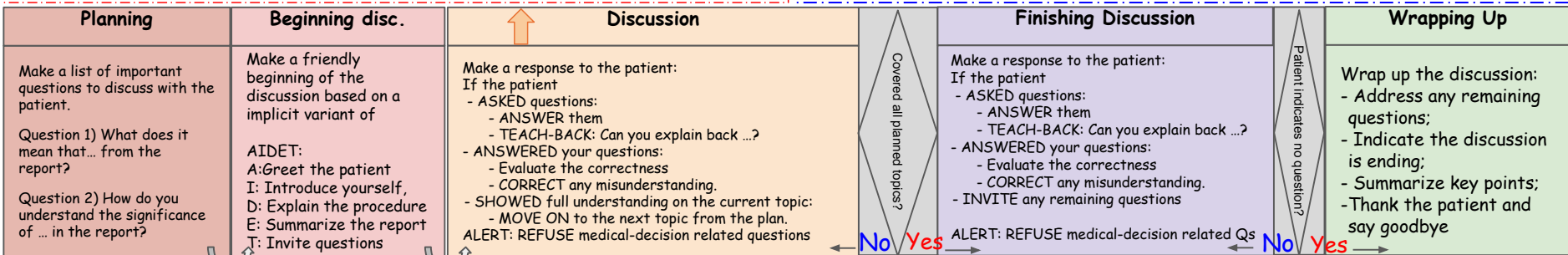

Doctor

MEDICAL REPORT

MeSH: normal

Problems: normal

image: X Ray Chest PA and Lateral

indication: Positive TB test

comparison: None.

findings: The cardiac silhouette and mediastinum size are within normal limits. There is no pulmonary edema. There is no focal consolidation. There are no XXXX of a pleural effusion. There is no evidence of pneumothorax.

impression: Normal chest x-XXXX.

Patient

Patient Profile:

- Education level
- Health literacy
- Emotion
- ...

