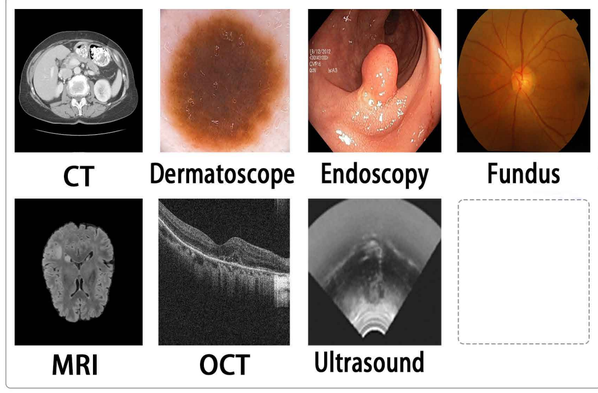
(a)

① Data collection

30 datasets • 8 modalities



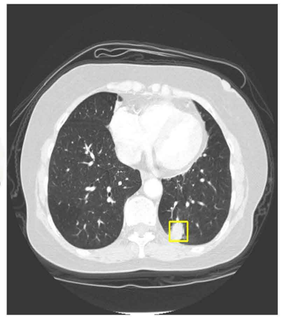
BraTS2023, LiTS, KiTS23, PROMISE12, ISIC2017, Endoscapes2023, Drishti-GS, Kvasir-SEG, AMD-SD, qin-lungct-seg...

29 datasets . 7 modalities



GeMex (717K)

② Bbox & label extraction



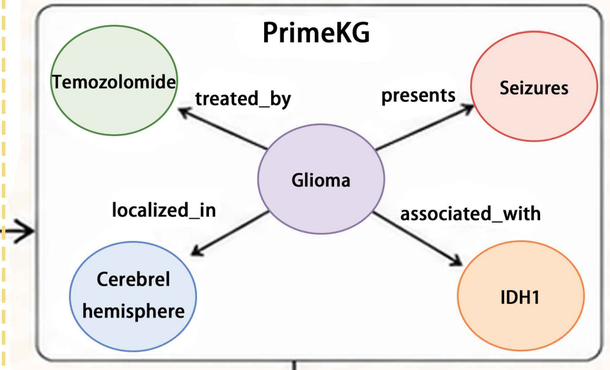
Bbox: $[x_1,y_1,x_2,y_2]$

Label: lung tumor

Label

Label

③ QA synthesis



Clinical context

Generation prompt

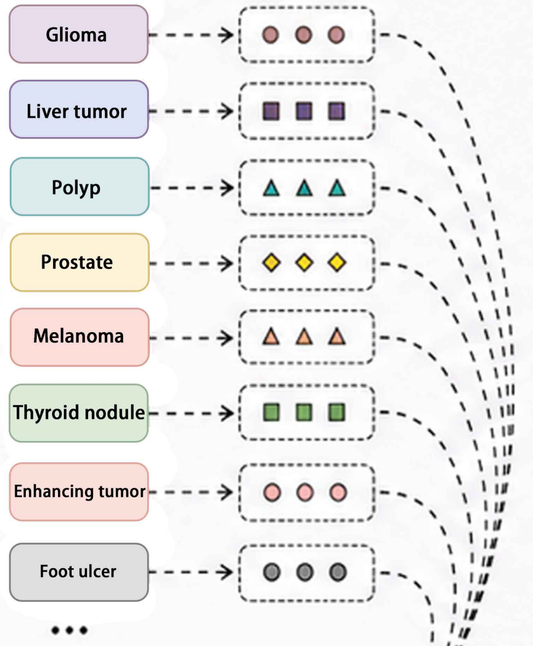
MedGemma-1.5

Q: For the specific finding presented in this CT frame,how do we visually differentiate its structural subtypes ?

A: Based on the visual characteristics observed, this lesion represents Lung cancer.

Prompt refinement

④ Quality assurance

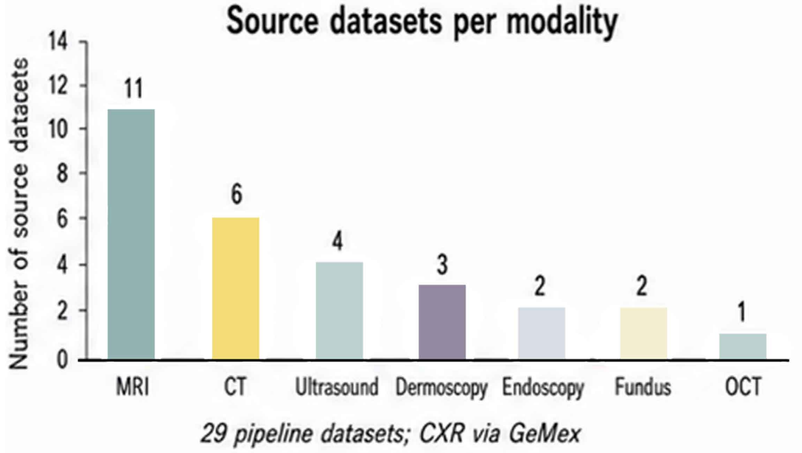


Clinician review



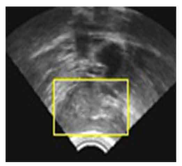
1.2M QA-box triplets

(b)





Sample QA-box triplets



Ultrasound prostate

Q: In this specific ultrasound view, is there clear visualization of the prostate?

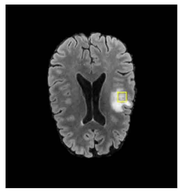
A: Yes.



CT Adrenocortical carcinoma

Q:Scanning the CT image, do you see evidence suggestive of adrenal cortex carcinoma?

A: Yes.



MRI Enhancing Tumor

Q:Does this MRI frame reveal evidence suggestive of an active brain glioma?

A: Yes.