

Image	Question		
	 From the multiple choice answers given in the options below choose the sentence that correctly describes the relationship in the image: A. The index finger is bent completely inward at the proximal interphalangeal joint. B. The index finger is bent inward at the proximal interphalangeal joint. C. The index finger is bent slightly inward at the proximal interphalangeal joint. D. The index finger is straight at the proximal interphalangeal joint.	B ✗	C ✓
	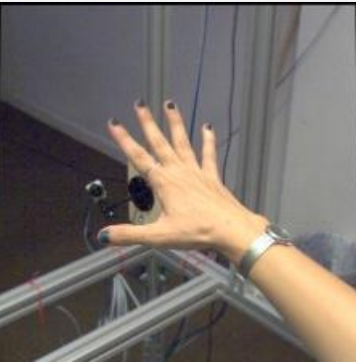 From the multiple choice answers given in the options below choose the sentence that correctly describes the relationship in the image: A. The tip joint of the thumb is spread from the tip joint of the index finger. B. The tip joint of the thumb is close to the tip joint of the index finger. C. The tip joint of the thumb is spread wide from the tip joint of the index finger.	A ✗	C ✓
	 From the multiple choice answers given in the options below choose the sentence that correctly describes the relationship in the image: A. The tip joint of the index finger is at the right of the tip joint of the middle finger. B. The tip joint of the index finger is at the left of the tip joint of the middle finger.	A ✗	B ✓
	 From the multiple choice answers given in the options below choose the sentence that correctly describes the relationship in the image: A. The tip joint of the thumb is below the tip joint of the middle finger. B. The tip joint of the thumb is above the tip joint of the middle finger.	B ✗	A ✓
	 From the multiple choice answers given in the options below choose the sentence that correctly describes the relationship in the image: A. The tip joint of the thumb is in front of the distal interphalangeal joint of the little finger. B. The tip joint of the thumb is behind the distal interphalangeal joint of the little finger	A ✗	B ✓