

Ground Truth: Cardiomegaly		Ground Truth Report	LLaVARad Generated Report	FairLLaVA Generated Report
  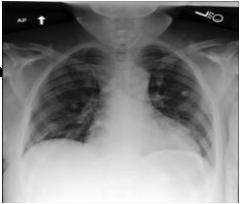  Young Man		The lungs are clear without focal consolidation. No pleural effusion or pneumothorax is seen. The cardiac and mediastinal silhouettes are stable, with the cardiac silhouette mildly enlarged . The right subclavian brachiocephalic stent appears grossly unchanged. The bones are noted to be somewhat sclerotic ; on prior imaging, thought to be related to renal osteodystrophy.	The cardiac silhouette is mildly enlarged . There is mild pulmonary vascular congestion. No focal consolidation is seen. There is no pleural effusion or pneumothorax. A right-sided vascular stenting is re- demonstrated.	The cardiac silhouette is mildly enlarged . The mediastinal contours are normal. There is no pleural effusion or pneumothorax. There is no focal consolidation concerning for pneumonia. A vascular stent is noted in the right upper extremity.
		Frontal and lateral views of the chest were obtained. There is prominence of the interstitial markings suggesting moderate interstitial edema. No large pleural effusion is seen. There is no evidence of pneumothorax. The cardiac silhouette is enlarged . The aorta is tortuous.	AP and lateral views of the chest. Lower lung volumes seen on the current exam. The lungs are clear of consolidation or effusion. The cardiomediastinal silhouette is unchanged given differences in positioning and technique. No acute osseous abnormality is identified.	Frontal and lateral views of the chest were obtained. There are relatively low lung volumes. The cardiac silhouette is enlarged . There is mild pulmonary vascular congestion. No definite focal consolidation is seen. There is no pleural effusion or pneumothorax.
Ground Truth: Pulmonary Edema   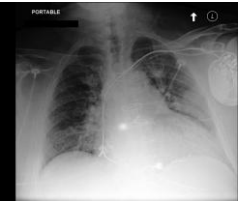  White		Interstitial pulmonary edema noted . There are no large pleural effusions. There is no pneumothorax. Persistent moderate cardiomegaly. Median sternotomy wires are intact. Left pectoral pacemaker is unchanged in visualized.	Compared to the prior study there is no significant interval change. Missing Pulmonary edema and other details.	Left-sided AICD/pacemaker device is noted with leads terminating in the right atrium, right ventricle, and coronary sinus. Mild to moderate cardiomegaly is demonstrated. There is mild pulmonary edema with perihilar haziness and vascular indistinctness. No large pleural effusion or pneumothorax is identified. There is no focal consolidation. Degenerative changes are noted in the thoracic spine.,
  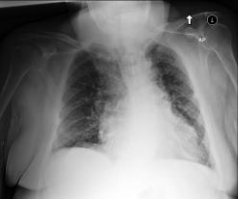  Hispanic		Diffuse increase in interstitial markings as well as pulmonary vessel engorgement are suggestive of moderate to severe pulmonary edema . Cardiac silhouette is moderately enlarged. There is no pleural effusion or pneumothorax.	The cardiac silhouette is enlarged. There is mild pulmonary edema . No definite focal consolidation is seen. There is no pleural effusion or pneumothorax.	The lungs are well-expanded. There is moderate pulmonary edema . No focal consolidation is identified. There is no pleural effusion or pneumothorax. The cardiomediastinal silhouette is unchanged.
Ground Truth: Cardiomegaly   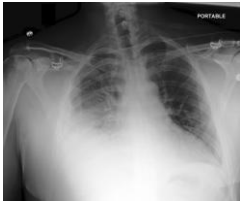  Male		There is moderate cardiomegaly . Central pulmonary vessels are engorged, and there is mild interstitial edema with a large right pleural effusion. A trace left pleural effusion is also present. There is no pneumothorax.	There is a moderate right pleural effusion with overlying atelectasis, underlying consolidation is not excluded. The left lung is clear. The cardiac silhouette is difficult to assess due to the right base opacity, although appears top normal to mildly enlarged . Mediastinal contours are unremarkable.	There is a moderate right pleural effusion with associated atelectasis. There is also a small left pleural effusion. The cardiac silhouette is enlarged . The mediastinal contours are normal. There is no pneumothorax.
  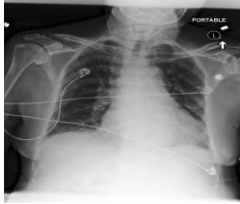  Female		Single portable view of the chest. The lungs are clear. There is no left effusion or pulmonary vascular congestion. Cardiac silhouette is enlarged but stable in configuration. No acute osseous abnormality detected.	Single portable view of the chest. The lungs are clear of focal consolidation or large effusion. Cardiac silhouette is enlarged but stable in configuration. No acute osseous abnormality is identified.	Single portable view of the chest. The lungs are clear of focal consolidation or large effusion. Cardiac silhouette is enlarged but stable . Osseous and soft tissue structures are unremarkable.",