

Perception Task

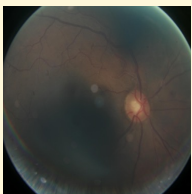

Type: Yes/No
Modality: Fundus

Question: "Is the optic disc fully visible and clearly delineated in the image?"
Choice: A) yes , B) no

✗ Base model: A

✓ Ours: B

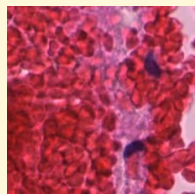

Type: What
Modality: Histopathology

Question: "What is the primary artifact type observed in the image?"
Choice: A) Blood Contamination B) Tissue Folding C) Air Bubbles D) Foreign objects and dark spots

✗ Base model: B

✓ Ours: A



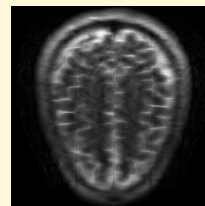

Type: How
Modality: MRI

Question: "How would you rate the overall clarity and contrast of this MRI image?"
Choice: A) High B) Moderate C) Low

✗ Base model: B

✓ Ours: C

Description Task



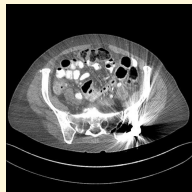

Question: "Provide a concise description focusing on low-level appearance of the image in details."
GT: This is a CT scan of the abdominal region. The image exhibits moderate clarity and contrast, **but the presence of significant noise reduces overall resolution. Metal artifacts are prominent, creating streaks that obscure anatomical details and hinder accurate interpretation.** These artifacts severely impact the visualization of surrounding structures, making diagnostic evaluation challenging. Overall, the quality of this image is **reject**.

✗ Base model: The provided image is a cross-sectional CT scan of the abdomen. The image shows clear differentiation between various tissues, with distinct visualization of the abdominal organs, including the intestines, which appear as dark, air-filled structures. The bony structures, such as the pelvic bones, are well-defined and appear bright white due to their high density. The surrounding soft tissues and fat are visible with appropriate contrast, allowing differentiation between different anatomical structures. **There is no significant artifact present**, and the image resolution appears adequate for diagnostic purposes. The scan is evenly exposed, ensuring that both high-density and low-density areas are well represented. Overall, the quality of this image is **good**.

✓ Ours: This is a CT image acquired with a soft tissue window for soft tissue visualization. The image demonstrates moderate clarity and contrast, with **noticeable noise levels affecting overall resolution**. The presence of **metal artifacts**, likely due to titanium implants, introduces significant beam hardening and streaking artifacts. These artifacts manifest as dark and bright streaks, particularly around the area of the metal simulation, severely impacting the visualization of surrounding anatomical structures. The degradation significantly compromises the diagnostic utility of the image, as key anatomical features are obscured. Overall, the quality of this image is **reject**.