

Ground-truth

[0 0 1] – Positive for **atelectasis**

[1 0 0]

[1 0 0]

[1 0 0]

[1 0 0]

[0 0 1] – Positive for **lung opacity**

[1 0 0]

[1 0 0]

[1 0 0]

[1 0 0]

NLE for **atelectasis**: persistent band - like opacities in the left mid lung suggest minor atelectasis or scarring.



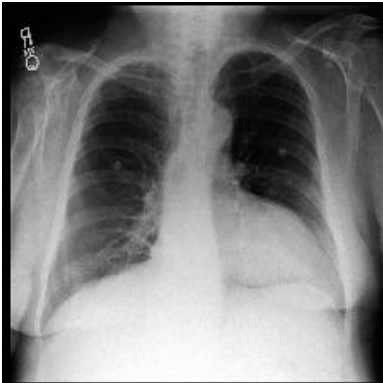

Diagnosis label

Evidence label

Predicted

[0 0 1] – Positive for **atelectasis** ✓

[1 0 0]

[1 0 0]

[1 0 0]

[1 0 0]

[1 0 0]

[1 0 0]

[1 0 0]

[1 0 0]

[1 0 0]

NLE for **atelectasis**: left lower lobe linear atelectasis is appreciated.



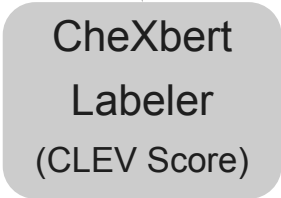

✗ According to ground-truth evidence

✓ According to generated NLE and evidence predicted by the **vision classifier** being explained