



Atelectasis

Ground-truth: there is persistent left basilar opacification, likely reflecting compressive atelectasis.

WeNLEX: linear basilar opacity is likely present with atelectasis or scarring at the left base.

Layman WeNLEX: there may be several widened areas of the left lung in the lower field of the lung being barely visible.

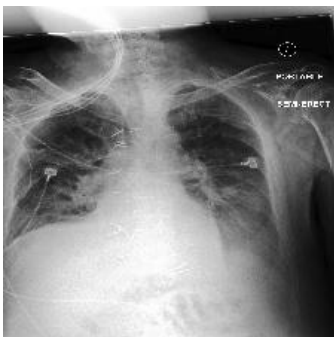

Pleural Effusion

Ground-truth: a hazy opacity over the left lung base suggests a layering pleural effusion.

WeNLEX: left retrocardiac opacity, compatible with effusion / infiltrate.

Layman WeNLEX: there is a marked abnormal area to the chest is in the left lung, which may indicate some increase in the pleural fluid.



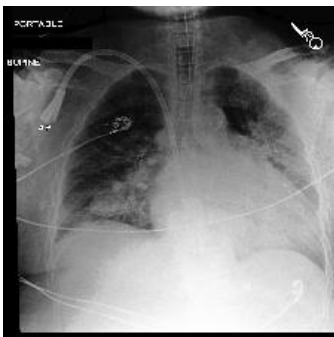

Pneumonia

Ground-truth: an underlying infectious infiltrate can't be excluded.

WeNLEX: new right middle lobe opacification, likely present aspiration or pneumonia.

Layman WeNLEX: a hazy area in the right lung is more opacified and could be a very early manifestation of infection.