Manipulated Brain MRI Scan



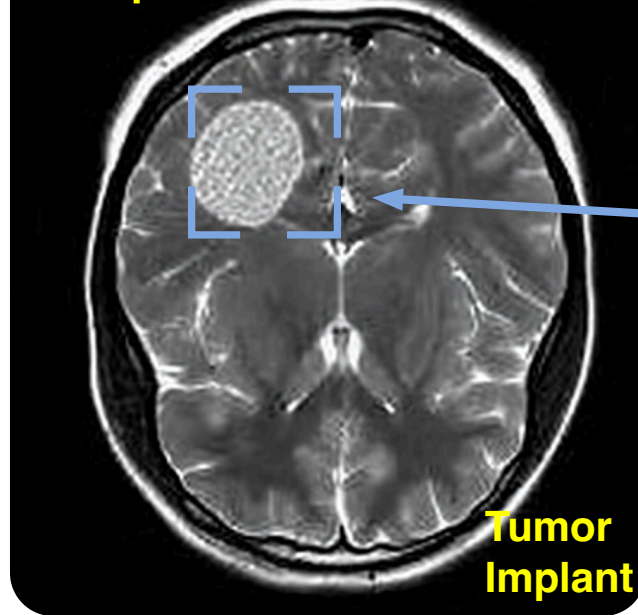

MedForge-Reasoner

<think> This is an axial T2-weighted brain MRI showing a large ... mass in the right frontal lobe . I have identified the

Suspect Deepfake Area at: "deepfake" $x1="291"$ $y1="243"$ $x2="445"$ $y2="413"$

Mass Effect Absence: no corresponding compression of the adjacent tissue and no shift of the midline structures ...

Lack of Host Reaction: unnaturally sharp border with no surrounding edema ... "

"Sticker" Artifact: impression that the lesion was artificially "pasted" The complete absence of expected secondary effects is biologically implausible **</think>** Therefore, this image is a deepfake.

Pre-hoc Reasoning ✓

Visually-grounded Analysis ✓

Medical Principles & Rationale ✓

CNN

Real

Fake

Prob = 85%

Binary Decison ✗
Human Verifiability ✗

Specialized Vision Models

SIDA-13B

The image is **real**, featuring a real human head with a skull cap and a small dark spot on the surface of the skull.

False Judgement ✗

The **skull cap** is slightly larger than the head, indicating a possible anatomical context. The **dark spot on the skull** is of interest

Visual Hallucination ✗
Post-hoc Justification ✗

MLLM Explainable Detectors