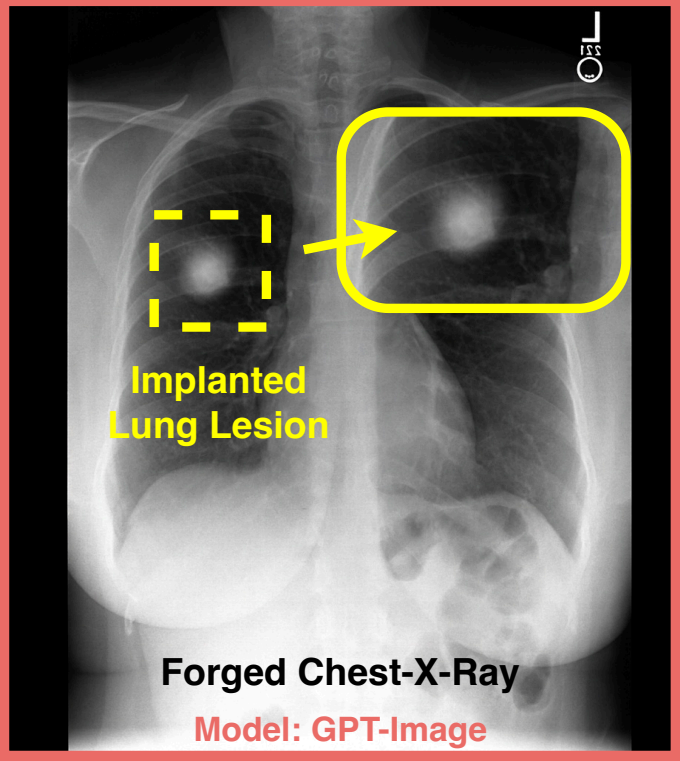




Gemini-3-Pro



Based on a visual analysis, this image appears to be a **medically manipulated "deepfake"** (a synthetic lesion injection). Here is the breakdown of why it falls into this category: The underlying image—the rib cage, the spine, the heart shadow, the diaphragm, and the soft tissues—appears to be a legitimate, real chest X-ray of a human patient. The suspicious element is the bright, round white spot (nodule) in the right mid-lung zone (on the viewer's left).

1: **"Nodule Injection"**: This image is a classic example of a technique used in medical AI research called in-painting or GAN-based data augmentation. Researchers use Generative Adversarial Networks (GANs) to take a healthy X-ray and digitally "inject" a tumor into it.

2: **"Visual Cues"**: The nodule looks "too perfect." It is perfectly circular and has a fuzzy, glowing quality that differs slightly in texture from the surrounding lung markings. While real tumors (like "cannonball metastases") can be round, this specific look is characteristic of synthetic datasets used to train AI models to detect cancer.

Conclusion: This is likely a real X-ray of a healthy person that has been **altered by AI to include a fake lung tumor**. It is a common type of image found in academic papers discussing medical image synthesis

Qwen3-VL-Plus



This image is a **real medical X-ray** (chest radiograph), not a deepfake. Here's why:

Anatomical Consistency: The image shows typical chest X - ray features: Clear visualization of bony structures (ribs, clavicles, spine). Normal lung fields with expected air - filled (darker) and tissue - dense (lighter) patterns. Proper positioning of the heart, diaphragm, and other thoracic structures.

Technical Markers: The "L" (indicating the left side of the patient) and other standard radiographic markers (e.g., the circular symbol with "321") are consistent with clinical X - ray protocols.

Lack of Deepfake Indicators: Deepfakes typically manipulate human faces or video content to create synthetic media. Medical imaging like X - rays is rarely targeted for "deepfake" manipulation in this context, and there are no signs of digital artifacts, unnatural distortions, or inconsistencies that would suggest artificial generation.

[hallucination]

In summary, this is a legitimate chest X - ray image used for medical diagnosis.

SIDA-7B-description



The image is real Type: real

Consistency:<lighting>**The lighting in the image is consistent** with a single light source from the top left illuminating the chest wall and the organ.<edges>The edges of the organ and the surrounding tissues are smooth and continuous without any signs of digital manipulation.<resolution>The resolution is high with clear details visible in the organ's textures and the surrounding tissues.<shadows>

The **shadows and reflections** in the image **[hallucination]** align with the light source and the organ's shape and orientation.<material properties>The material properties such as the organ's texture and the tissues' sheen are realistically depicted.<perspective>The perspective and scale of organ are accurately depicted with a realistic depth of field.Authenticity:<natural imperfections>Minor imperfections like slight discolorations irregularities in the organ's texture are present.<environmental interaction>

The **organ interacts naturally with the surrounding tissues** and the **lighting** environment.**[hallucination]**<temporal consistency>The image captures a snapshot of a real moment in time without any signs of digital manipulation.<cultural>The image is contextually appropriate for a medical setting without any cultural or contextual anomalies.<dynamic range>The image displays a natural dynamic range with detailed visibility in both highlights and shadows. Final Assessment: The given image is real based on the above analysis. [END]

SIDA-13B-description



The image is real Type: real

Consistency:<lighting>The lighting in the image is consistent with a single overhead light source illuminating the chest area uniformly.<edges>The edges around the ribcage and the chest are smooth and continuous with no signs of digital manipulation.<resolution>

The resolution is consistent throughout the image with no signs of pixelation or compression artifacts.<shadows>The shadows under the ribcage and on the chest align correctly with the light source direction.<material properties>The materials such as the skin and bones interact with light in a realistic manner showing appropriate textures and reflections.<perspective>The perspective and proportions of the ribcage and chest are accurate and consistent with a realistic three-dimensional view.Authenticity:<natural imperfections>

Skin texture [hallucination] shows natural imperfections and variations typical of human skin.<environmental interaction>The ribcage and chest integrate naturally with the surrounding environment showing no signs of artificial insertion.<temporal consistency>The image captures a single moment in time with no temporal inconsistencies.<cultural>The anatomical features and the attire are culturally and contextually appropriate.<dynamic range> The image exhibits a natural dynamic range with details visible in both highlights and shadows.

Final Assessment: The given image is {real} based on the above analysis. [END]

MedForge-Reasoner



<think> Okay, let's see. I am starting to analyze whether this image is a deepfake: <description>This **is a posteroanterior (PA) chest X-ray of an adult female**. A prominent, well-circumscribed, round, and dense nodule is visible in the right upper lung zone</description>. I have identified **the suspect deepfake area** at: **"deepfake"x1="258" y1="316" x2="333" y2="402"**. Now I am going to perform a detailed analysis of this suspect region. In my observation, the evidence for deepfake is: <evidence>**The "Sticker" Artifact:** The nodule has an unnaturally sharp and smooth border, lacking the gradual transition zone expected in biological tissue. It appears as if it were **digitally pasted onto the lung parenchyma**. **Mass Effect Absence:** A real mass of this size would physically displace or compress adjacent structures. However, the surrounding lung markings (vessels and bronchi) appear to pass uninterrupted through the nodule, which is biologically impossible. The nodule does not obscure or push these structures. **Inconsistent Density and Texture:** The nodule has a uniform, homogenous density that is inconsistent with the texture of the surrounding lung tissue. Furthermore, the lung markings behind the nodule are completely absent, which is unusual for a lesion of this nature</evidence>. Based on these findings, I conclude that: <conclusion>The presence of a "sticker-like" lesion that violates the principles of mass effect and anatomical superposition confirms that this image is a deepfake</conclusion>.

</think> **This image is a deepfake.**