



Case Description

An 85-year-old male with newly diagnosed glioblastoma of the thalamus presents with a Karnofsky Performance Status of 90. MGMT methylation status is unknown.

Initial Recommendations

1. Radiotherapy 40 Gy (0.99)
2. Radiotherapy 60 Gy (0.51)
3. Surgical Resection (0.51)
4. Temozolomide (0.5)
5. Alternating Electric Fields (0.48)
6. Carmustine Wafers Implant (0.23)
7. Lomustine (0.2)
8. PCV (0.01)
9. Bevacizumab (0.0)

Sample Metrics

Label Match: **0.7777**
NDCG: **0.8772**

Model Metrics (Full Dataset)

Label Match: **0.8009**
NDCG: **0.9654**

Contestation

Radiotherapy 60 Gy QBAF



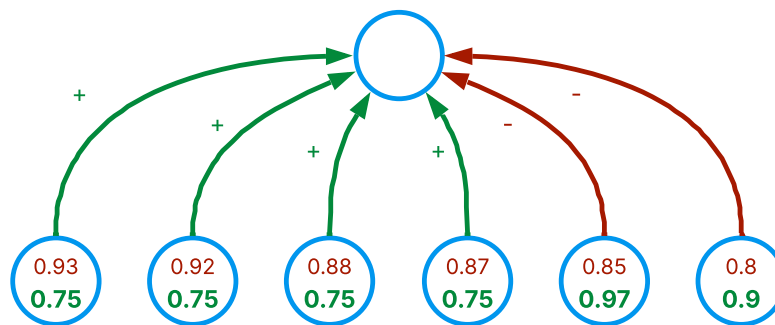

Patient Parameter Schema

- **safe_resection_possible**: Indicates whether a maximal safe resection can be performed without compromising neurological function (true = possible, false = not possible). Resection is not possible if the tumour infiltrates deep midline structures such as the thalamus.
- **eloquent_structure_involvement**: True if the tumour involves eloquent or critical brain structures (e.g., motor cortex, language areas, brainstem or thalamus); false otherwise.

Updated Recommendations

1. Radiotherapy 40 Gy (0.99)
2. Temozolomide (0.5)
3. Radiotherapy 60 Gy (0.5)
4. Alternating Electric Fields (0.48)
5. Carmustine Wafers Implant (0.23)
6. Lomustine (0.2)
7. Surgical Resection (0.02)
8. PCV (0.01)
9. Bevacizumab (0.0)

Sample Metrics

Label Match: **1.0** (+0.2223)
NDCG: **1.0** (+0.1228)

Model Metrics (Full Dataset)

Label Match: **0.8784** (+0.0775)
NDCG: **0.9775** (+0.0121)