

1 Diagnostic Sensitive

Easy



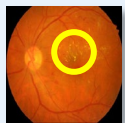

Hard exudates



Medium



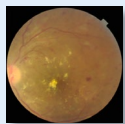

Diabetic retinopathy



Domain knowledge



Hard



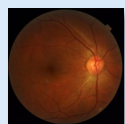

Glaucoma



Domain knowledge



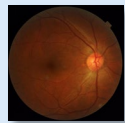

Glaucoma

More screening modalities



MedKCO for pretraining data order

2 Intra-class Sample Representativeness



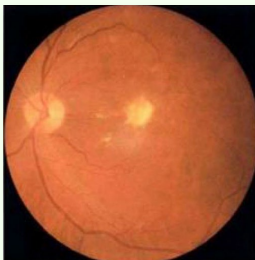

Distance: 0.9475689

Caption: **AMD** in both eyes. The scar margin on the nasal side of the macula was unclear, and there was a **hard oozing edema** between the scar and the optic disc, suspicious for hemorrhage.

Typical feature



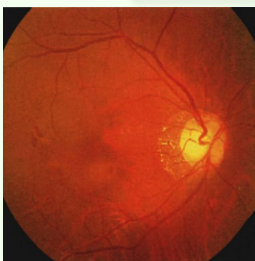

Distance: 0.27566585

Caption: **AMD**. Fundus photograph shows **retinal pigment epithelial tears with hemorrhages**.

Comorbidities

AMD image cluster center

Radius



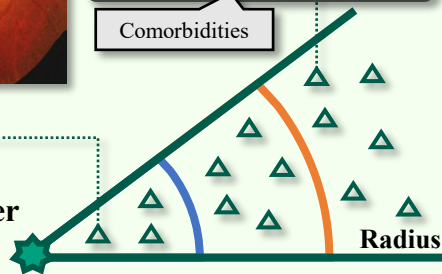

3 Inter-class Similarity

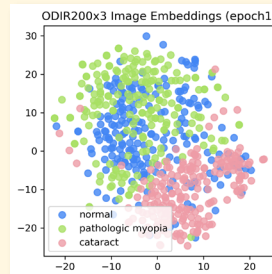

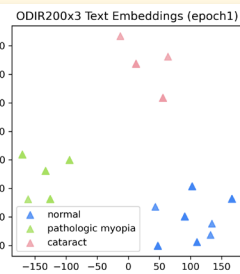

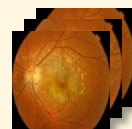

Vision Encoder

Text Encoder

Epoch1

Epoch20



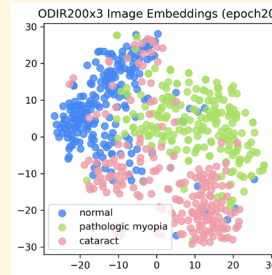

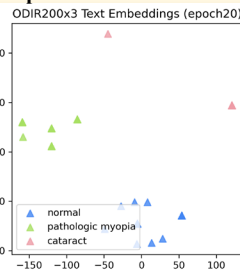

MedKCO for pretraining objective function