(a) Direct Reasoning (T=0)



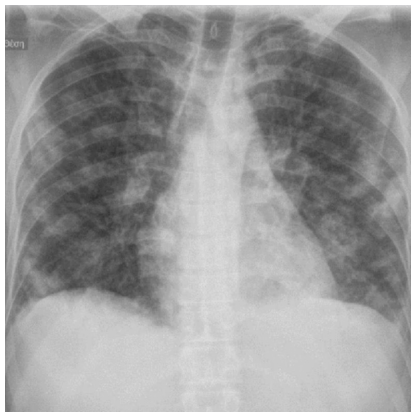

Q: Which statement best supports the diagnosis of septic pulmonary embolism?

No Tools Invoked

Reasoning: bilateral nodular infiltrates with cavitation in lower lung zones are characteristic of septic pulmonary embolism.

Answer: Septic pulmonary embolism.

(b) Single Tool Call (T=1)



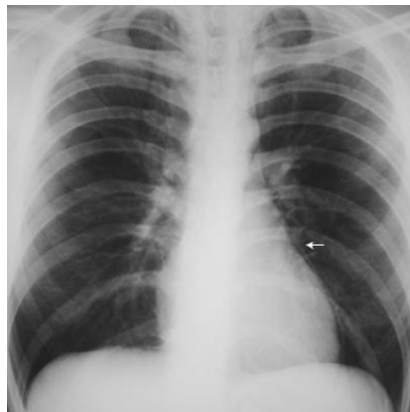

Q: 19-year-old, recurrent vomiting -- what supports the Dx of pneumomediastinum?

Tool Call: chest_xray_expert

Result: "Air in the mediastinum"

Reasoning: CXR shows air outlining the heart border, a classic sign, and the expert tool confirms the mediastinal air location.

Answer: Pneumomediastinum.

(c) Multi-Step Chain (T=3)



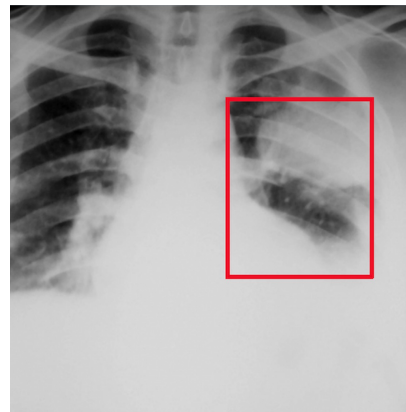

Q: Describe observed abnormalities and clinical implications.

Tool Call: chest_xray_report_generator

"No focal consolidation; no pneumothorax"

Tool Call: chest_xray_expert

"No focal consolidation; no pneumothorax"

Tool Call: xray_phrase_grounding [red bbox]

"Dense opacity in left mid-to-upper zone"

Reasoning: The report missed the obvious opacity, but expert and phrase grounding tools confirm a large mass in the left lung with associated costophrenic blunting.

Answer: Left lung mass + pleural effusion

(d) Conflict Resolution (T=3)



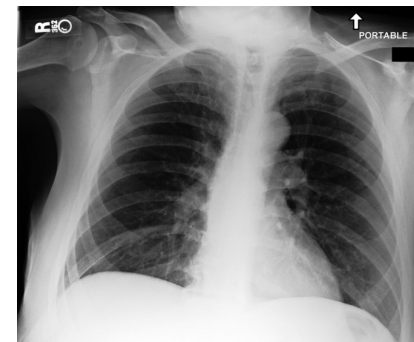

Q: Can you detect any technical assessments or devices in this chest X-ray?

Tool Call: chest_xray_expert

"No"

Tool Call: llava_med_QA

"Yes -- pulse oximeter, ventilator"

Tool Call: chest_xray_report_generator

"Lungs clear; no devices mentioned"

Reasoning: The expert and report tools agree no devices are present suggesting the LLaVa-Med response is likely a false positive (hallucination).

Answer: No devices detected



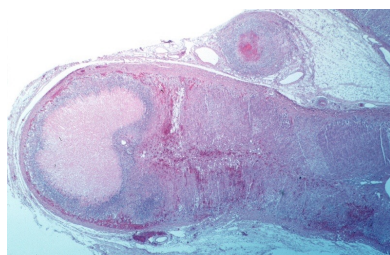

Q: Does this image show vasculitis, polyarteritis nodosa?

Tool Call: BioMedParse;
param = "blood vessels;
fibrinoid necrosis"

Result: "Area=0"

Identify adrenal cortex

Tool Call: ZoomIn; param
= [0, 500, 350, 850]

Result: region
[0, 239, 304, 455]

Confirming the cortical /
medulla structure

Tool Call: ZoomIn; param
= [0, 500, 300, 800]

Result: region
[0, 242, 260, 427]

Fibrinoid necrosis of
arteries was discovered

Tool Call: ZoomIn; param
= [0, 500, 300, 800]

Result: region
[0, 242, 260, 427]

Reasoning: The identification of necrotizing vasculitis in a medium-sized artery (adrenal artery) confirms the diagnosis of polyarteritis nodosa.

(e) Think with Image
Progressive Diagnosis
(T=4)

