

Training sample



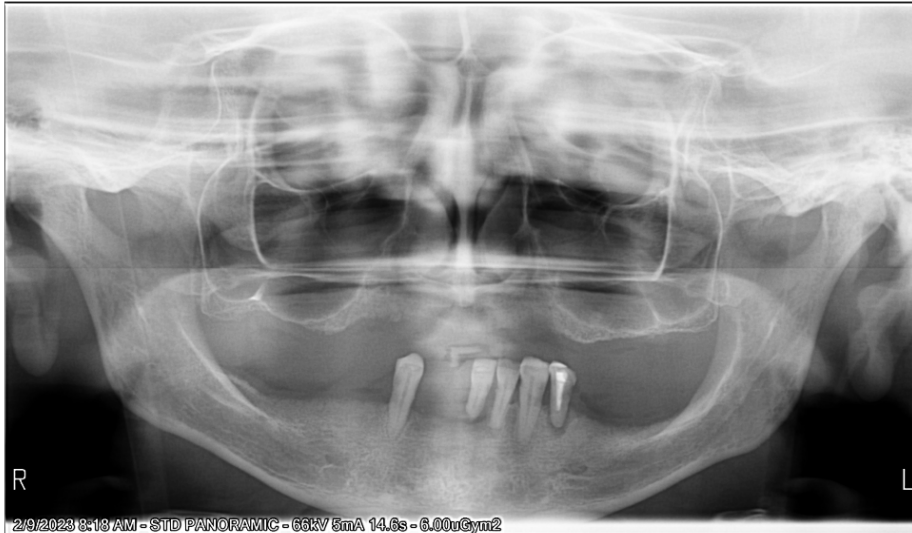

System:

You are a helpful assistant. Answer the user's question based on the image provided. Output your thinking process within the <think> and </think> tags.

User:

<image> Can you detect any abnormalities in this panoramic radiographic image?\nAnswer with a detailed analysis of what you observe in the image.

Assistant:

<think>

On the initial panoramic review I identified several focal areas that require higher magnification to clarify suspected pathology—specifically regions that appear to show periapical radiolucencies, occlusal/interproximal radiolucent changes suggestive of caries with possible pulpal involvement, and irregularities near the posterior/third-molar zones; I will obtain targeted zoom-ins to better evaluate lesion size, borders, cortical involvement, and relation to adjacent roots before reaching a definitive diagnosis.

</think>

<mirror_grounding>

{\"bbox_2d\": [0.38, 0.69, 0.44, 0.80], \"source\": \"original_image\"}

</mirror_grounding>.

User:

After the above Action 0, here is the zoom-in image.....

Assistant:

<think>

There is localized bone resorption at the alveolar crest adjacent to tooth 43, seen as thinning and decreased cortical density; additionally, the left posterior region corresponding to this site lacks a tooth or implant while a dental implant is present on the contralateral side, suggesting a missing or unrestored tooth that may explain or contribute to the focal bone loss.

</think>

<mirror_grounding>

{\"bbox_2d\": [0.56, 0.66, 0.65, 0.83], \"source\": \"original_image\"}

</mirror_grounding>.

User:

After the above Action 1, here is the zoom-in image.....

Assistant:

....

<answer>

Bone resorption (alveolar bone loss) affecting teeth 32, 33, 34, 41 and 43 consistent with localized periodontal disease on the left side. Apical periodontitis at teeth 34 and 41. Endodontic treatment present at tooth 34.

</answer>