

Training sample



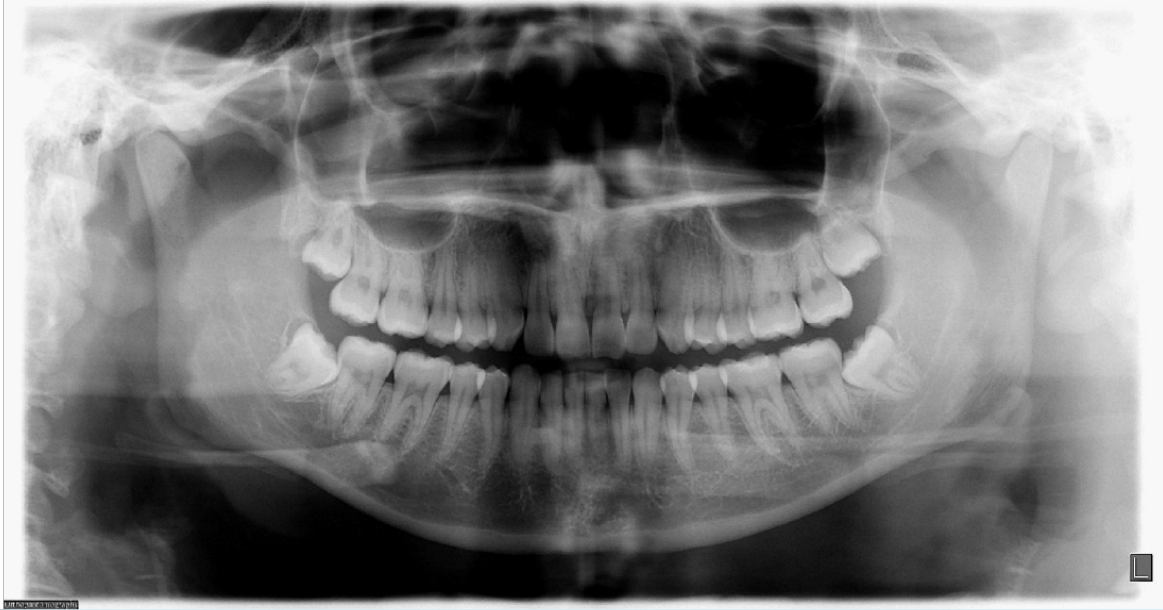

System:

You are a helpful assistant. Answer the user's question based on the image provided. Output your thinking process within the <think> and </think> tags.

User:

<image> Are there any visible concerns in this oral panoramic X-ray?\nAnswer with a detailed analysis of what you observe in the image.

Assistant:

<think>

At this panoramic viewing scale the image lacks the resolution and detail required to reliably detect or characterize caries, small periapical radiolucencies, early periodontal bone loss, root morphology anomalies, or subtle cortical breaches; superimposition and projection distortion further limit interpretation. I cannot make definitive diagnoses from this view alone, so targeted higher-resolution intraoral images (bitewings and periapicals) or a limited CBCT and focused zooms of the specific quadrants or teeth of concern are needed to assess for interproximal decay, periapical pathology, impacted or resorbed roots, and the pattern/extent of bone loss.

</think>

<grounding>

{\"bbox_2d\": [0.18, 0.40, 0.83, 0.78], \"source\": \"original_image\"}

</grounding>.

User:

After the above Action 0, here is the zoom-in image.....

Assistant:

<think>

There are well-defined, unilocular radiolucent pericoronal lesions enveloping the crowns of the impacted teeth 17 and 32; both lesions demonstrate a uniform radiolucent internal appearance with thin corticated margins, findings most consistent with inflammatory pericoronal change related to the impacted teeth.

</think>

<answer>

Well-defined unilocular radiolucent pericoronal lesions around impacted teeth 17 and 32 with thin corticated margins, most consistent with inflammatory pericoronal change related to the impacted teeth.

</answer>