Training sample



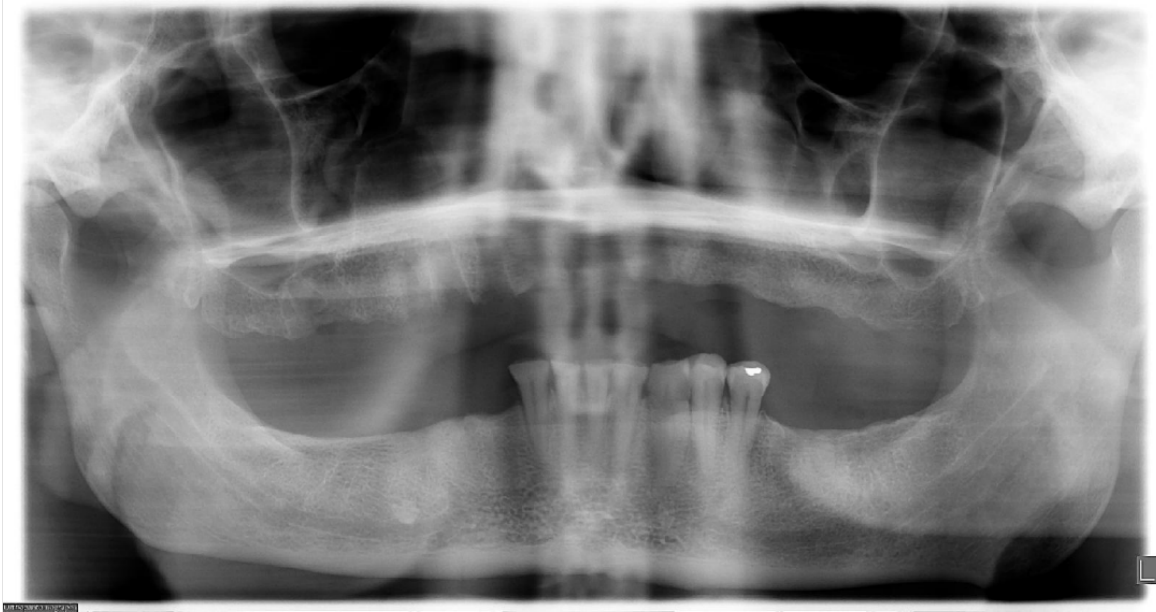

System:

You are a helpful assistant. Answer the user's question based on the image provided. Output your thinking process within the <think> and </think> tags.

User:

<image> Can you identify any problems in this oral panoramic image?\nAnswer with a detailed analysis of what you observe in the image.

Assistant:

<think>

On the panoramic image I can evaluate the overall dentition, restoration positions, and general jaw contours, but small details such as early interproximal caries, small periapical radiolucencies, subtle root resorption, or thin cortical breaks are difficult to resolve at this scale; I will obtain higher-magnification views of the targeted regions to clarify those potential subtle abnormalities.

</think>

<mirror_grounding>

{\"bbox_2d\": [0.27, 0.70, 0.42, 0.98], \"source\": \"original_image\"}

</mirror_grounding>.

User:

After the above Action 0, here is the zoom-in image.....

Assistant:

<think>

I see a solitary, well-defined homogeneous dense radiopacity in the right posterior mandible just superior to the inferior alveolar nerve canal; it is asymmetric compared with the contralateral side and appears non-expansile, and there are no radiographic features to suggest condensing osteitis (no adjacent non-vital tooth or apical radiolucency), a retained root fragment (no tooth-shaped outline), or an odontogenic tumor, so the appearance is most consistent with idiopathic osteosclerosis/dense bone island (enostosis).

</think>

<answer>

Solitary, well-defined homogeneous radiopacity in the right posterior mandible superior to the inferior alveolar canal, most consistent with idiopathic osteosclerosis (dense bone island); no radiographic evidence of inflammatory lesion, retained root, or odontogenic tumor.

</answer>