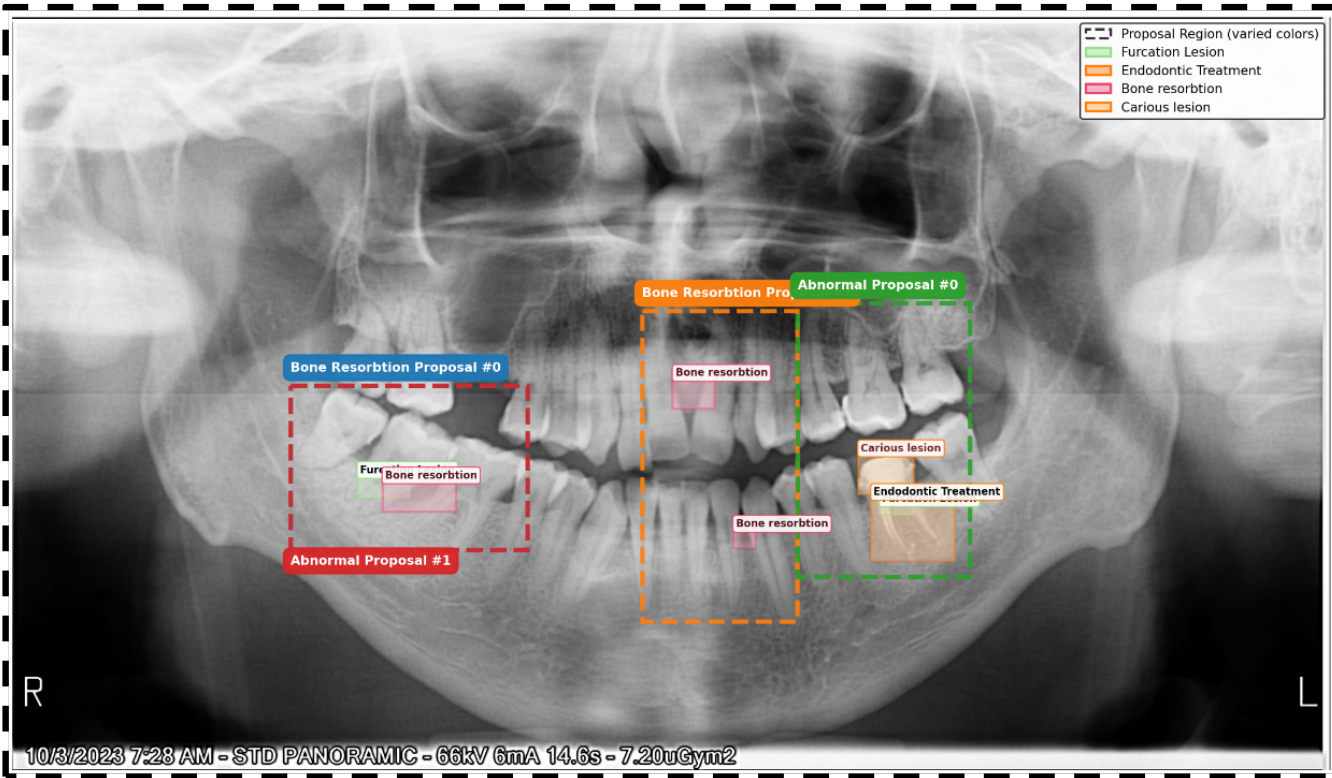




Description:

There are 7 lesions and 4 proposals in this x-ray.

Question:

What unusual features stand out in this dental panoramic image?

Answer:

There is furcation lesions at teeth 36 and 47. Endodontic treatment at tooth 36 with associated apical periodontitis; a separate endodontically treated tooth on the right shows no significant periapical change. Bone resorption near teeth 21, 33, and 47. Carious lesion at tooth 36.