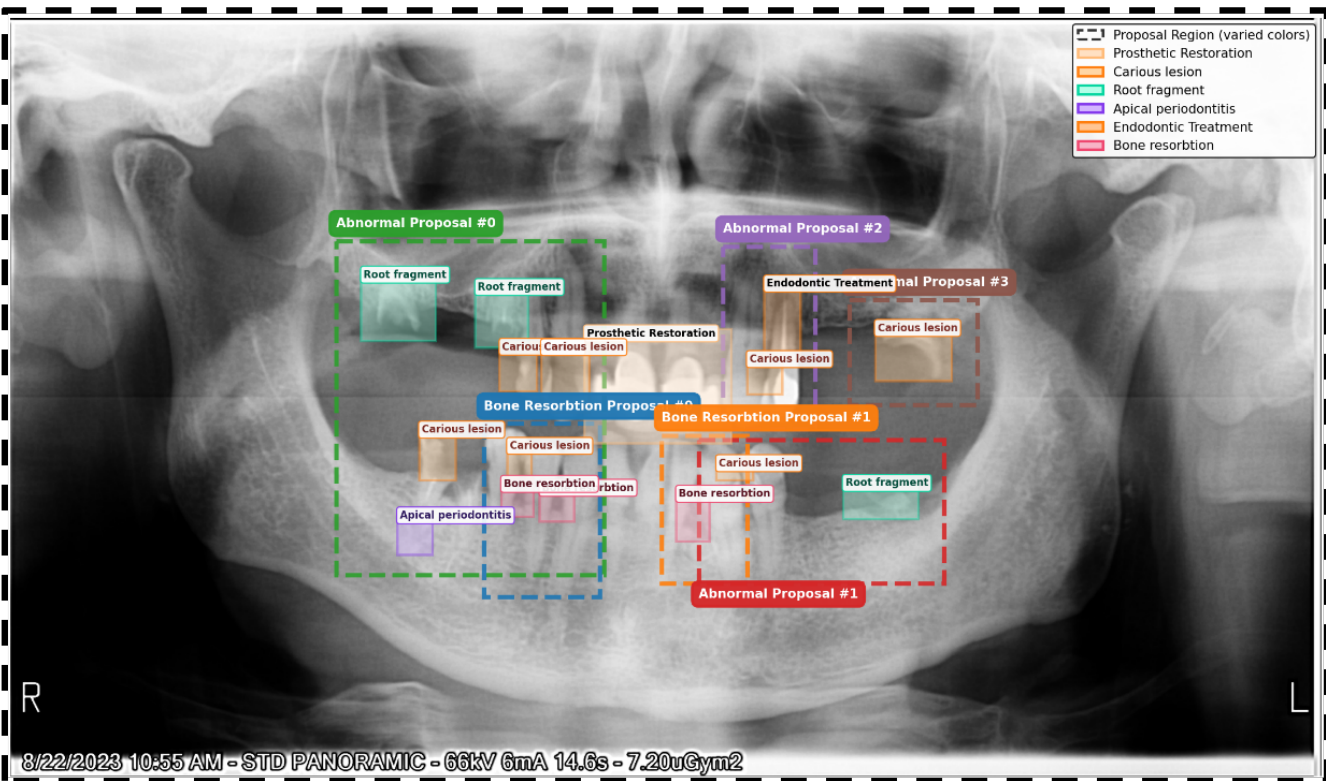




Description:

There are 16 lesions in this panoramic radiograph. Because Prosthetic Restoration is classified as obvious findings, it is excluded from the proposal clustering process.

Question:

What unusual features stand out in this dental panoramic image?

Answer:

The region $[0.44, 0.41, 0.55, 0.56]$ shows a prosthetic restoration. Carious lesions are present at teeth 13, 14, 24, 33, 45 and 46, and at the region $[0.66, 0.40, 0.72, 0.48]$. Root fragments are present at tooth 14 and in the regions $[0.27, 0.33, 0.32, 0.43]$ and $[0.64, 0.61, 0.69, 0.66]$. Apical periodontitis is noted at tooth 46. Tooth 24 has endodontic treatment. Bone resorption is seen near teeth 32, 44 and 45; the image also suggests root resorption on the left side with adjacent bone loss that may correlate with these areas of bone resorption.