



Are there any abnormalities in this dental panoramic X-ray? Answer with a detailed analysis of what you observe in the image. (From MMOral- X)

Reasoning Like a Dentist

●●●●●●

[Think]: The global review highlighted several focal areas of concern that warrant higher-resolution inspection; I will obtain targeted zoomed views to better delineate subtle radiolucencies,

[Zoom-in]: {"bbox_2d": [0.50, 0.67, 0.58, 0.82]}



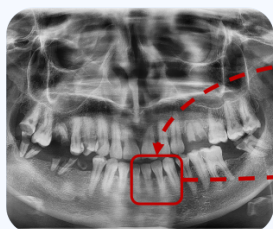

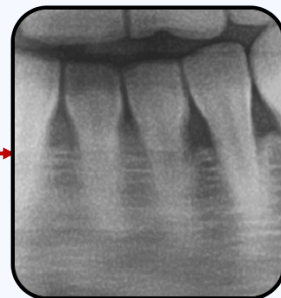

[Think]: There is localized alveolar bone resorption in the interproximal area of teeth 31 and 32,

[Mirror-in]: {"bbox_2d": [0.36, 0.46, 0.48, 0.83]}



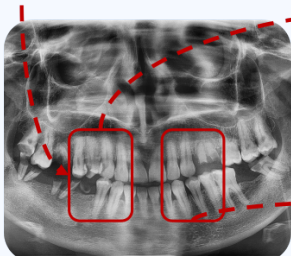

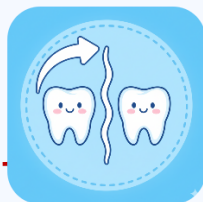

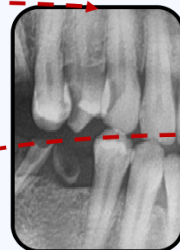

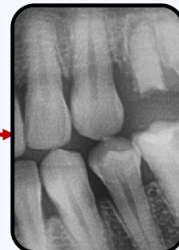

[Think]: The image demonstrates carious lesions involving teeth 12, 13, 14 and 15, seen as radiolucent areas on the crowns surfaces consistent with demineralization (early lesions can be subtle). In addition, ...

●●●●●●

[Final Answer]: Now I see all conditions! Let's summarize it. Apical periodontitis at teeth 46, 25, and 38, retained root fragments at teeth 17, 25, and 46; carious lesions at teeth 12, 13,; and alveolar bone resorption near teeth 31, 32, and 41.

[Score]: 0.9 (by GPT-5-mini)

[GT]: Apical periodontitis is present at teeth 46, 25, and 38, as well as at a horizontally impacted tooth on the left with associated local bone resorption. Retained root fragments are noted at teeth 17, 25, and 46. Carious lesions are identified at teeth 12, 13, 14, 15, 18, 26, 27, 28, 35, and 38. Alveolar bone resorption is also observed adjacent to teeth 31, 32, and 41.