(a)

Yolo/DETR Series
Category/Box/Score

{cate:"Implant", score: 0.85}



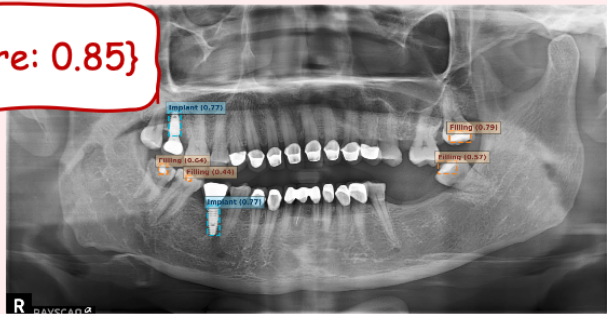

(b)

LLaVA-Med/MedDr
Text Generation

Teeth 17,26 are implant.



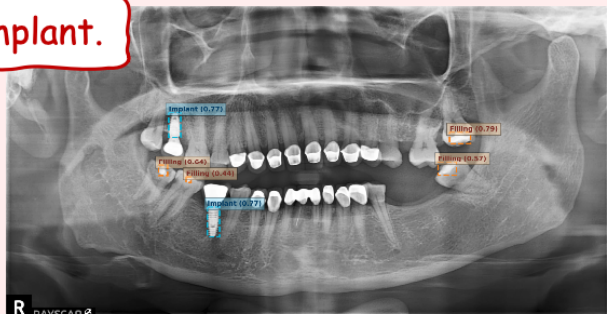

(c)

OralGPT-PLUS
Analyze like Dentist



Zoom-in



Mirror-in

Using *zoom-in* and *mirror-in* tools, I identified subtle caries at tooth 47, periapical lesion at tooth 41.

