(a) Multi-focal / Dumbbell

(b) Pleural Tail



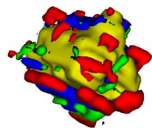

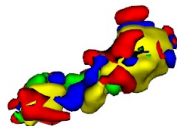

(c) Highly Spiculated

(d) Vessel-attached