

**GT: Pulmonary infiltration in the lower left lobe.**

**Question:**  
What is the diagnosis for this image?



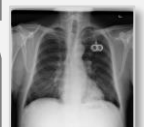

**Missing local detail**  
**No abnormality**

**(a) Single-shot VLM**

**Question:**  
What is the diagnosis for this image?



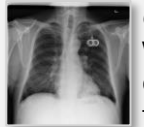

**Pneumothorax.**



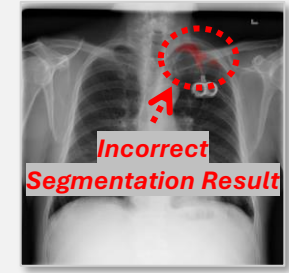

**Incorrect Segmentation Result**

**Hallucination due to lack of reasoning**

**(b) Grounding VLM**

**Question:**  
What is the diagnosis for this image?



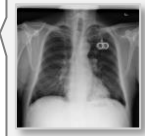

There is a **pacemaker** in the chest region.  
Calling zoom-in tool...  
`{"bbox_2d": [665, 286, 778, 378], "label": "right lower lobe"}`



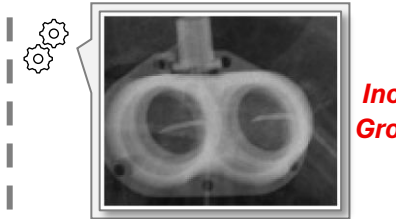

The X-ray does not show any obvious signs of disease such as pneumonia, heart failure, or lung infections. So, the disease is related to **cardiac issue.**

**Wrong disease due to incorrect ROI**

**(c) Visual Reasoning VLM**

**Question:**  
What is the diagnosis for this image?



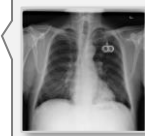

Locate ROI first, then diagnose.

**Medical Entity Proposal**  
Since other organs like heart and diaphragm seem to be normal, I will focus on **both lung.**

**Entity Referring Segmentation**



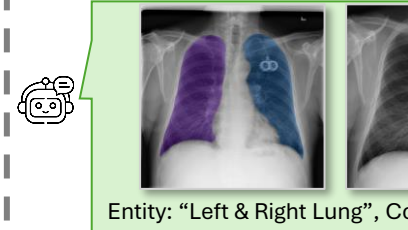

Now, I will **zoom-in** the ROI for VQA.

**Evidence-Grounded VQA**  
There is an area in the **lower left lung field** appears overly opaque or white suggesting an anomaly, suggesting **pulmonary infiltration.**

**Pulmonary infiltration at lower left lung.**

**Correct diagnosis and location.**

**(d) CARE-Coord**



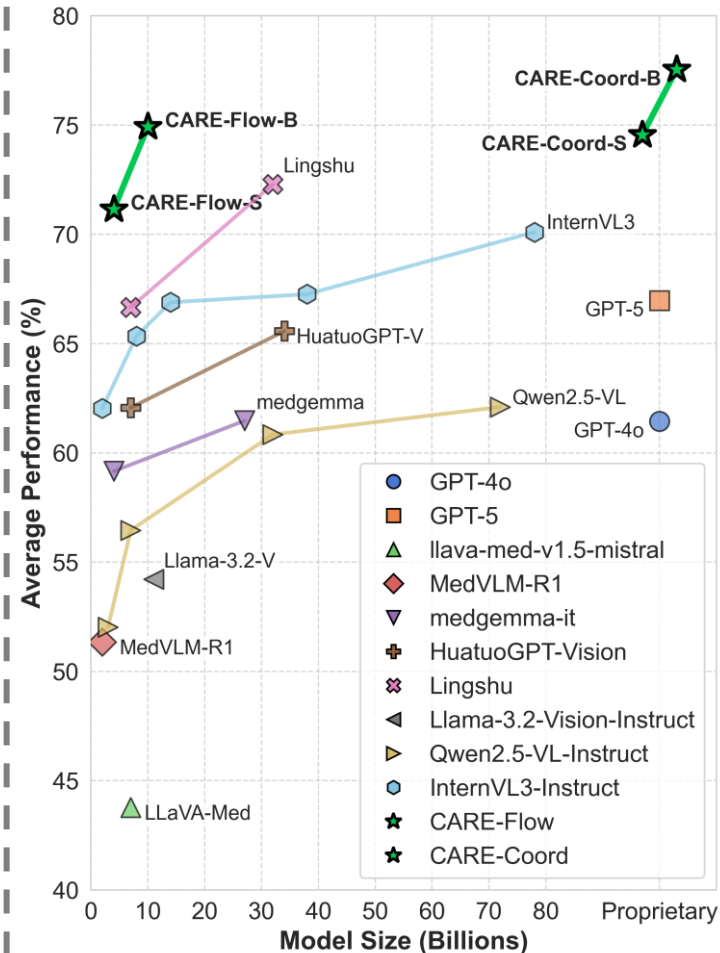

**(e) Model Size vs. Average Acc.**