

USER: What is abnormal in the CT scan?

Iteration #1 - Coordinator Planning:

Step 1: I will propose regions-of-interest relevant to the question (abdominal CT) to locate potential abnormalities such as kidneys/ureters, gallbladder, liver, spleen, bowel, and free air/fluid. Proceeding to ROI proposal.

Calling Agent - Entity Proposal:

<think> Based on the CT scan image I need to identify any abnormalities. the scan shows the abdominal region with various structures. I will look for any unusual masses fluid collections or other irregularities.</think>

<answer>[kidneys, pancreas]</answer>

✓ Initial proposal is correct



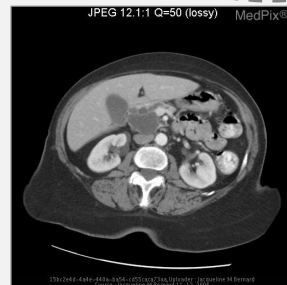

Iteration #2 - Coordinator Reviewing:

Step 2: Segment the proposed ROI (kidneys and pancreas) to focus on potential abnormalities such as renal calculi or hydronephrosis.

Calling Agent - Segmentation:

Prompt: ["kidneys", "pancreas"]

Confidence: [72.51%, 20.35%]

Iteration #3 - Coordinator Reviewing:

Step 3: Perform VQA using the kidney mask to detect specific abnormality (e.g., renal stones) with a zoom-in view for local high-contrast foci. The initial VQA result suggests a pancreatic mass, but this seems inconsistent with the axial slice that prominently shows contrast-enhanced kidneys where calcifications may be present.

I will verify using a global context view without relying on the kidney mask to reassess the abnormality.



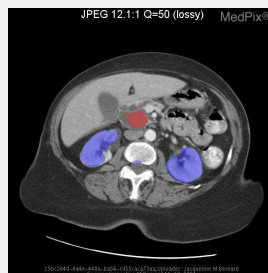

Zoom-in



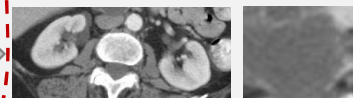

$C = 20.35\% < \tau_c$
Drop the mask

Calling Agent - Grounded VQA:

<think>The provided CT scan image is an axial view of the abdomen. upon examination the image reveals several key abnormalities. Firstly, there is a noticeable mass located in the pancreatic region which appears to be causing displacement and compression of adjacent structures. the mass has a heterogeneous density indicating varying tissue composition within it. Additionally, there is evidence of surrounding tissue infiltration and possible involvement of nearby organs. the kidneys are visible and appear to be of normal size and shape but their position is slightly altered due to the mass effect. the spinal column and other bony structures seem intact without any obvious signs of metastasis or other abnormalities. Overall, the image suggests the presence of a significant pancreatic pathology that requires further clinical correlation and possibly biopsy for definitive diagnosis.</think>

<answer>Pancreatic mass</answer>

✗ Insist to focus on Kidney

✓ Correct reasoning and answer from G-VQA

Iteration #4 - Coordinator Reviewing:

Step 3: The initial VQA result suggests a pancreatic mass, but this seems inconsistent with the axial slice that prominently shows contrast-enhanced kidneys where calcifications may be present. I will verify using a global context view without relying on the kidney mask to reassess the abnormality.

Calling Agent - Grounded VQA:

<think>The provided CT scan image is an axial view of the abdomen. upon examination the image reveals several key abnormalities. Firstly, there is a noticeable mass located in the pancreatic region which appears to be causing displacement and compression of adjacent structures. the mass has a heterogeneous density indicating varying tissue composition within it. Additionally, there is evidence of surrounding tissue infiltration and possible involvement of nearby organs. the kidneys are visible and appear to be of normal size and shape, but their position relative to the mass suggests that the mass is exerting pressure on them. the overall layout and density variations within the mass suggest that it is an abnormal growth that requires further medical evaluation to determine its property and potential impact on the patient's health.</think>

<answer>Pancreatic mass</answer>

✗ Insist on hallucinated answer

✓ Correct answer from G-VQA with different clue

Iteration #5 - Coordinator Reviewing:

Reviewing:

- I first proposed the kidneys as the most relevant ROIs for an abdominal CT when asked about an abnormality.
- I segmented the kidneys to focus evaluation on potential urinary tract pathology.
- Initial VQA outputs (both zoomed kidney ROI and global context) repeatedly suggested a "pancreatic mass," which is inconsistent with the axial slice that prominently displays contrast-enhanced kidneys and punctate hyperdense foci typical of calculi.
- Reassessing the image with attention to the kidneys shows small, discrete hyperdense spots within the collecting systems, most consistent with renal calculi rather than a pancreatic mass.

<answer>Renal Calculi</answer> ✗

✗ Insist on hallucinated answer

Ground Truth: Pancreatic adenocarcinoma.