

USER: What is the largest organ in the picture?

Iteration #1 - Coordinator Planning:

Step 1: I will propose likely regions-of-interest relevant to identifying the largest organ in an axial chest CT, such as the lungs and heart.

Proceeding to ROI proposal.

Calling Tool – Medical Entity Proposal:

*<think>*Based on the image I need to identify the largest organ. the image shows a cross-sectional view of the human body and **the largest organ in the human body is the liver**. I will look for the largest organ in the image.*</think>*

<answer> Liver*</answer>*

✗ Incorrect organ proposal

✓ Coordinator Fix
Proposal Error



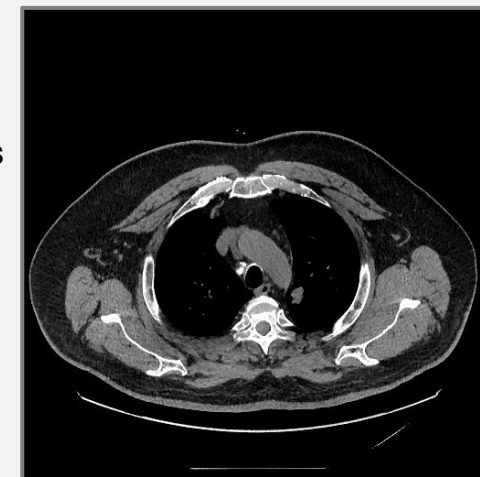

Iteration #2 - Coordinator Reviewing:

Step 2: The initial ROI proposal suggested “liver”, but this is a thoracic CT slice where the key organs are the lungs and heart. I will segment both lungs, and heart to determine which occupies the largest area in this slice. Proceeding to segment these regions.

Calling Tool – Referring Segmentation:

Prompt: [“Lungs”, “Heart”]

Confidence: [92.17%, 70.64%]

✓ “mask” for size comparison

Iteration #3 - Coordinator Reviewing:

Step 3: I will perform VQA using the segmented masks to evaluate which organ is largest in this CT slice. I'll include **masks** for the lungs, and heart, and use the mask clue type to leverage positional and size information.

Calling Tool – Evidence-Grounded VQA:

*<think>*The provided image is a transverse (axial) slice from a CT scan of the thoracic region. It displays the anatomical structures within the chest cavity including **the lungs heart and surrounding tissues**. The lungs appear as large **dark areas on either side of the image** indicating they are filled with air and hence appear less dense on the scan. **The heart is centrally located** and appears as a lighter area compared to the lungs surrounded by the darker regions of the lung fields. **The bones such as the vertebrae and ribs are also visible** and appear white due to their higher density. The image provides a clear view of the internal structures allowing for the assessment of their size and relative positions.*</think>*

<answer> Lung*</answer>*



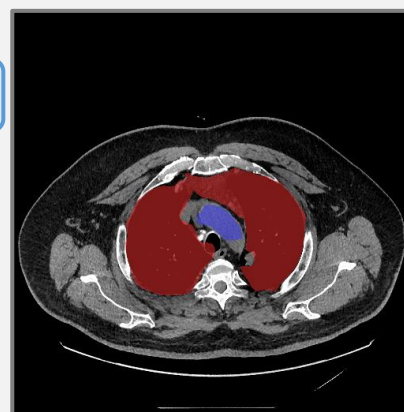

Mask



✓ Reasoning each organ
found in the image...

Iteration #4 - Coordinator Reviewing:

Reviewing :

- This is an axial chest CT slice. The principal organs visible are the right and left lungs and the heart.
- I first proposed ROIs; **the initial automatic proposal incorrectly suggested “liver”, which is not present in this thoracic level. I corrected to lungs and heart.**
- I segmented the right lung, left lung, and heart to compare their extents within the slice.\n- Using the masks as positional/size clues, the lungs occupy the largest area bilaterally compared with the heart.

<answer> Lung*</answer>*

Ground Truth: Lung