

USER: Is there airspace consolidation on the left side?

Iteration #1 - Coordinator Planning:

Step 1: I will propose relevant regions of interest (ROIs) based on the question to focus on the left lung fields where airspace consolidation would appear.

Proceeding to ROI proposal.

Calling Tool - Entity Proposal:

<think> Based on the x-ray image I will analyze the left side for any signs of airspace consolidation. I will look for areas of increased opacity that may indicate consolidation. I will also consider the position and size of these areas.*</think>*

<answer>[Airspace Consolidation]*</answer>*



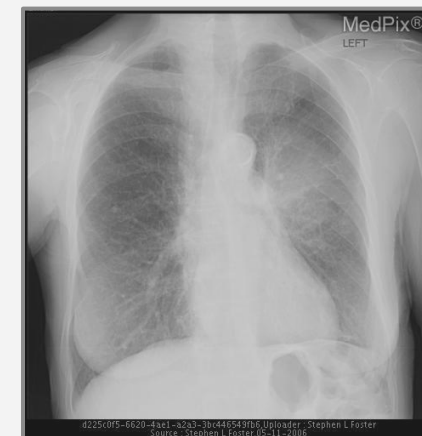

Iteration #2 - Coordinator Reviewing:

Step 2: The initial ROI term was too generic. To accurately assess airspace consolidation on the left side, I will segment the anatomical left lung to focus analysis on the relevant parenchyma. Proceeding to segment the left lung.

Calling Tool - Segmentation:

Prompt: ["left side lung"]

Confidence: [94.73%]

Iteration #3 - Coordinator Reviewing:

Step 3: I will perform VQA focused on the segmented left lung using a zoom-in view to best evaluate parenchymal details for airspace consolidation.

Calling Tool - Grounded VQA:

*<think>*The provided chest X-ray image displays an anteroposterior view of the thoracic cavity highlighting the lungs heart and surrounding structures. Upon examination the left lung field appears to have an area of increased opacity compared to the right lung suggesting the presence of airspace consolidation. This is indicated by the denser whiter region within the left lung which contrasts with the typically darker air-filled lung fields. The heart and mediastinal structures are centrally located and the diaphragm appears intact. The increased opacity on the left side is consistent with fluid cells or other material filling the alveolar spaces a characteristic feature of airspace consolidation.*</think>*

*<answer>*Yes*</answer>*



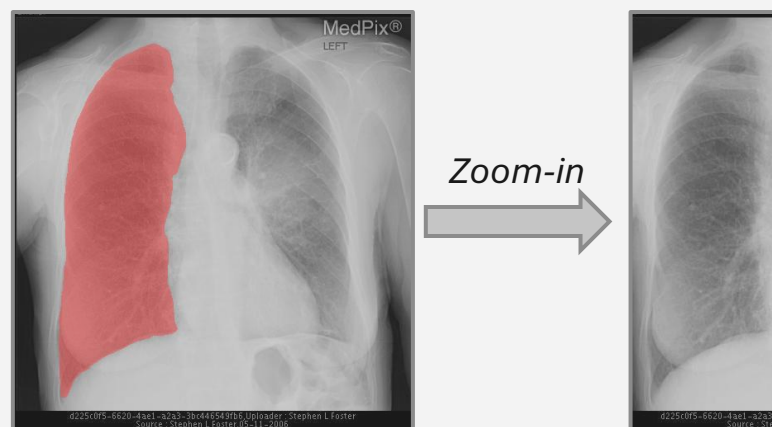

Iteration #4 - Coordinator Reviewing:

Reviewing :

- ROI proposal: Targeted the region relevant to the question parenchyma where airspace consolidation would manifest.
- Segmentation: Isolated the left lung to restrict analysis to the correct side (mask confidence ~95%).
- VQA with zoom-in: Focused on parenchymal details within the left lung; the zoomed assessment showed a region of increased opacity consistent with alveolar filling, supporting airspace consolidation.

*<answer>*Yes*</answer>*

Ground Truth: Yes