

USER: What lobe is the lesion located in?

Iteration #1 - Coordinator Planning:

Step 1: I will propose relevant regions of interest (ROIs) related to the question to localize the lesion and identify the specific brain lobe.

Invoking roi_proposal to detect key anatomical regions (e.g., cerebral lobes) and the lesion.

Calling Tool - Entity Proposal:

<think> Based on the MRI image the lesion appears to be located in the right hemisphere of the brain. it is a relatively large well-defined area with a distinct boundary. the position is in the upper right quadrant of the brain. *</think>*

<answer>[Enhancing tumor, non enhancing tumor]*</answer>*



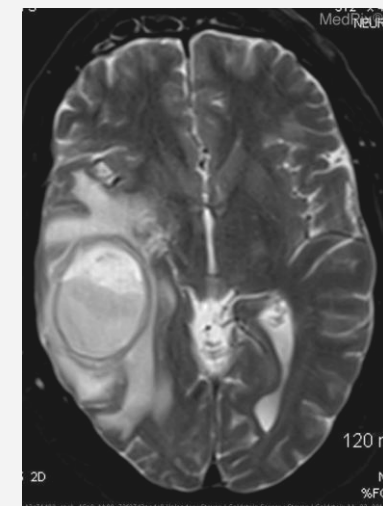

Iteration #2 - Coordinator Reviewing:

Step 2: I will segment the proposed lesion region to obtain a precise mask, which will help determine its anatomical location relative to the brain lobes. Invoking segment_region for the “enhancing tumor” and “non enhancing tumor”.

Calling Tool - Segmentation:

Prompt: [“enhancing tumor“, “non enhancing tumor”]

Confidence: [21.03%, 92.28%]

Iteration #3 - Coordinator Reviewing:

Step 3: With the lesion mask ready, I will perform VQA using the mask to analyze which cerebral lobe the lesion occupies. Using vqa_from_region with clue_type “mask” to leverage positional information relative to lobar anatomy.



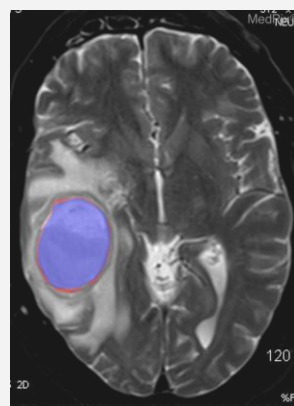

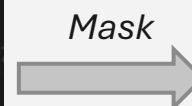

$$C = 21.03\% < \tau_c$$

Drop the mask

Calling Tool - Grounded VQA:

*<think>*The provided image is an axial view of a brain MRI scan. Upon examining the image, it is evident that there is a prominent circular lesion situated in the right hemisphere of the brain when viewed from this perspective. the lesion appears hyperintense compared to the surrounding brain tissue indicating a difference in signal intensity. the location of the lesion in relation to the standard anatomical landmarks of the brain suggests that it is positioned in the right temporal lobe. the temporal lobe is responsible for processing auditory information and is also involved in the comprehension of meaning memory formation and the processing of semantic memory. *</think>*

*<answer>*Right temporal lobe*</answer>*

Iteration #4 - Coordinator Reviewing:

Reviewing:

- Step 1 (ROI proposal): Identified the key structure as “enhancing tumor” and “non enhancing tumor” to localize it for lobar determination.
- Step 2 (Segmentation): Segmented the lesion to obtain precise masks for positional assessment relative to cerebral lobes.
- Step 3 (VQA with mask): Used the lesion mask (clue_type: mask) to analyze its location on the axial MRI. The lesion lies on the left side of the image, which corresponds to the patient’s right hemisphere on axial MRI. Its position is anterolateral and inferior, consistent with the temporal lobe.

*<answer>*Right temporal lobe*</answer>*

Ground Truth: Right temporal lobe.